Visceras Metaperitoneales I

Dr. Ignacio de la Cruz Muros
Facultad de Medicina

VÍSCERAS ABDOMINALES- Localización



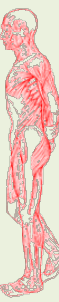

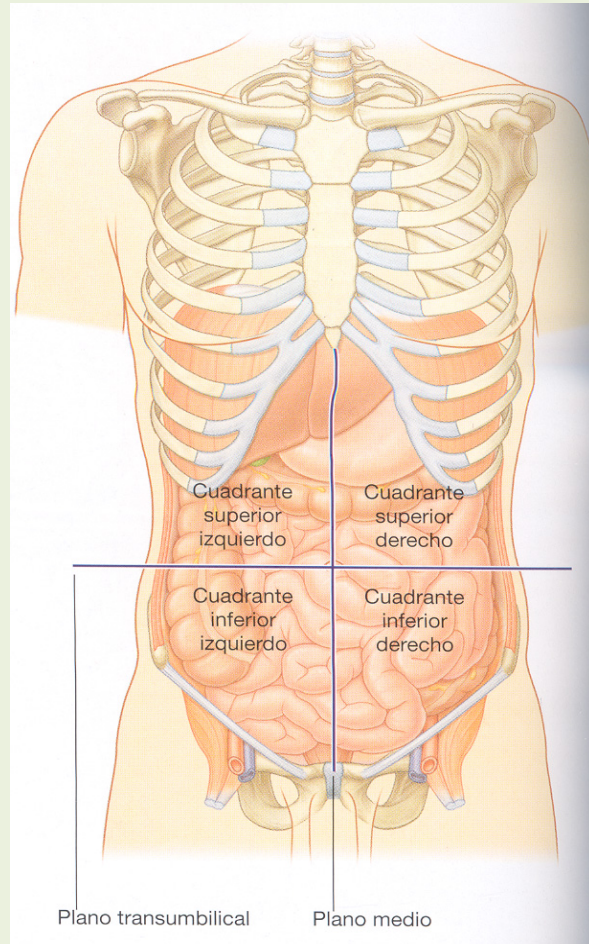

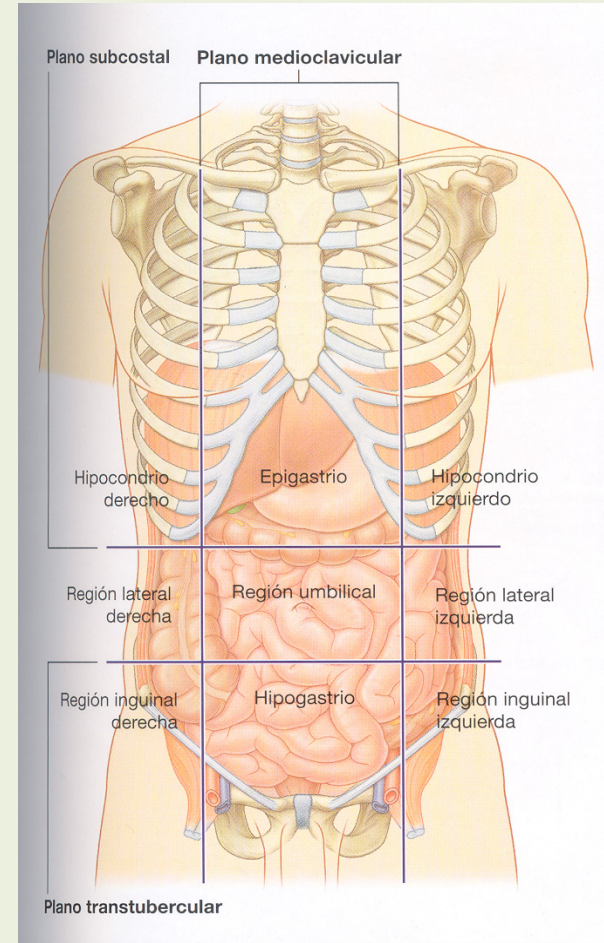

VÍSCERAS ABDOMINALES- Clasificación



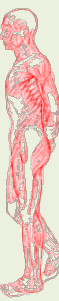

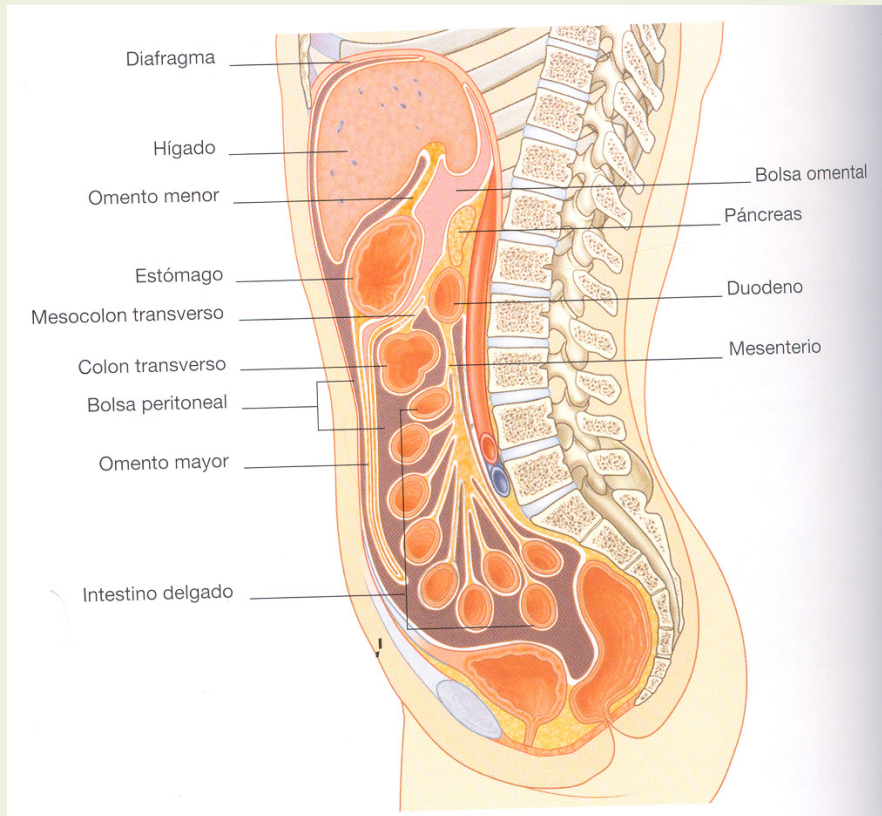

Vísceras Retroperitoneales

Vísceras Metaperitoneales

Vísceras Intraperitoneales

VÍSCERAS METAPERITONEALES



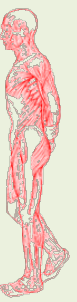

1.- Duodeno

2.- Páncreas

3.- Bazo

4.- Hígado

VÍSCERAS METAPERITONEALES

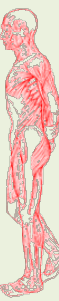

1.- Duodeno

2.- Páncreas

3.- Bazo

4.- Hígado



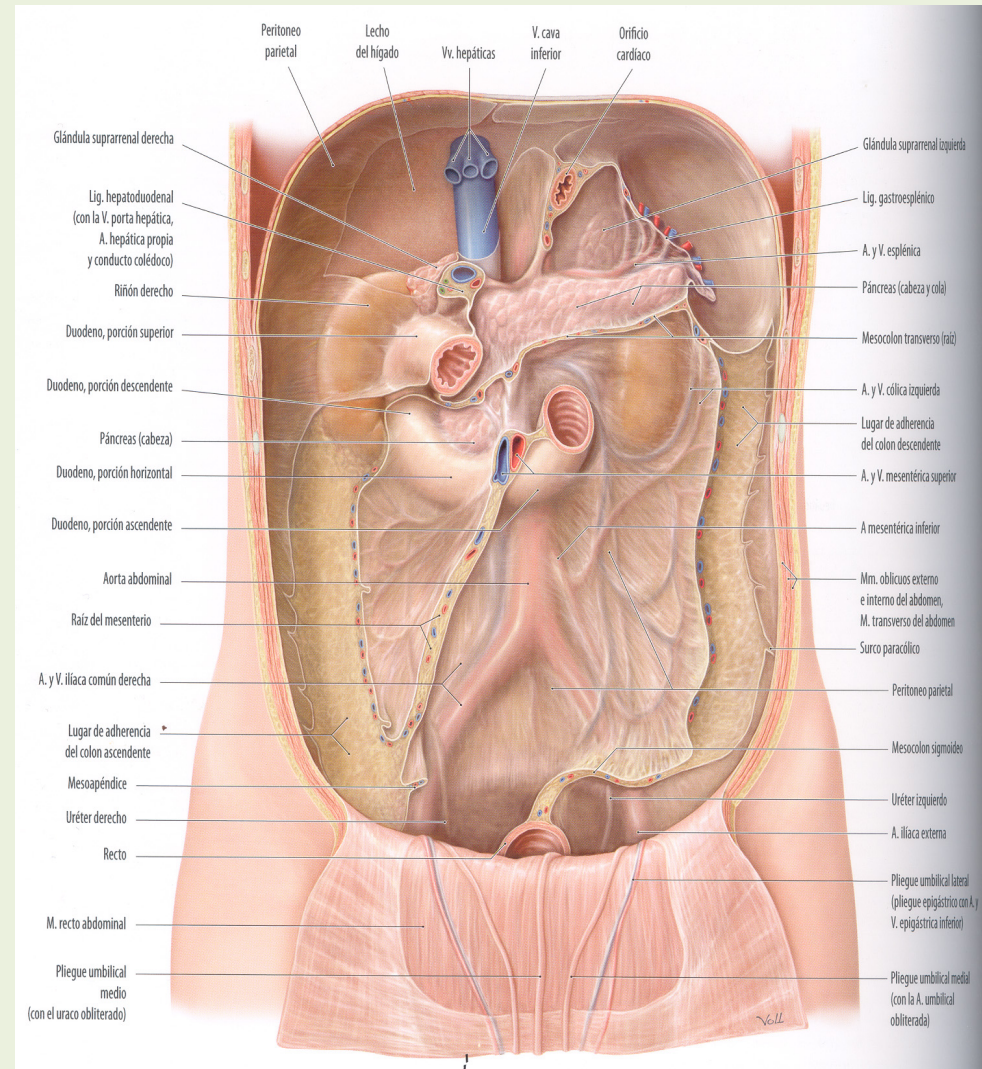

VÍSCERAS METAPERITONEALES

Duodeno



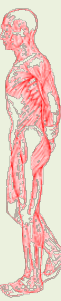

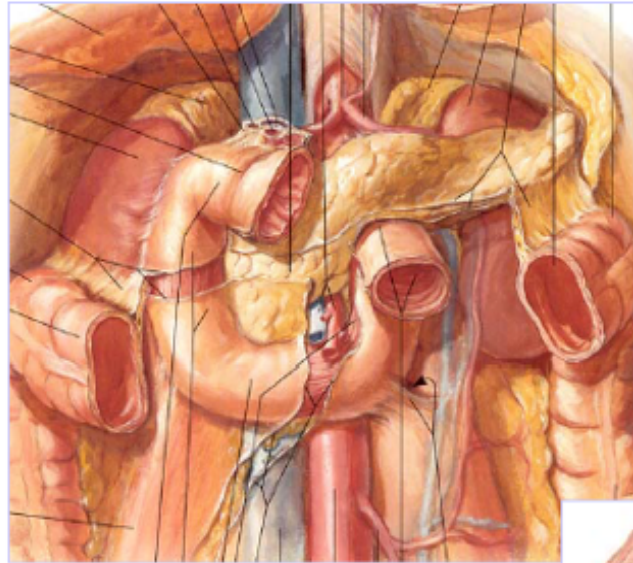

Papila de Vater

Pliegues circulares
de Kerckring

1º Porción (bulbo)
D12-L1



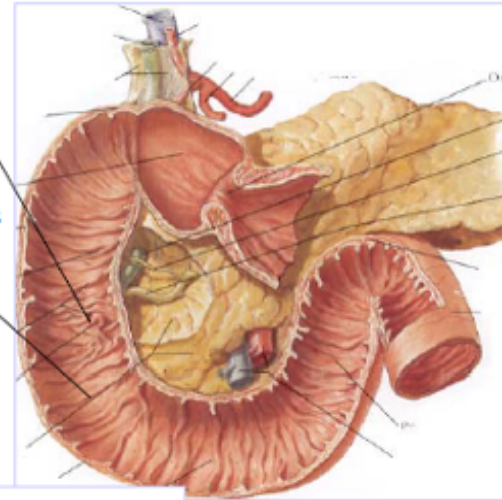

2º Porción (descendente)
L1-L3-4

Submucosa
Muscular interna
Muscular externa



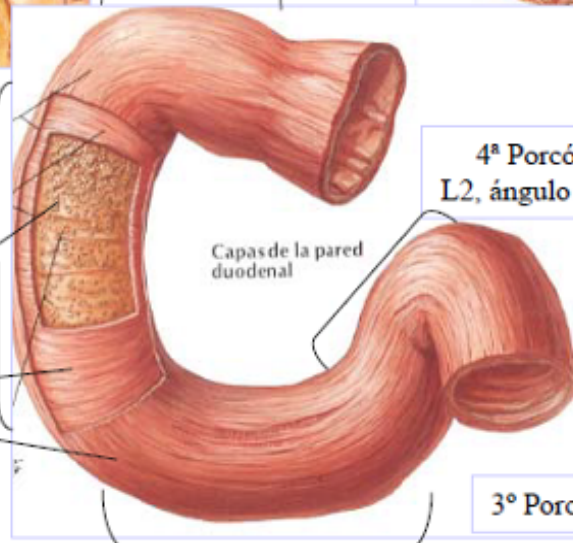

4º Porción (ascendente)
L2, ángulo duodeno-yeyunal

3º Porción (horizontal)

Capas de la pared
duodenal

VÍSCERAS METAPERITONEALES

Páncreas



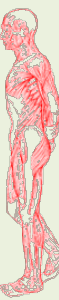

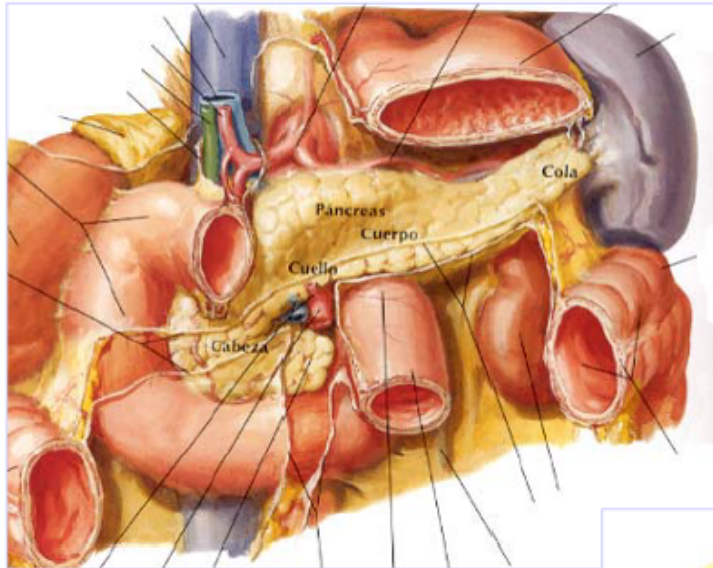

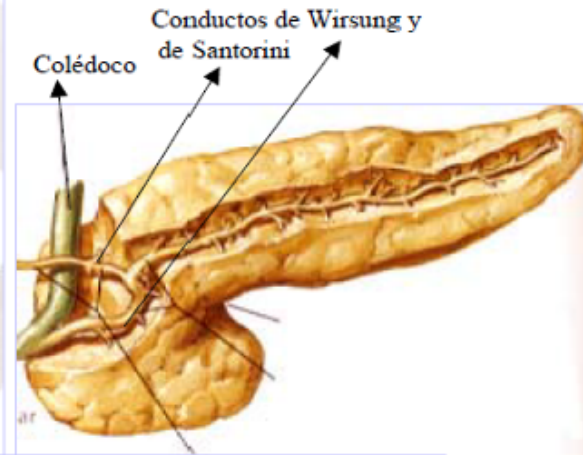

Endocrina y exocrina
Multilobulado
70-90 g
L2 (de duodeno a bazo)



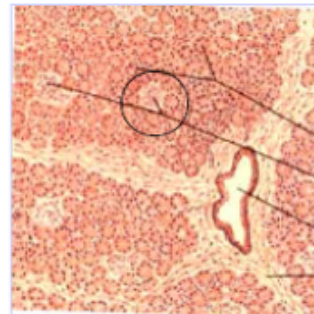

Acino



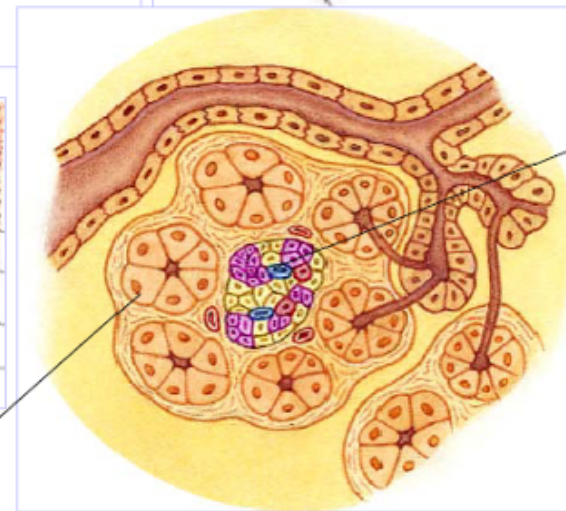

Islote de Langerhans
(células α , β y δ)

VÍSCERAS METAPERITONEALES

Bazo

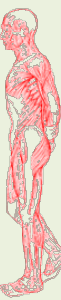

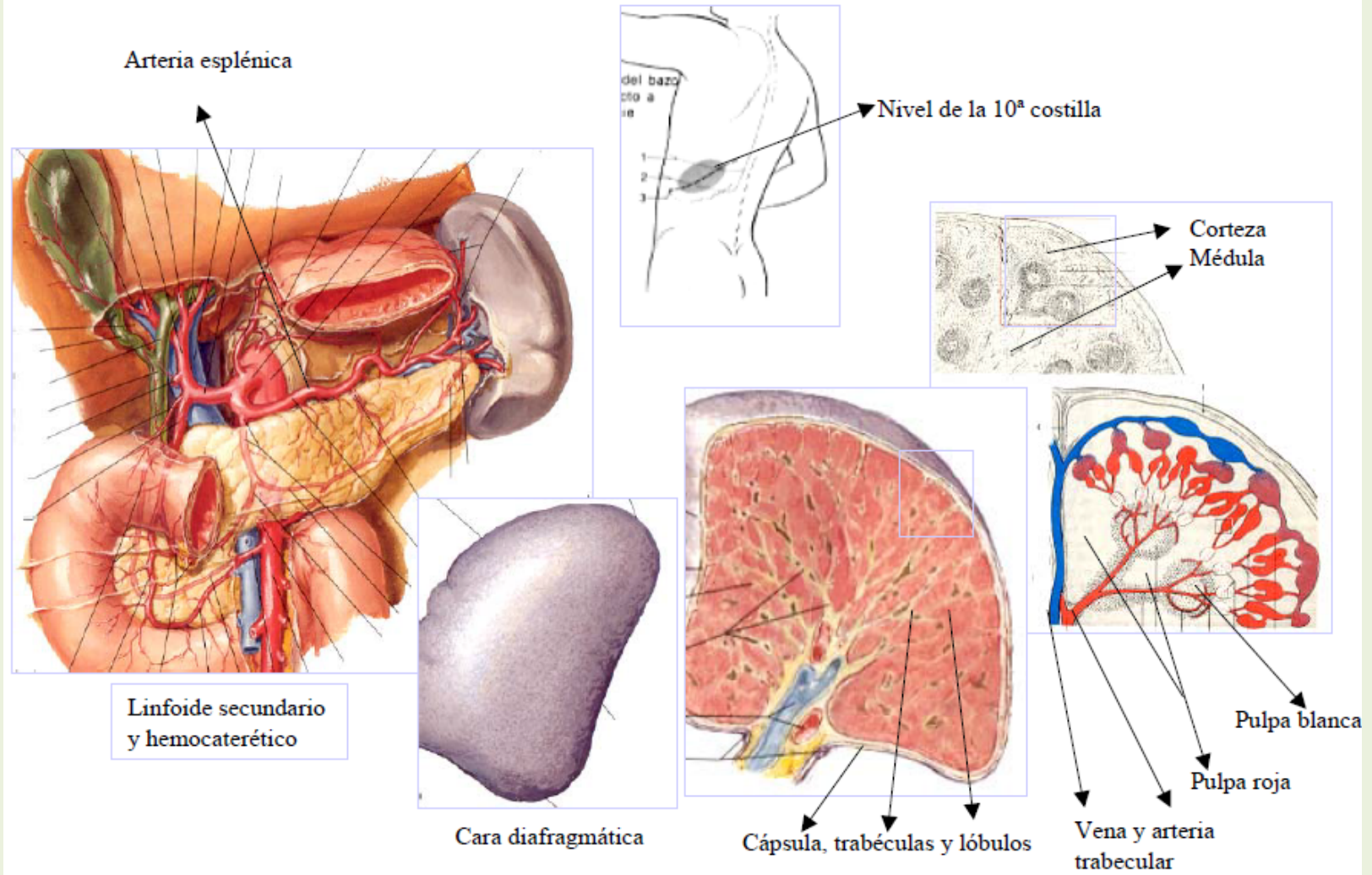

VÍSCERAS METAPERITONEALES

Hígado



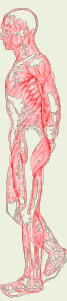

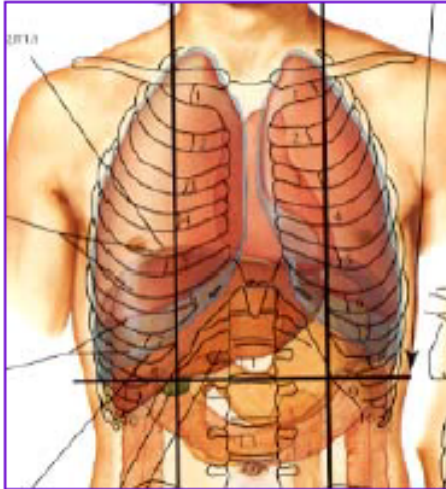

Función: exocrina (bilis) y metabólica



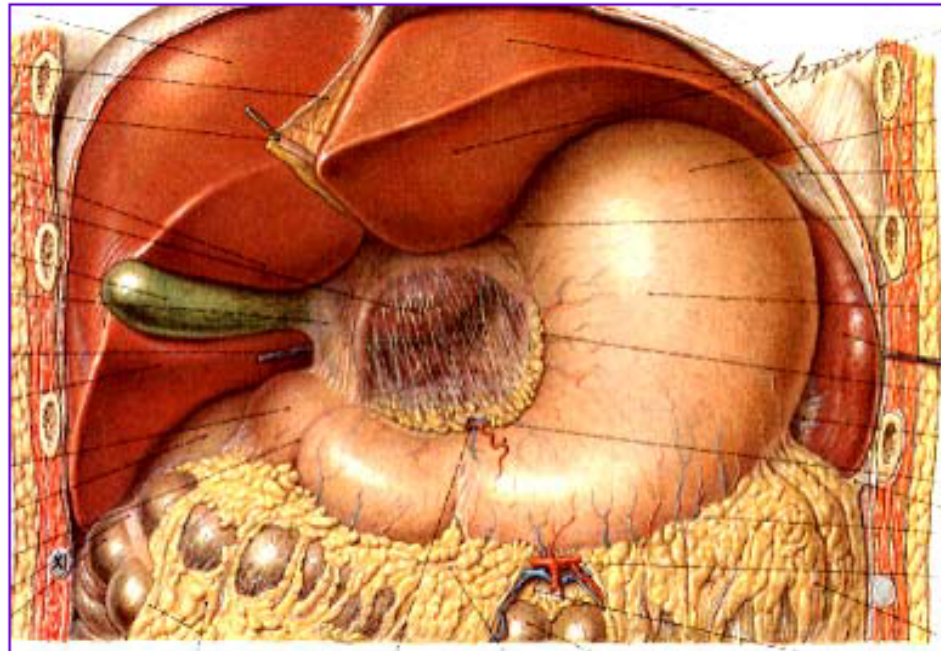

6ª costilla

Hipoc. derecho-epigástrico- hipoc izquierdo

VÍSCERAS METAPERITONEALES

Hígado

CARA SUPERIOR/DIAFRAGMÁTICA



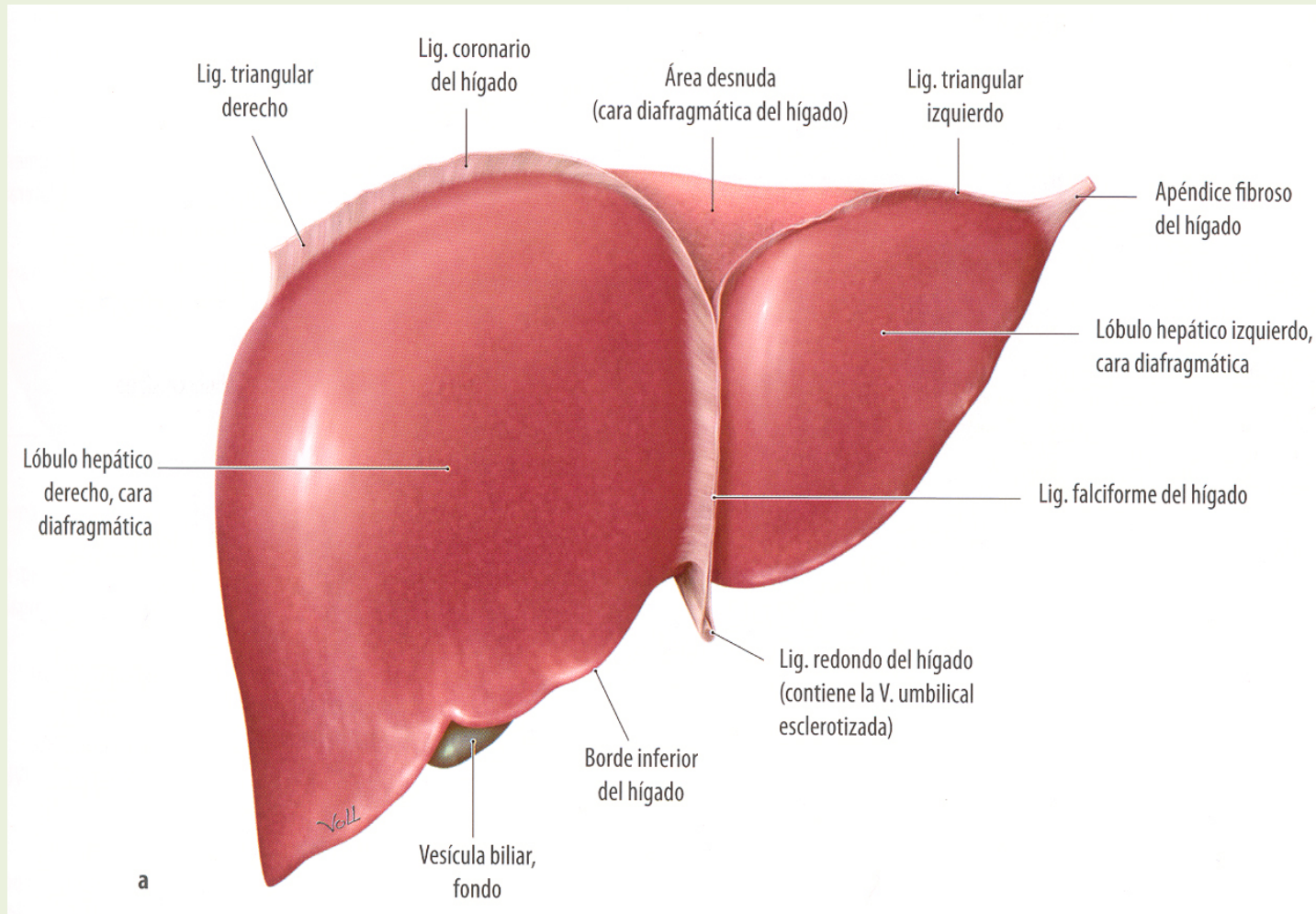

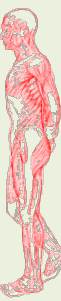

VÍSCERAS METAPERITONEALES

Hígado

CARA INFERIOR/VISCERAL



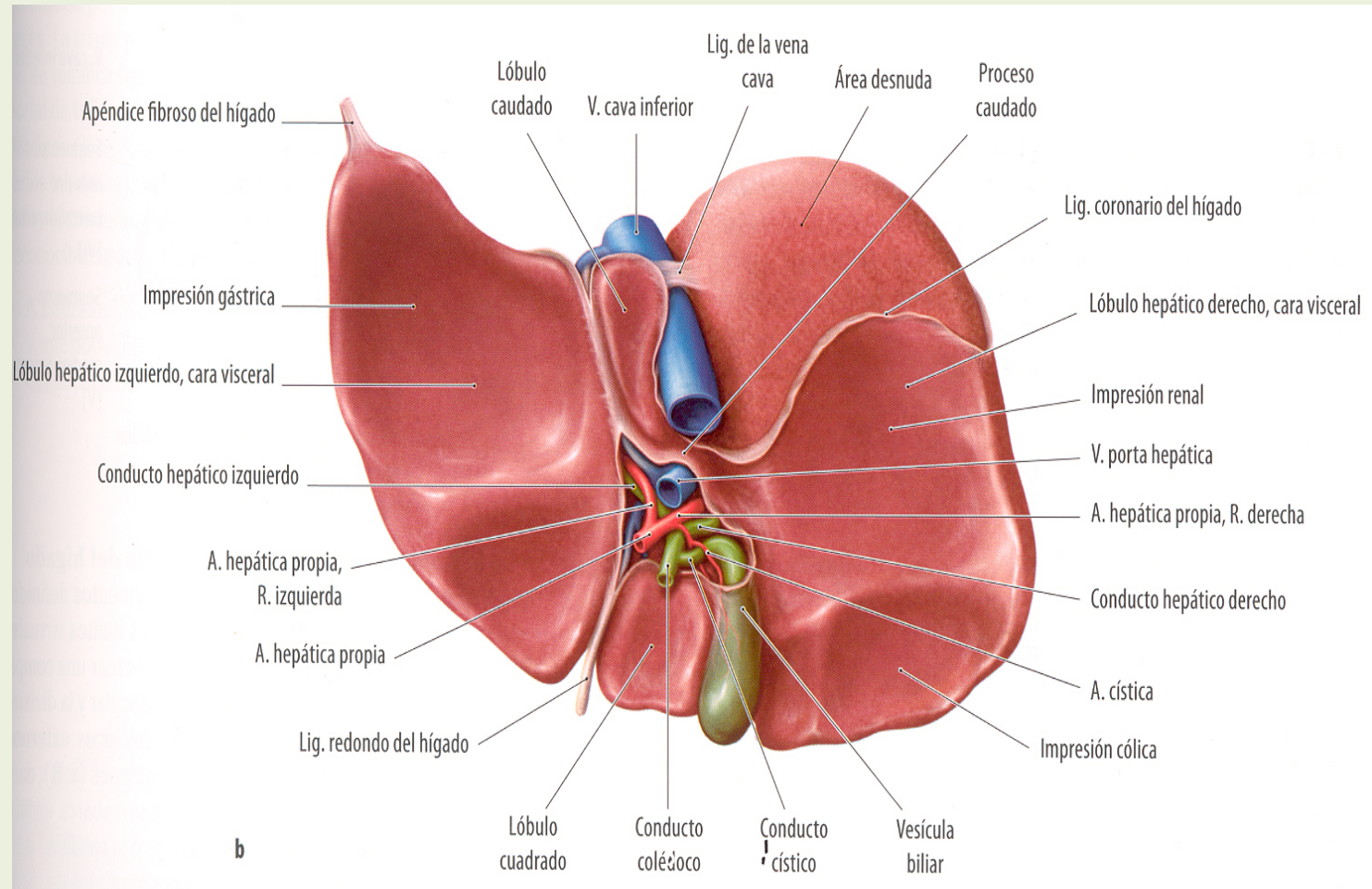

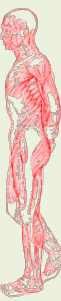

VÍSCERAS METAPERITONEALES

Hígado

CARA POSTERIOR

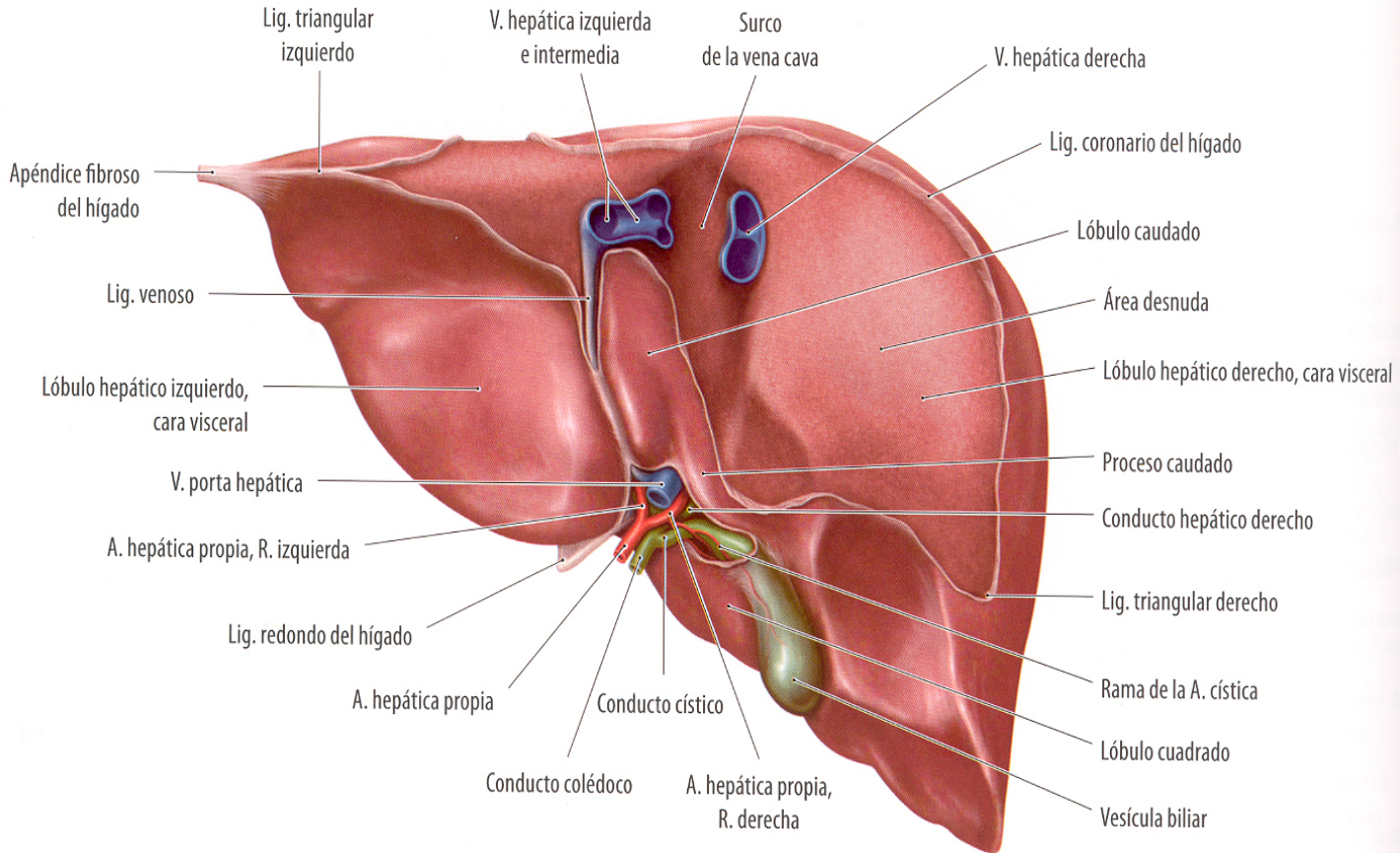

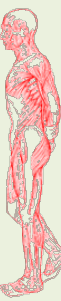

Irrigación Abdominal

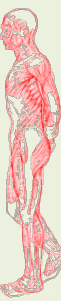

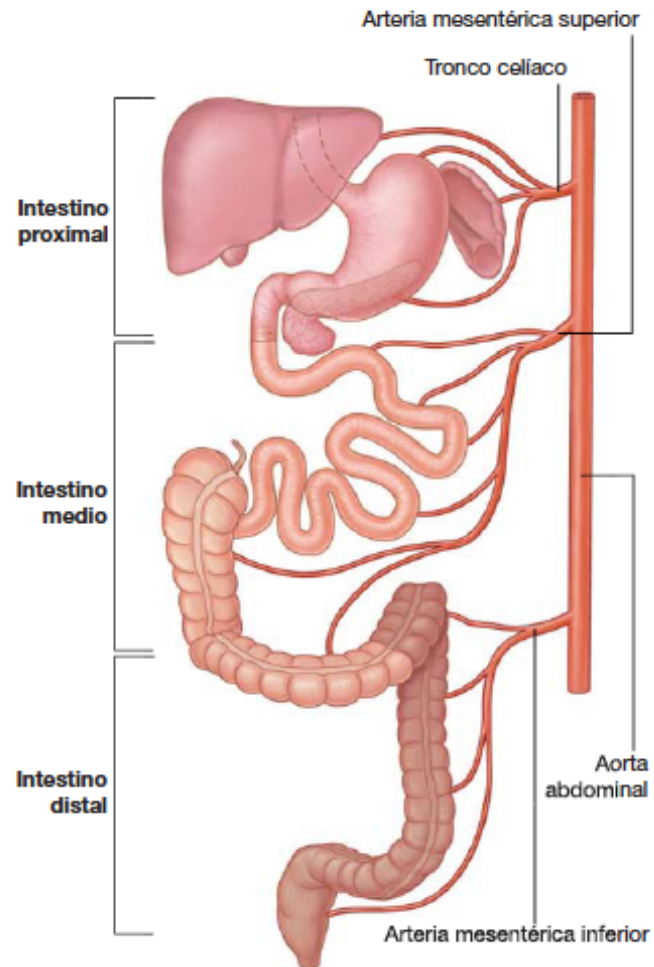

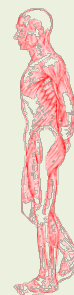

A

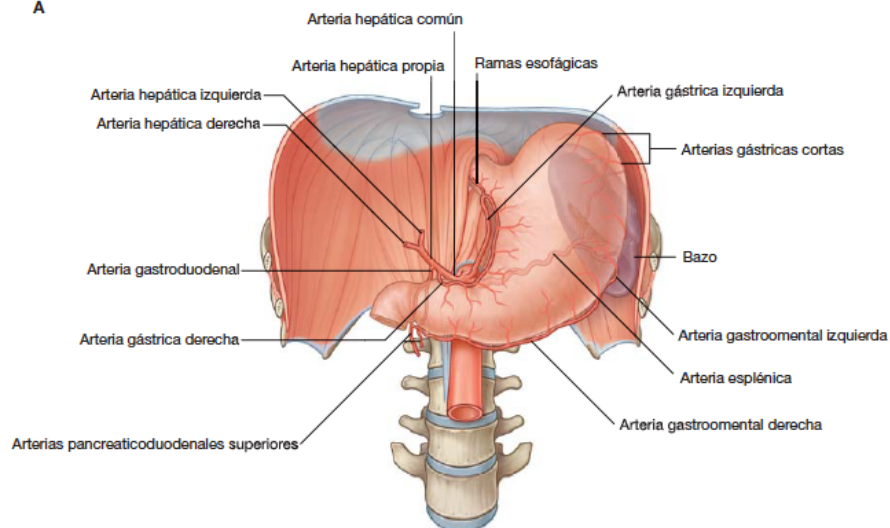

Irrigación Abdominal

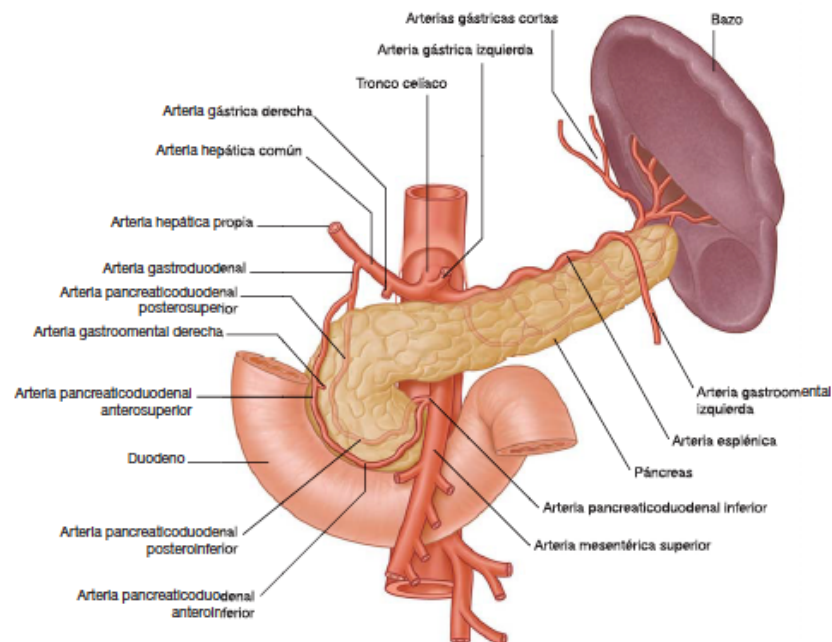

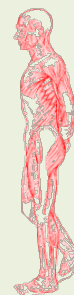

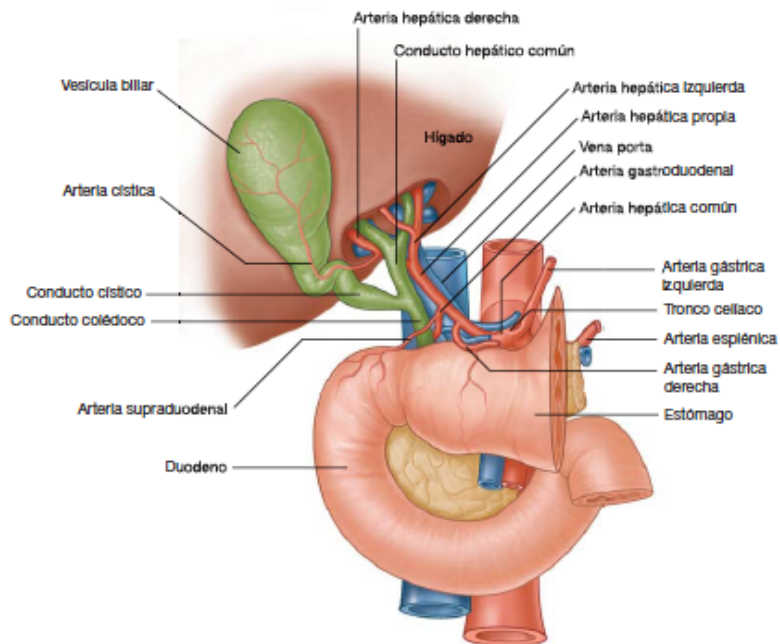

Irrigación Abdominal





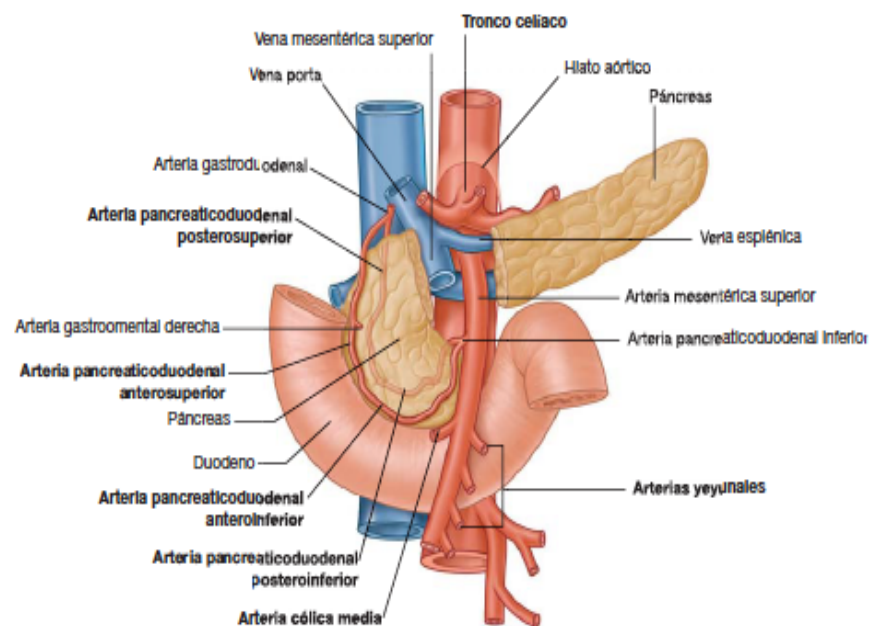

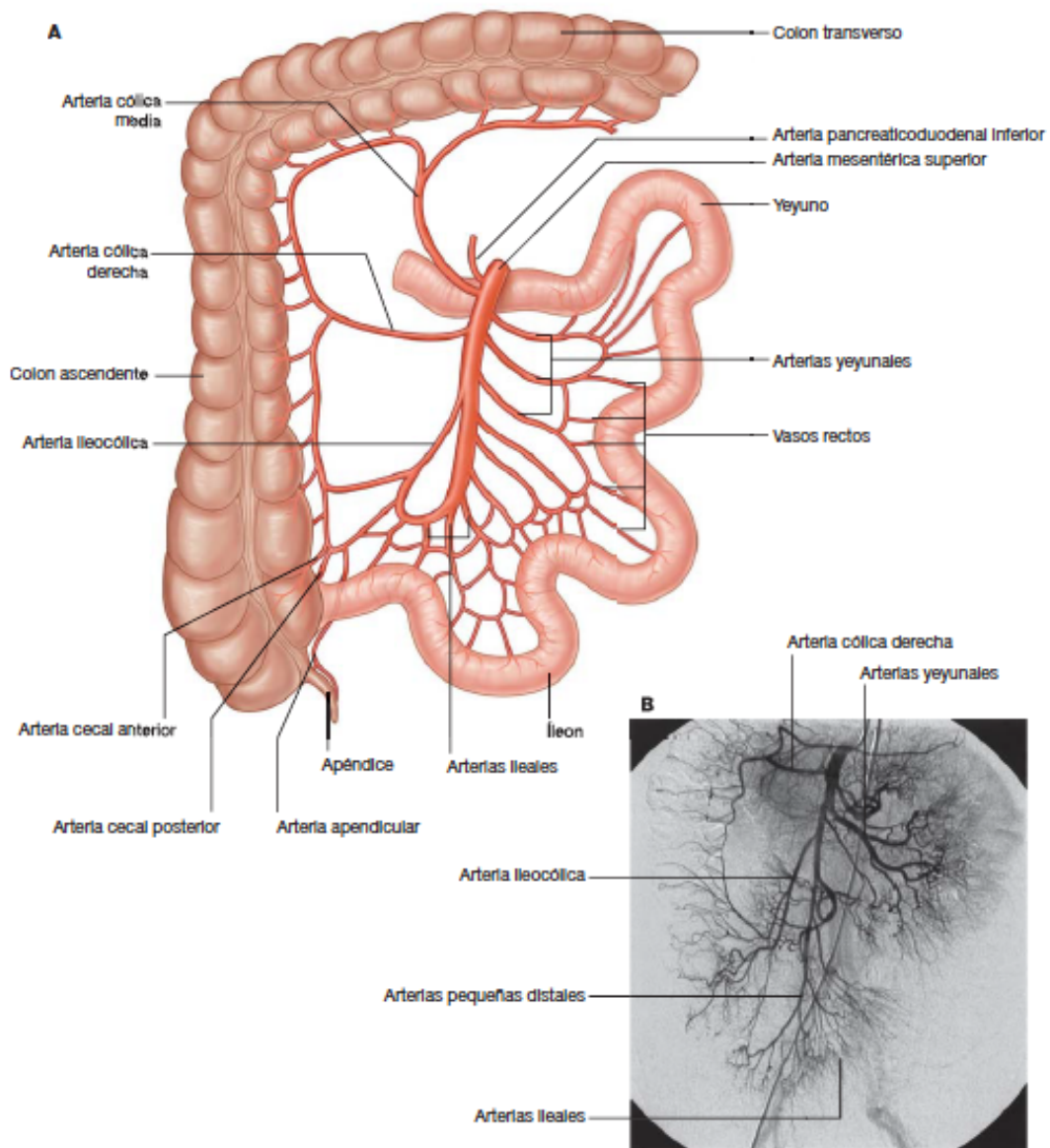

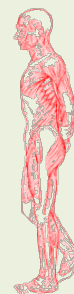

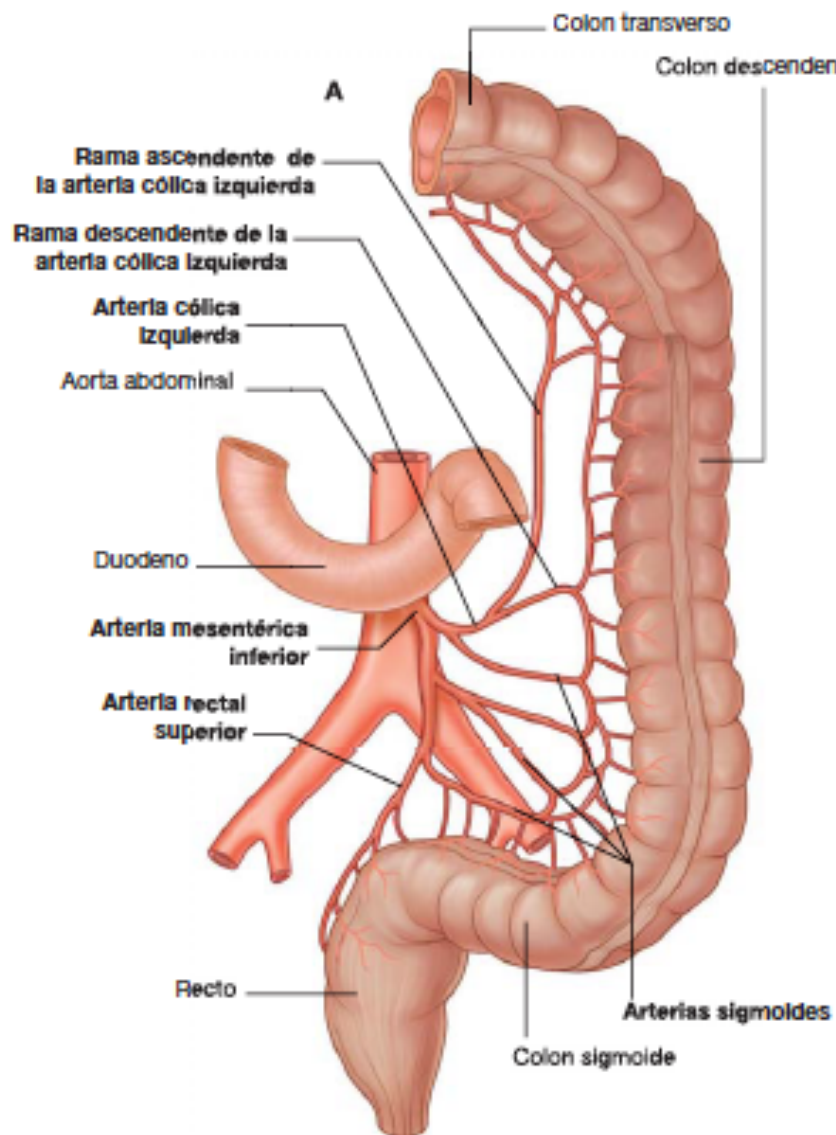

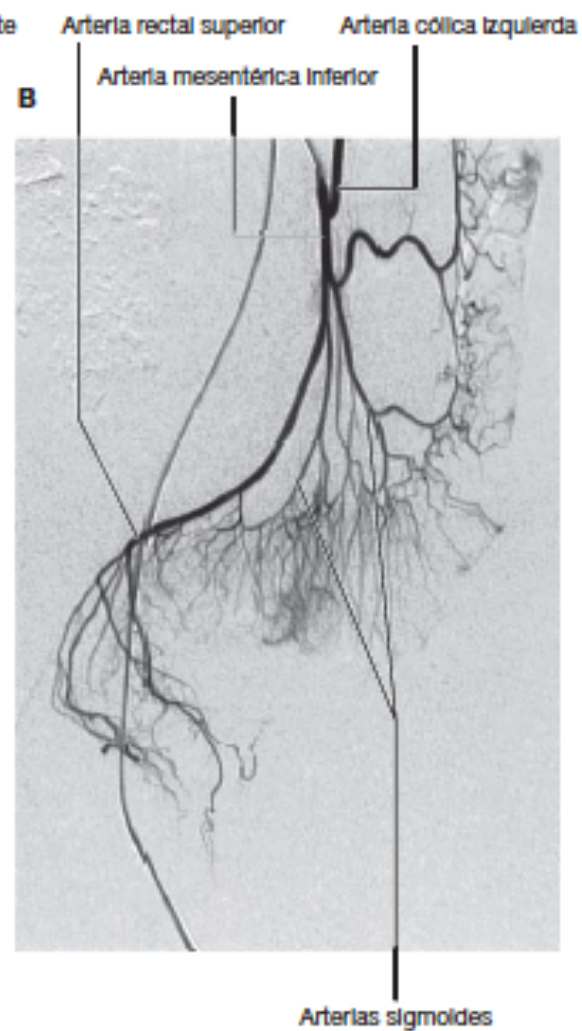

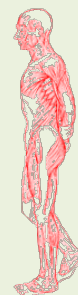

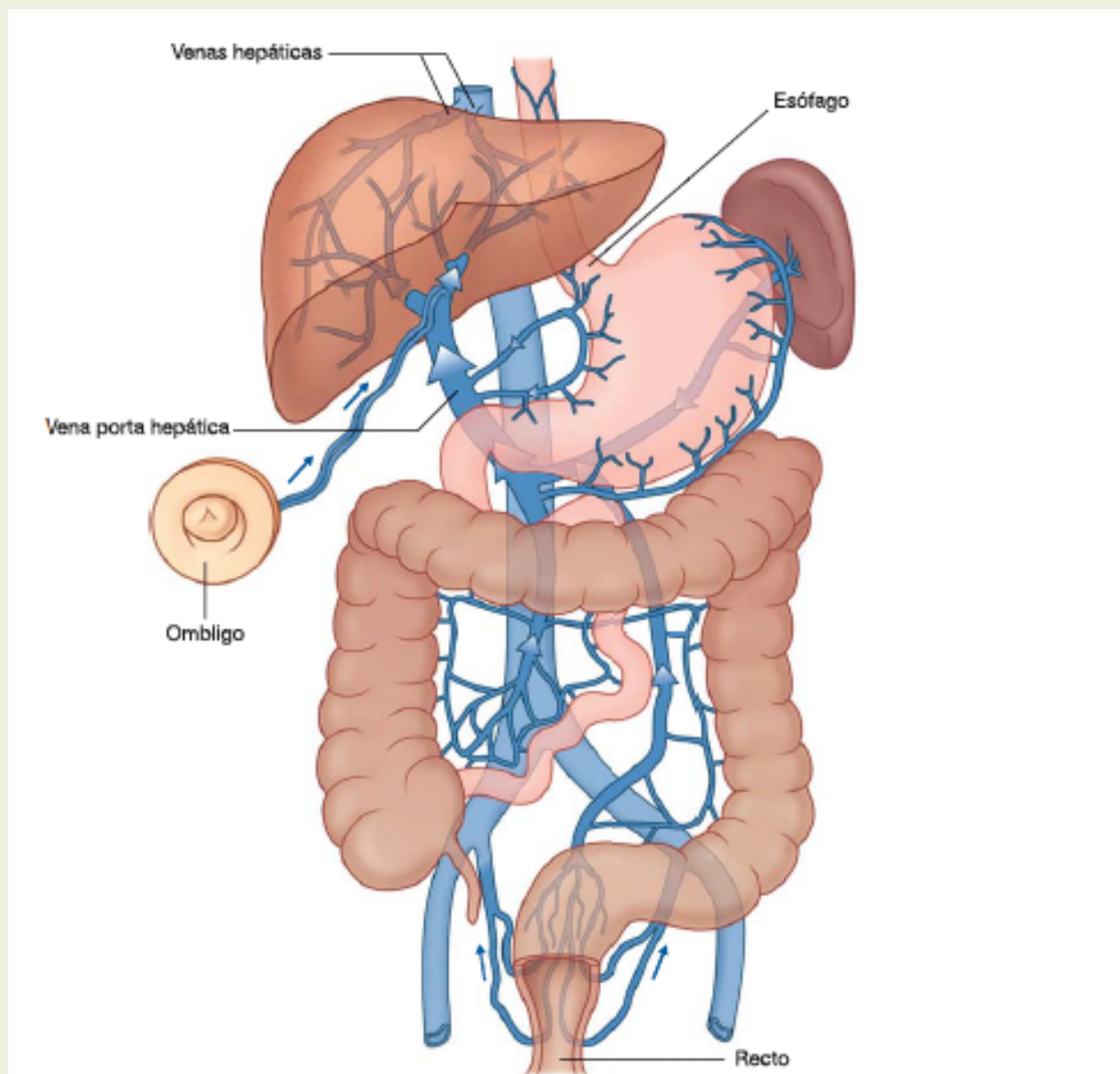

Vena Porta

VÍSCERAS METAPERITONEALES

Hígado



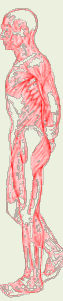

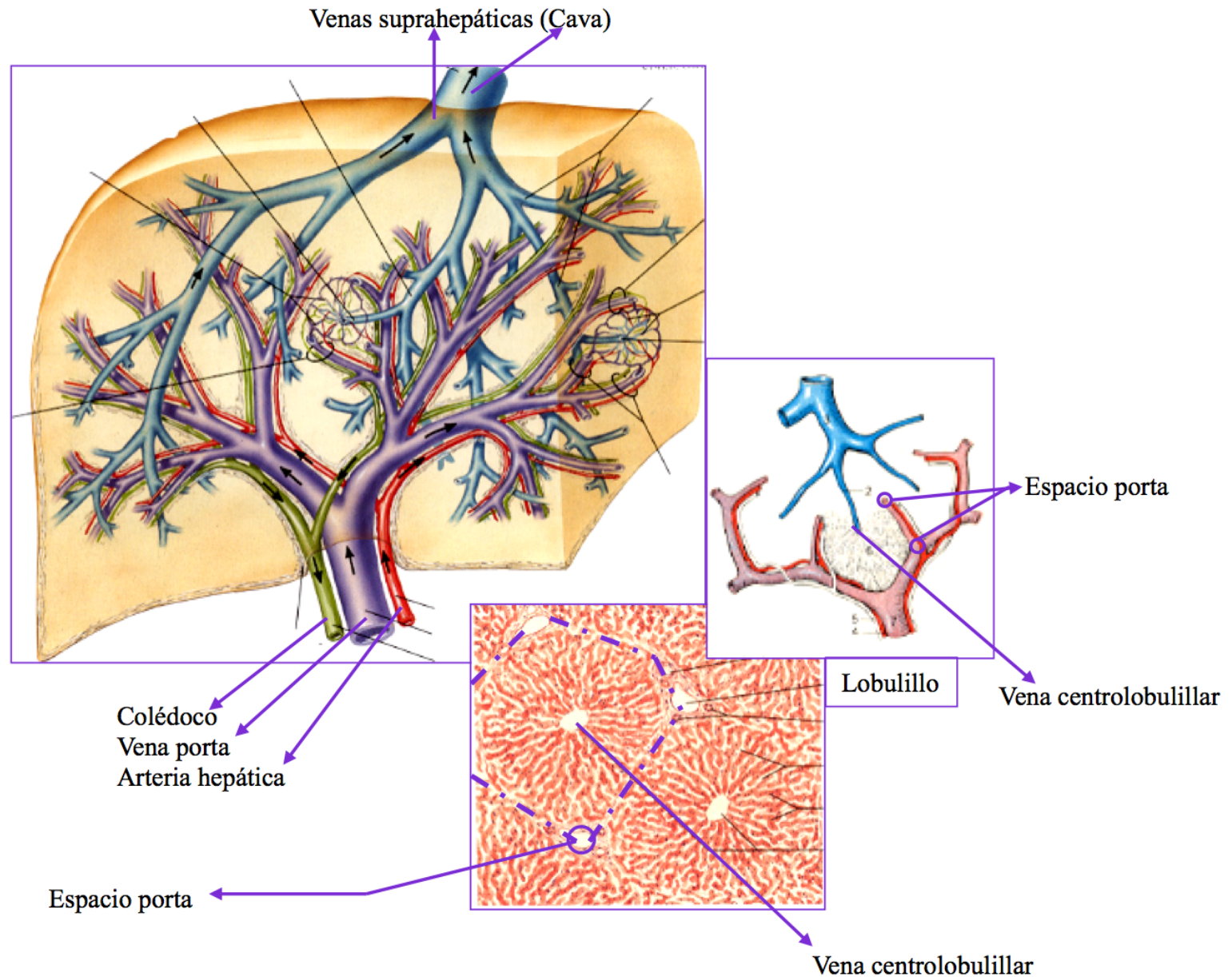

VÍSCERAS METAPERITONEALES

Hígado

IRRIGACIÓN



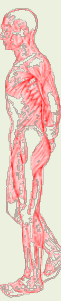

Hígado



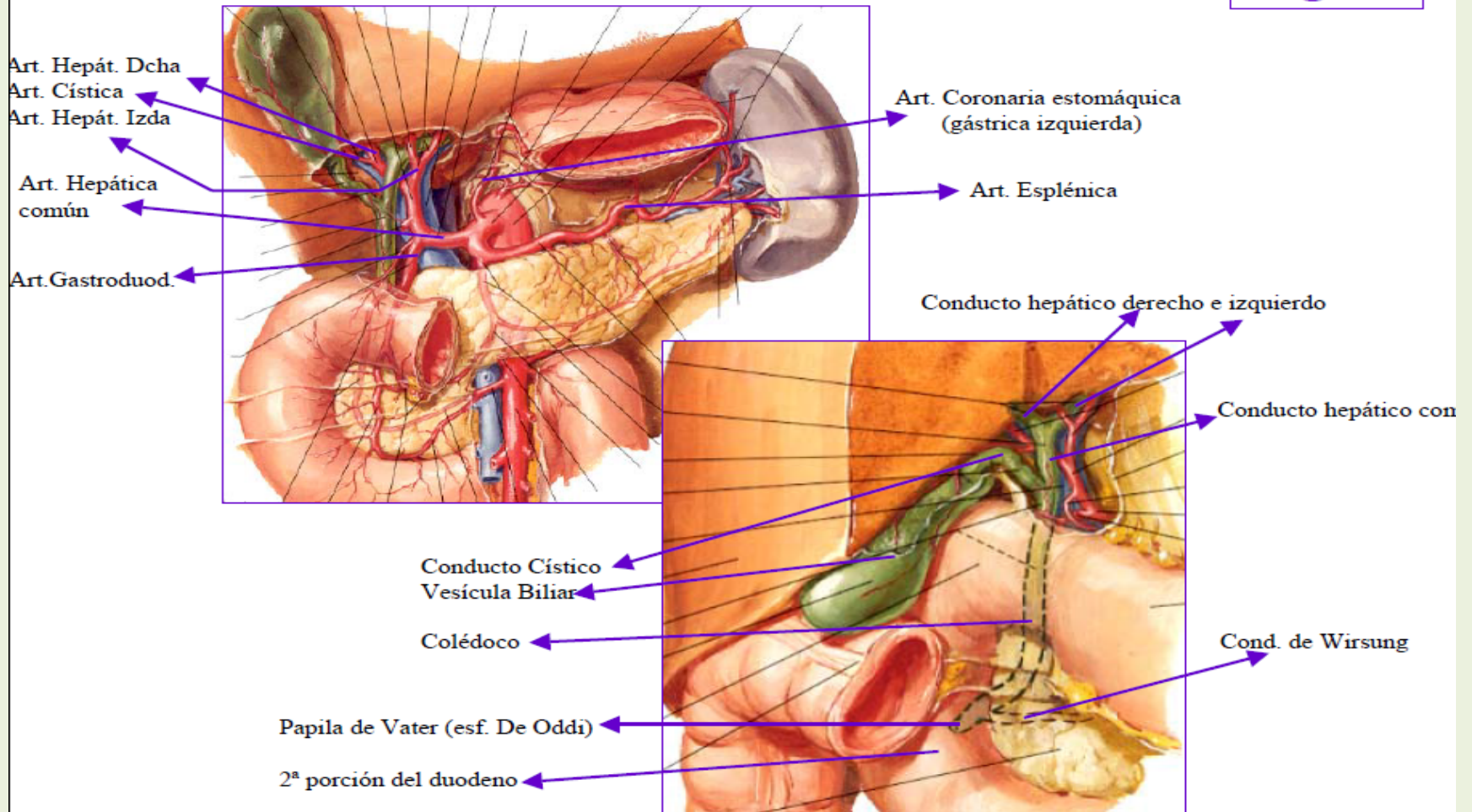

VÍSCERAS METAPERITONEALES

Hígado

IRRIGACIÓN

