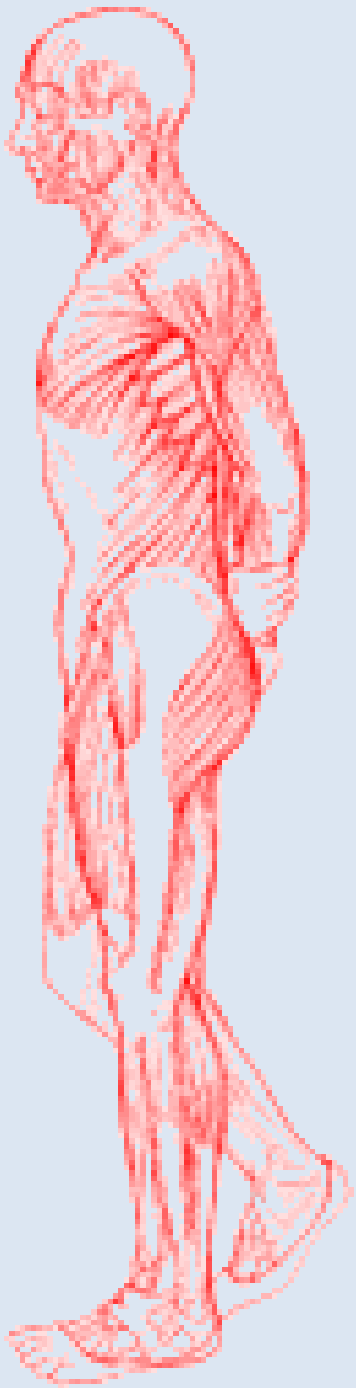
Práctica 3a

Cabeza II

SNM MASTICADOR



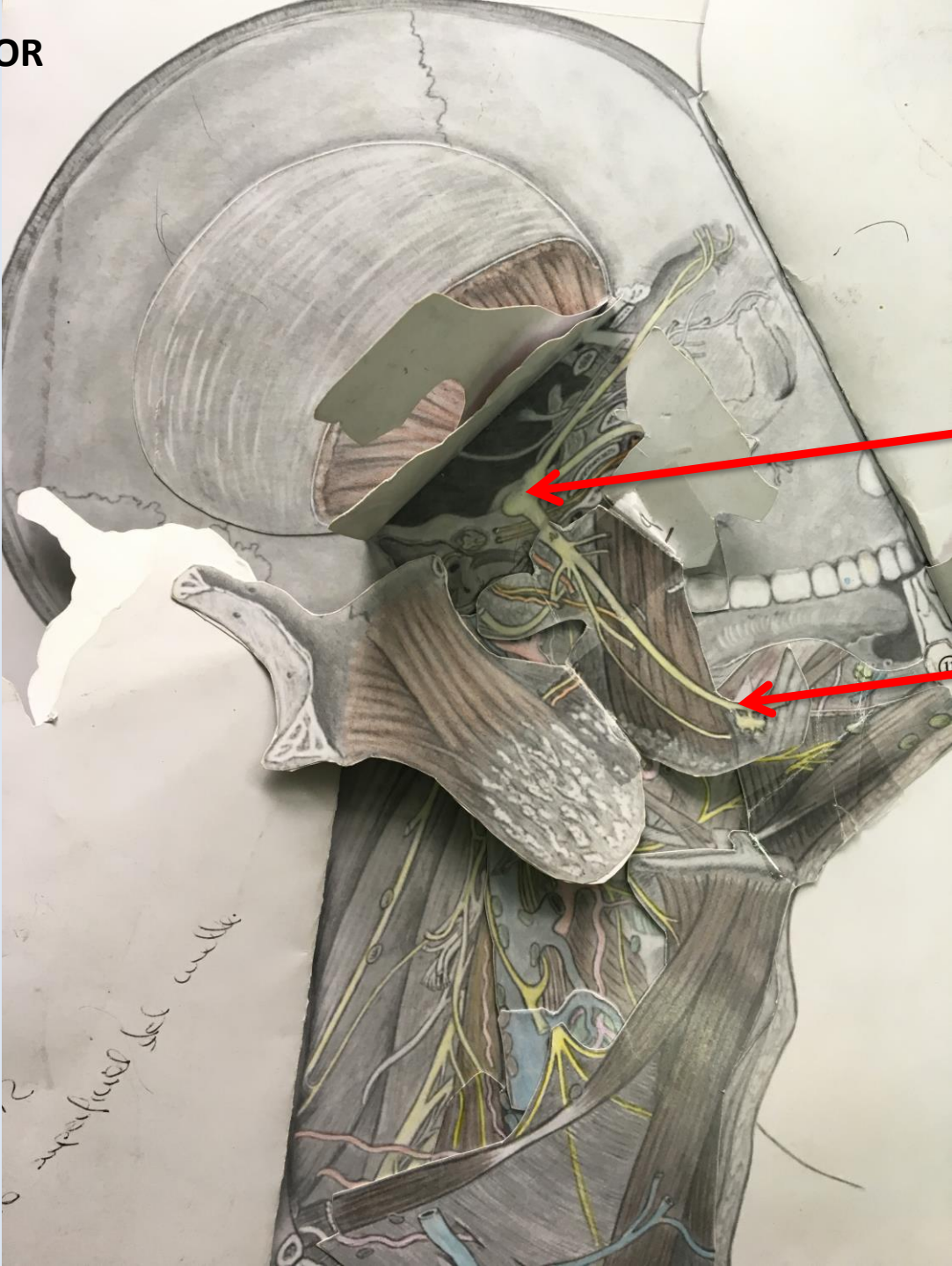

SNM MASTICADOR



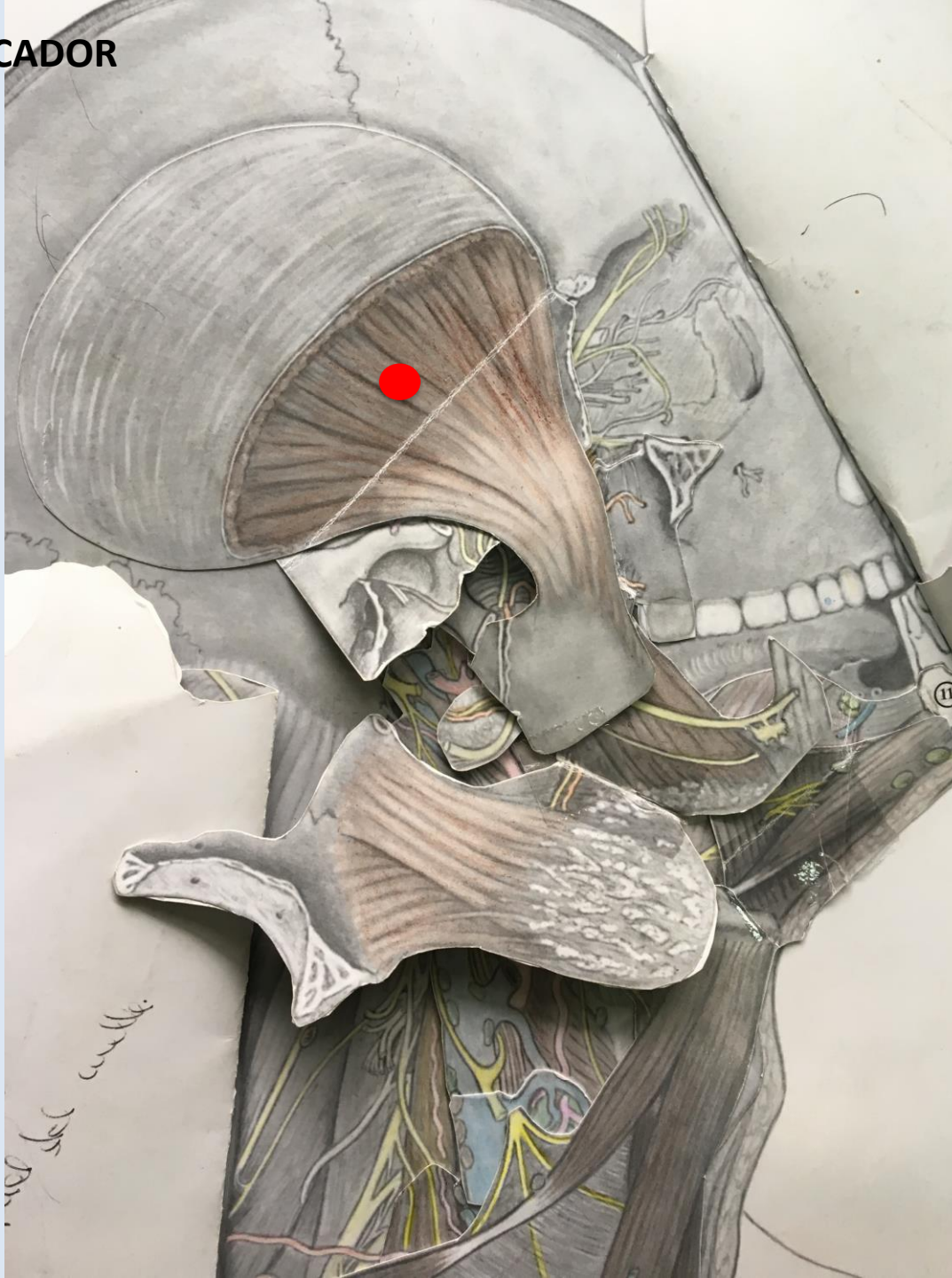

SNM MASTICADOR



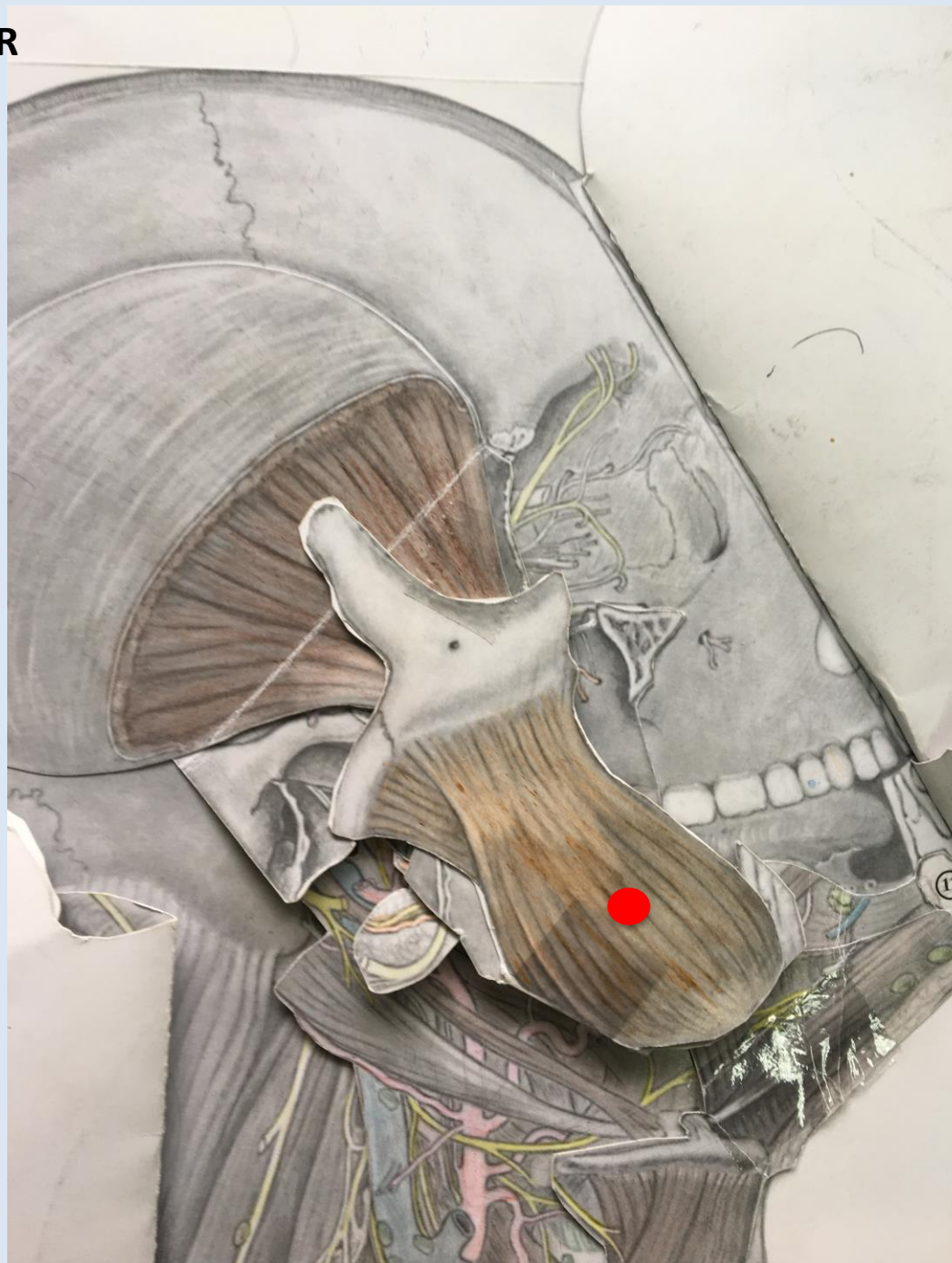

SNM HIPOGLOSO

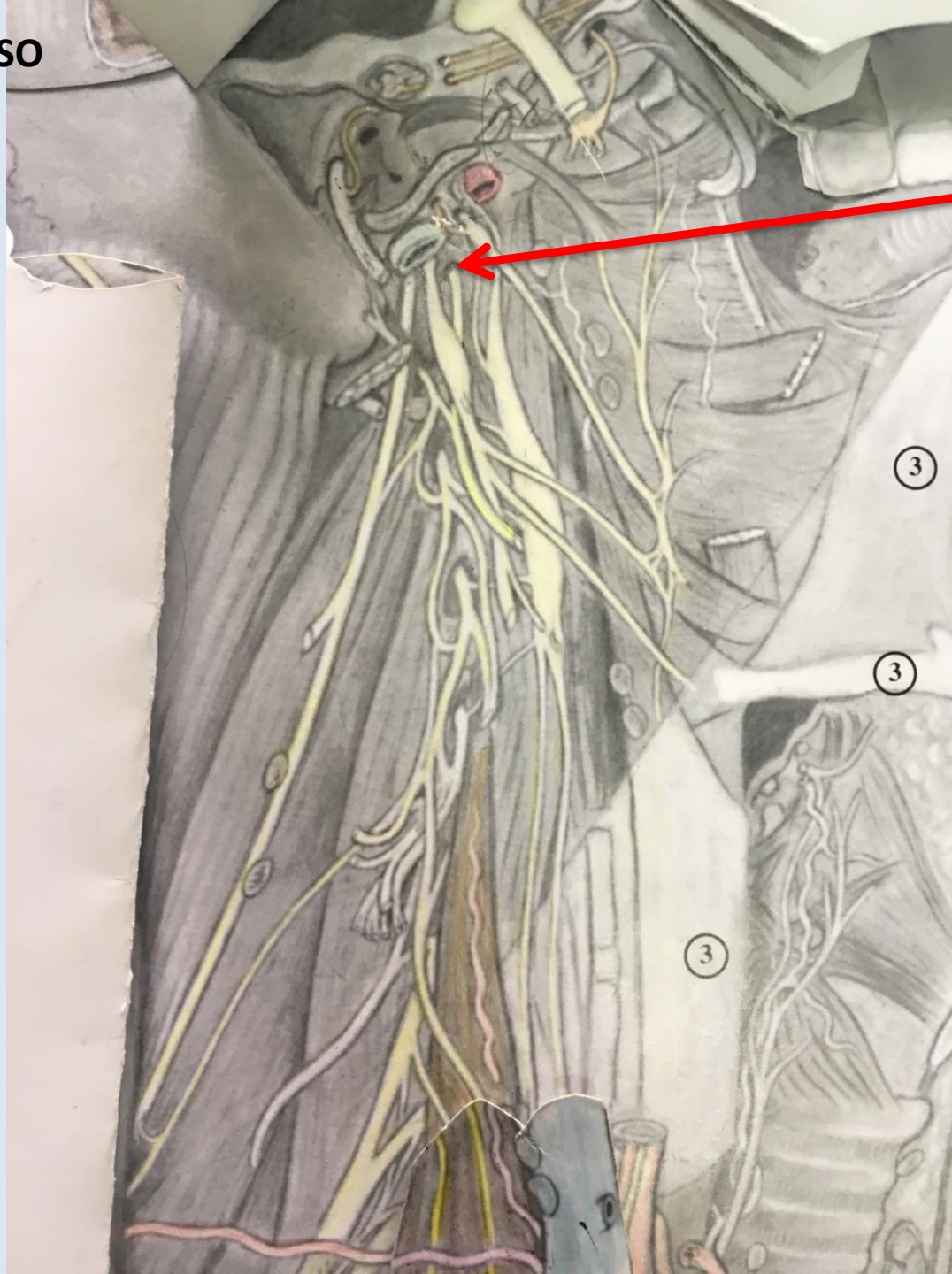

SNM HIPOGLOSO

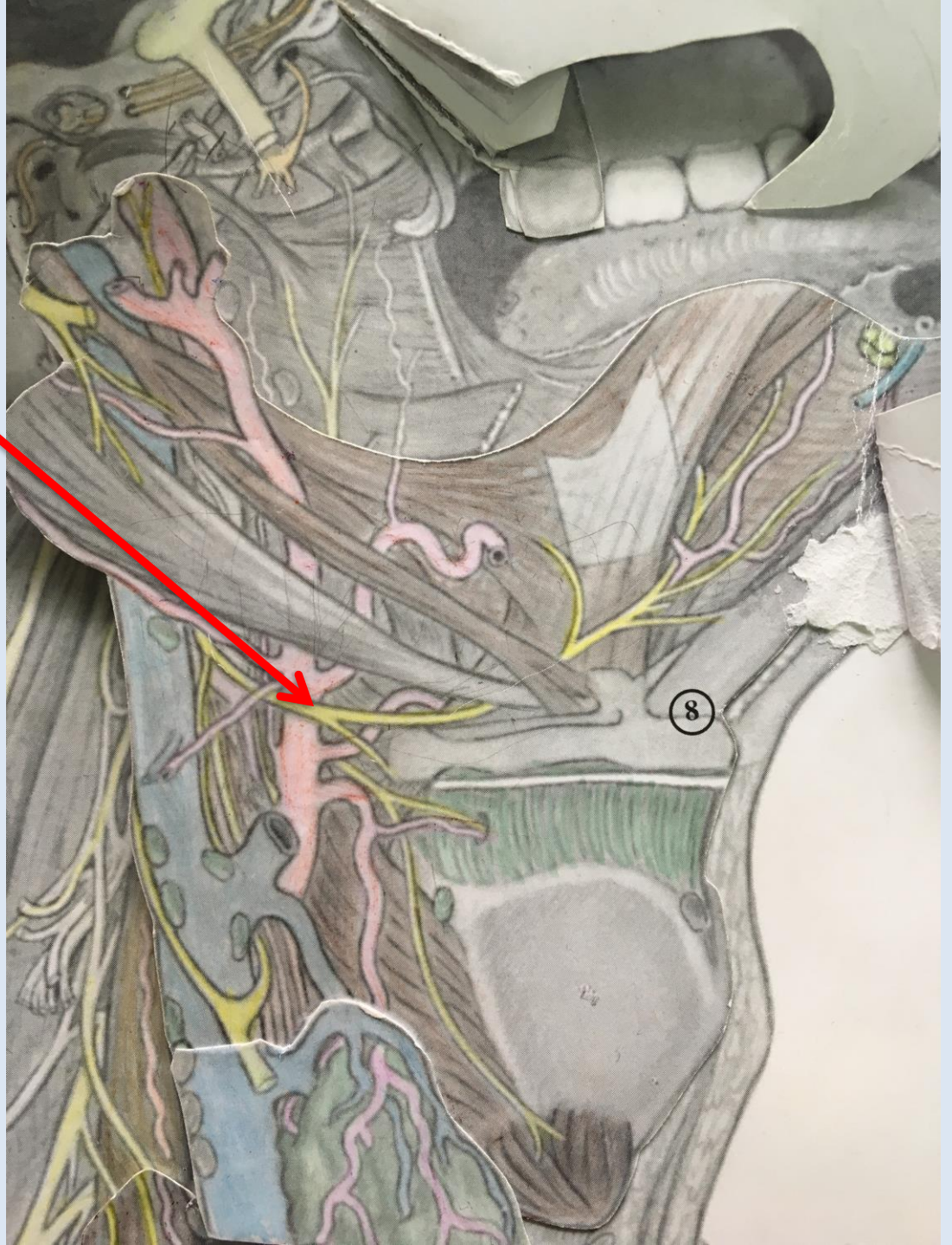

SNM PLEXOFARINGEO

- N. VAGO
- N. GLOSOFARINGEO



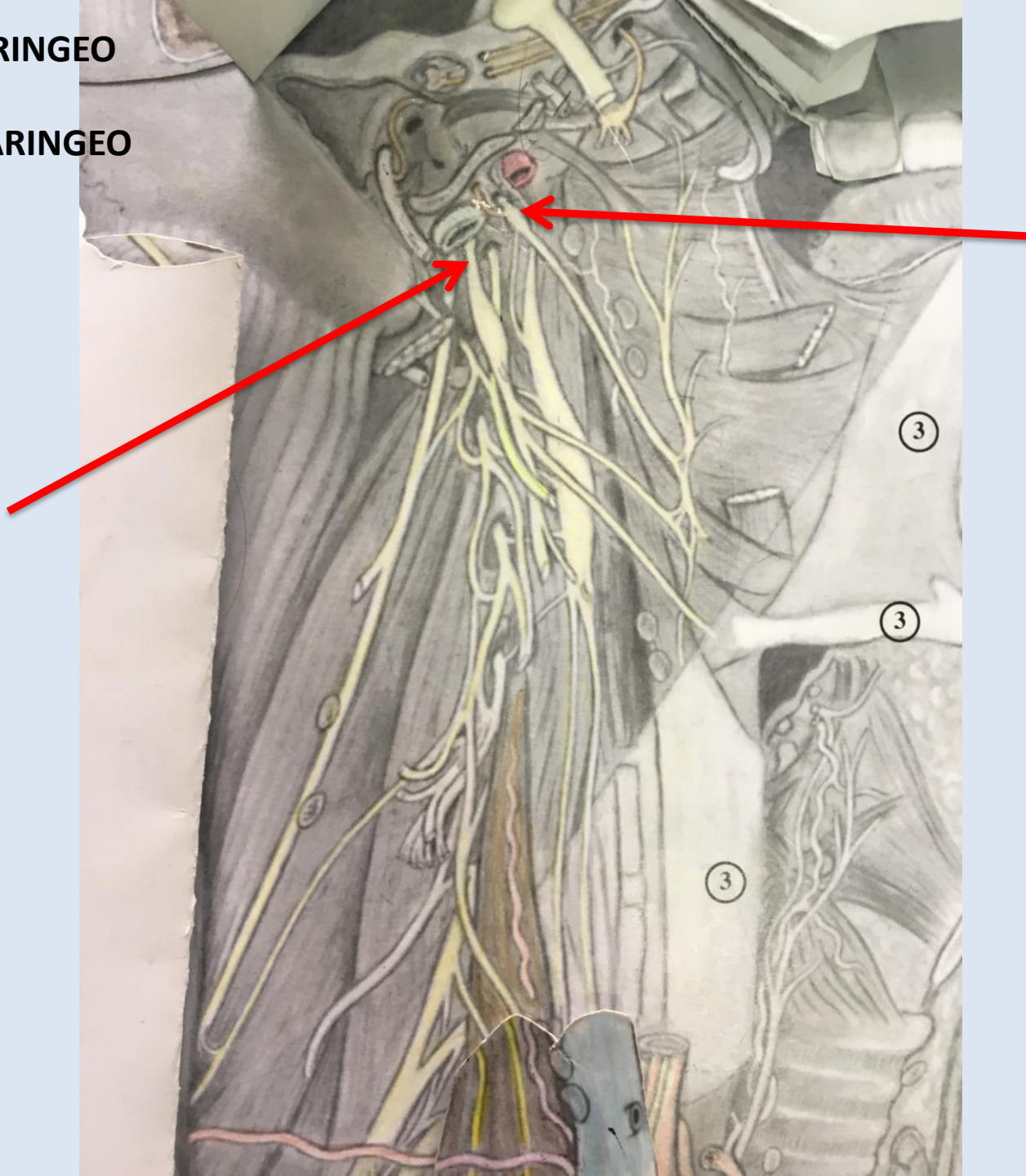

SNM FACIAL



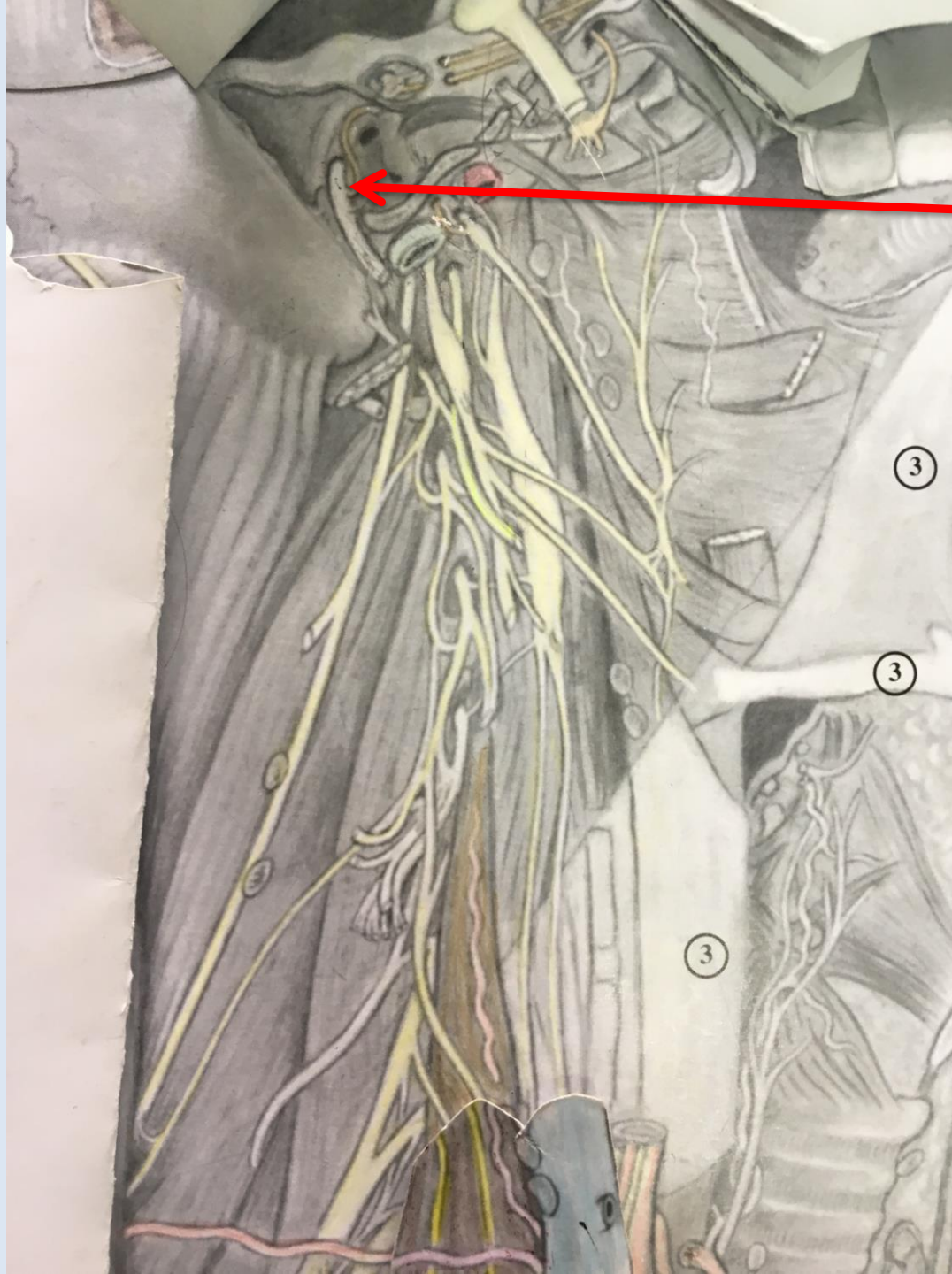

SNM FACIAL

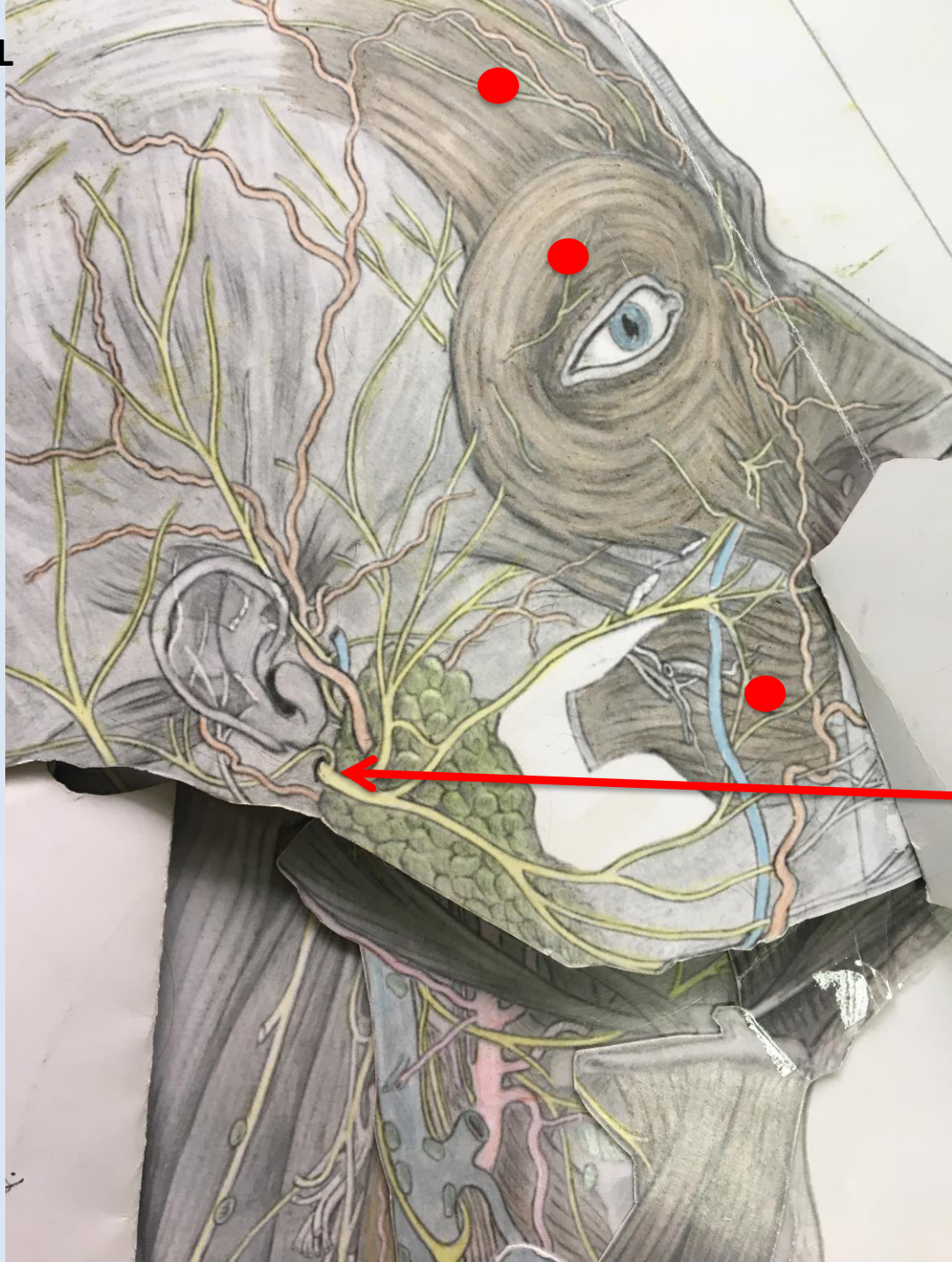

SNM FACIAL



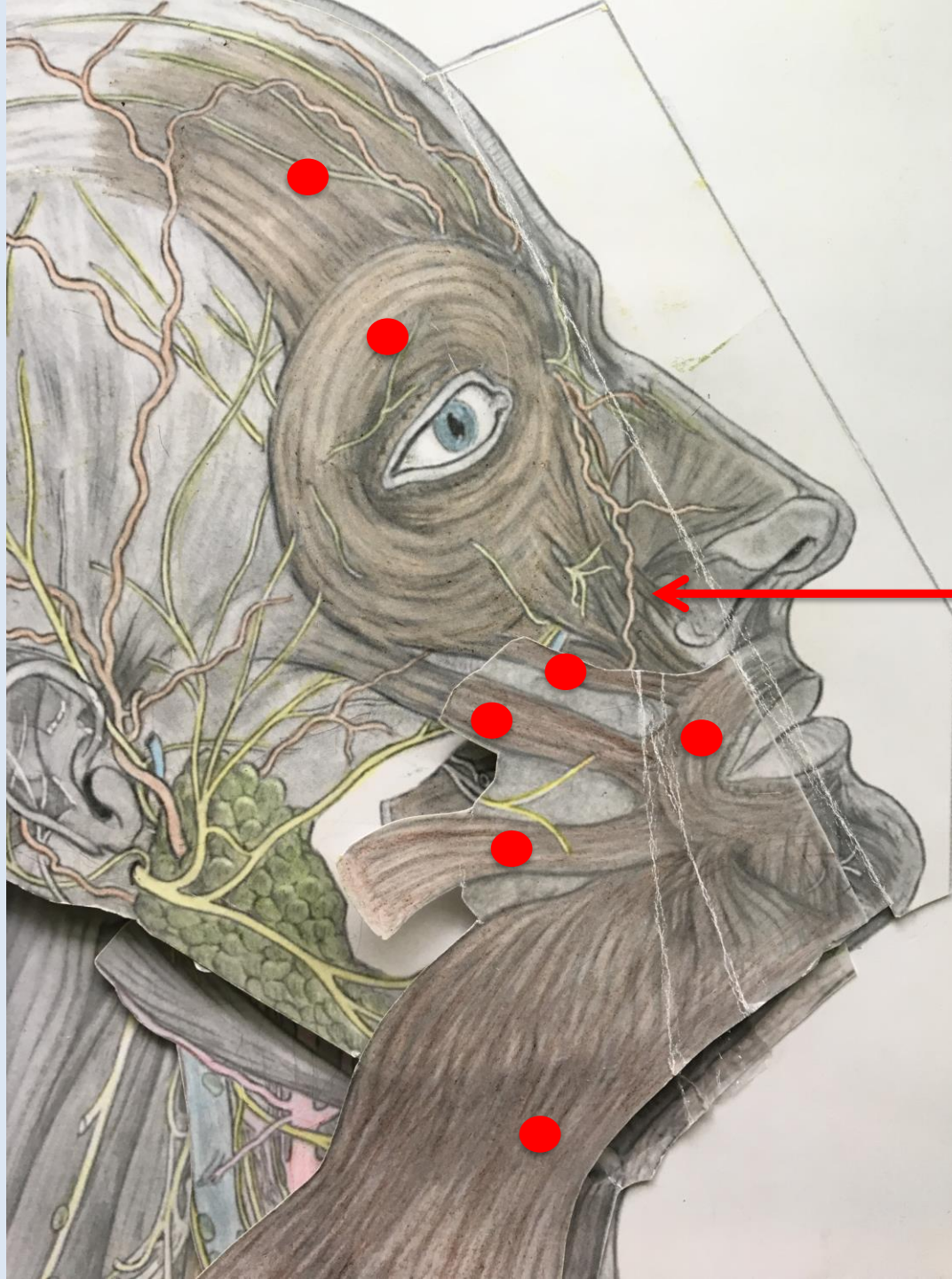

IRRIGACIÓN CABEZA

- Origen art. carótida

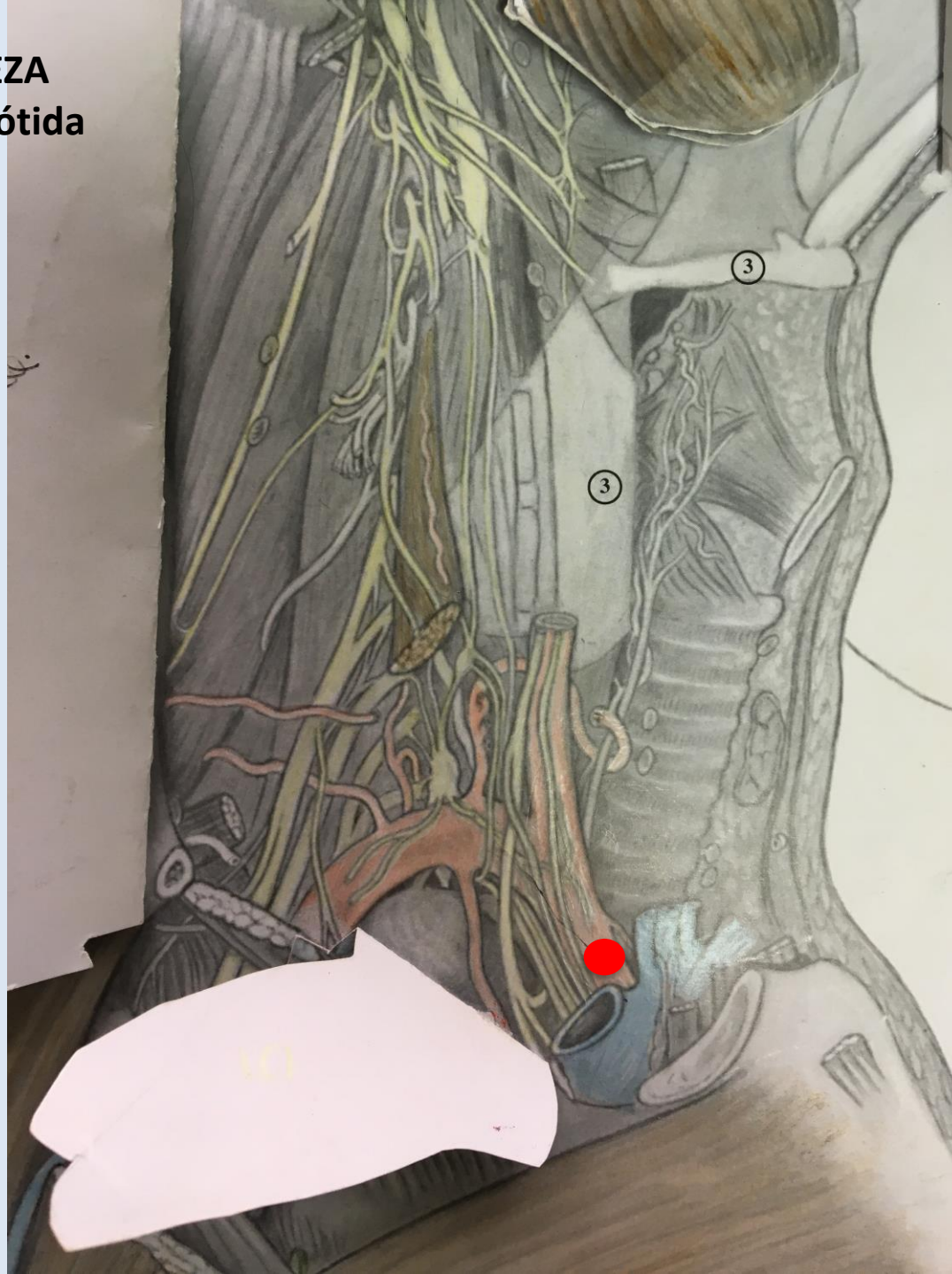

IRRIGACIÓN CABEZA

- Bifurcación carotídea:
Art. carótida externa.

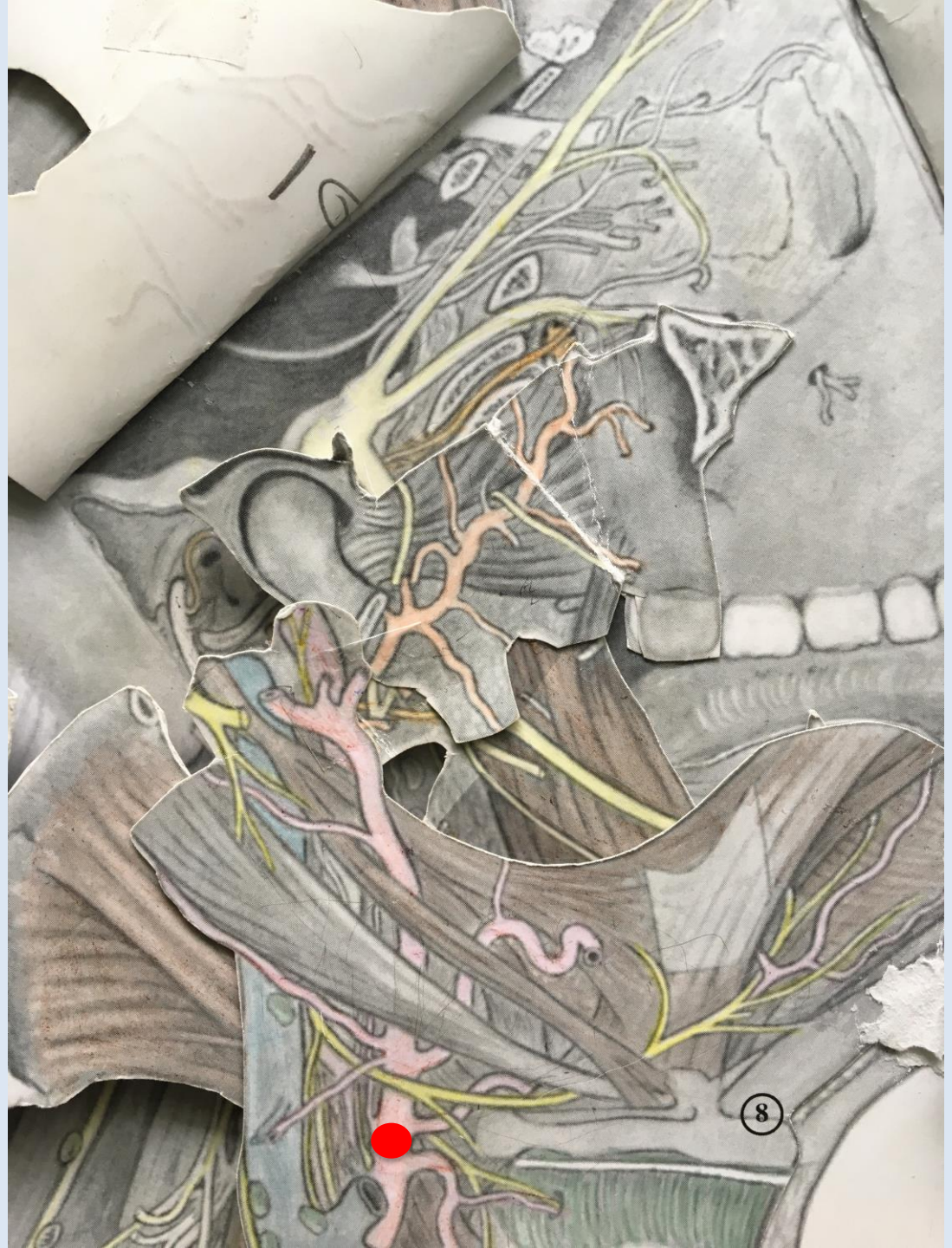

IRRIGACIÓN CABEZA
- Bifurcación carotídea:
Art. carótida interna.

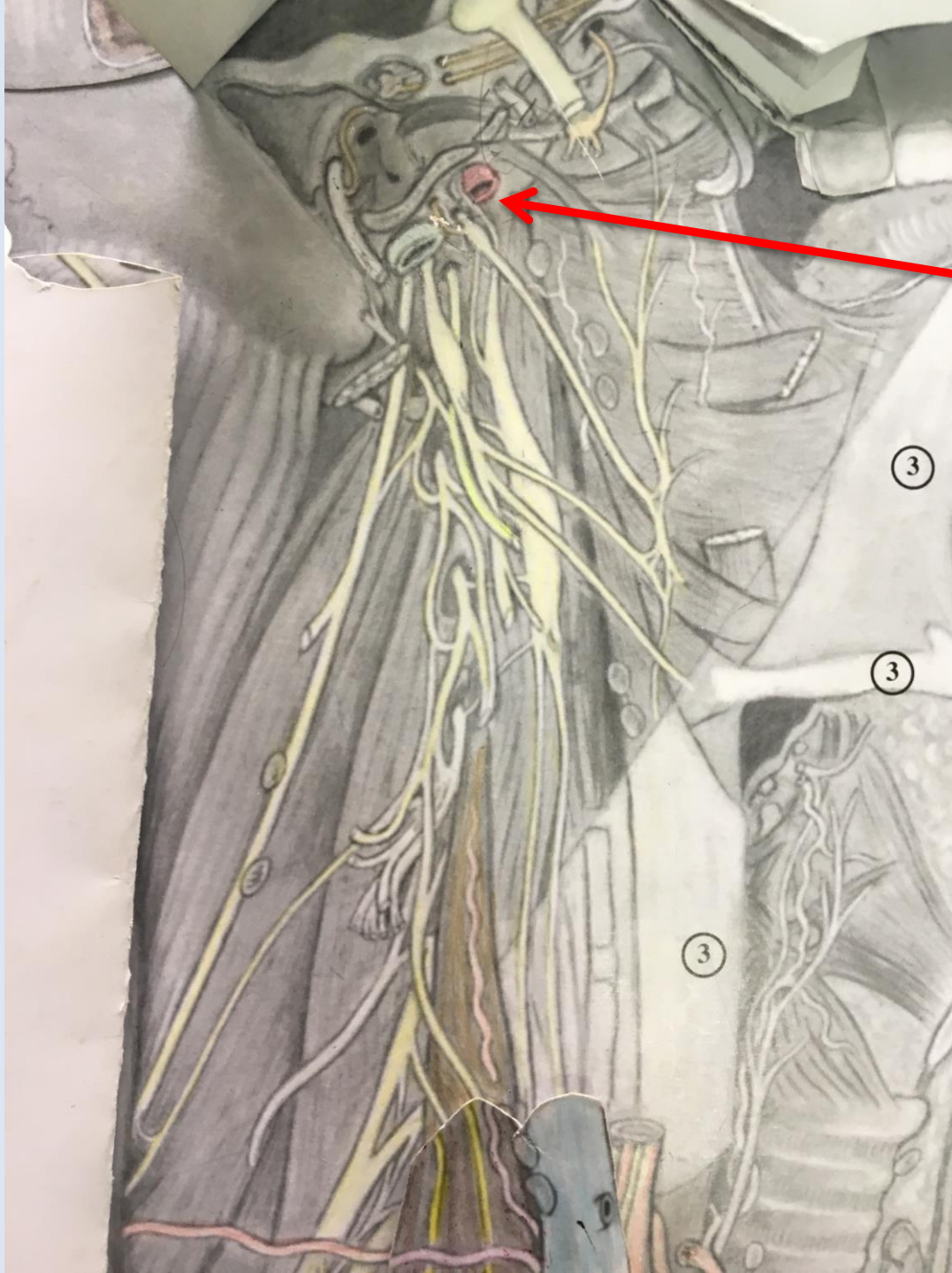

IRRIGACIÓN CABEZA: ramas terminales de la carótida externa

- Art. temporal superficial
- Art. maxilar interna



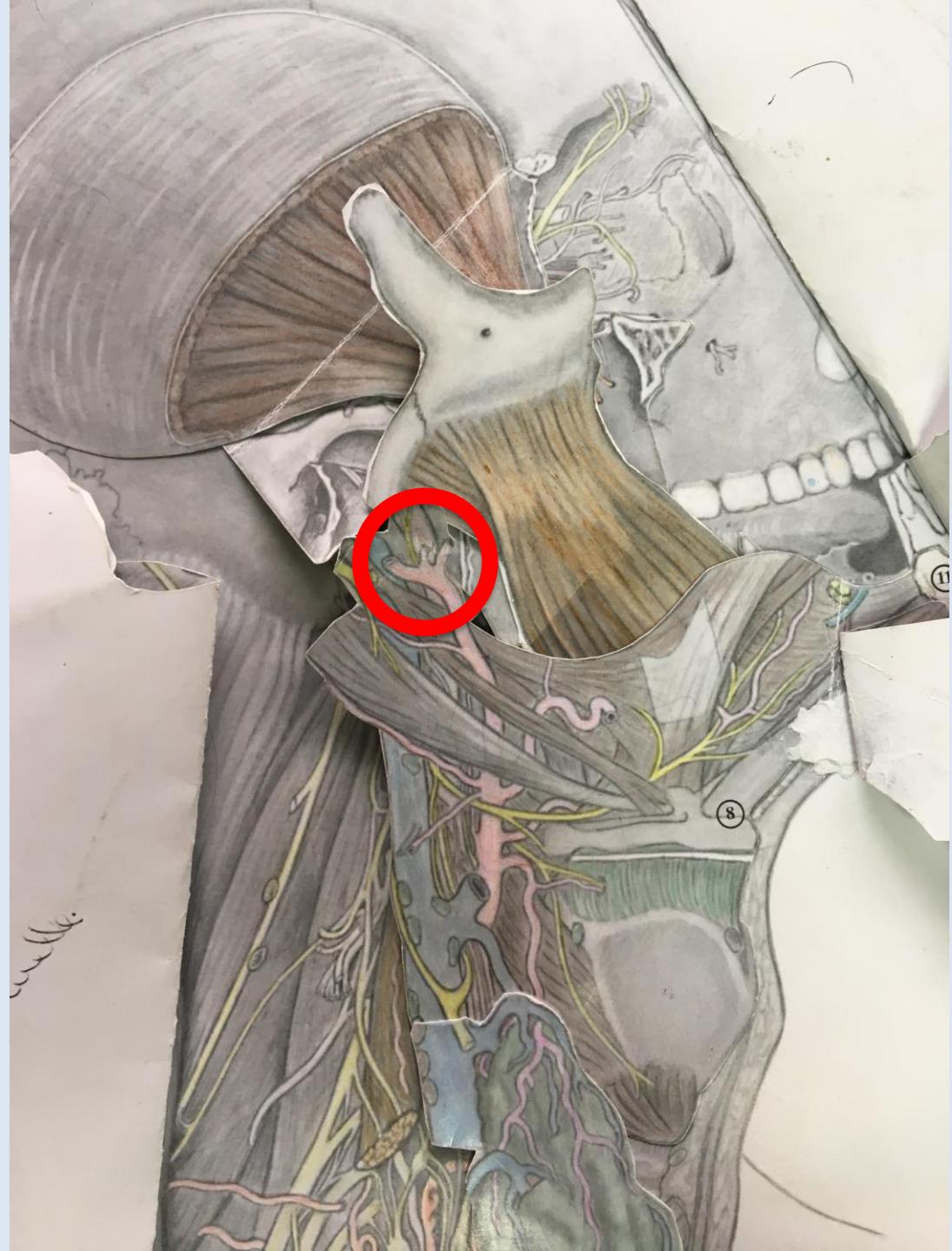

**IRRIGACIÓN CABEZA: ramas
terminales de la carótida externa**
- **Art. temporal superficial**



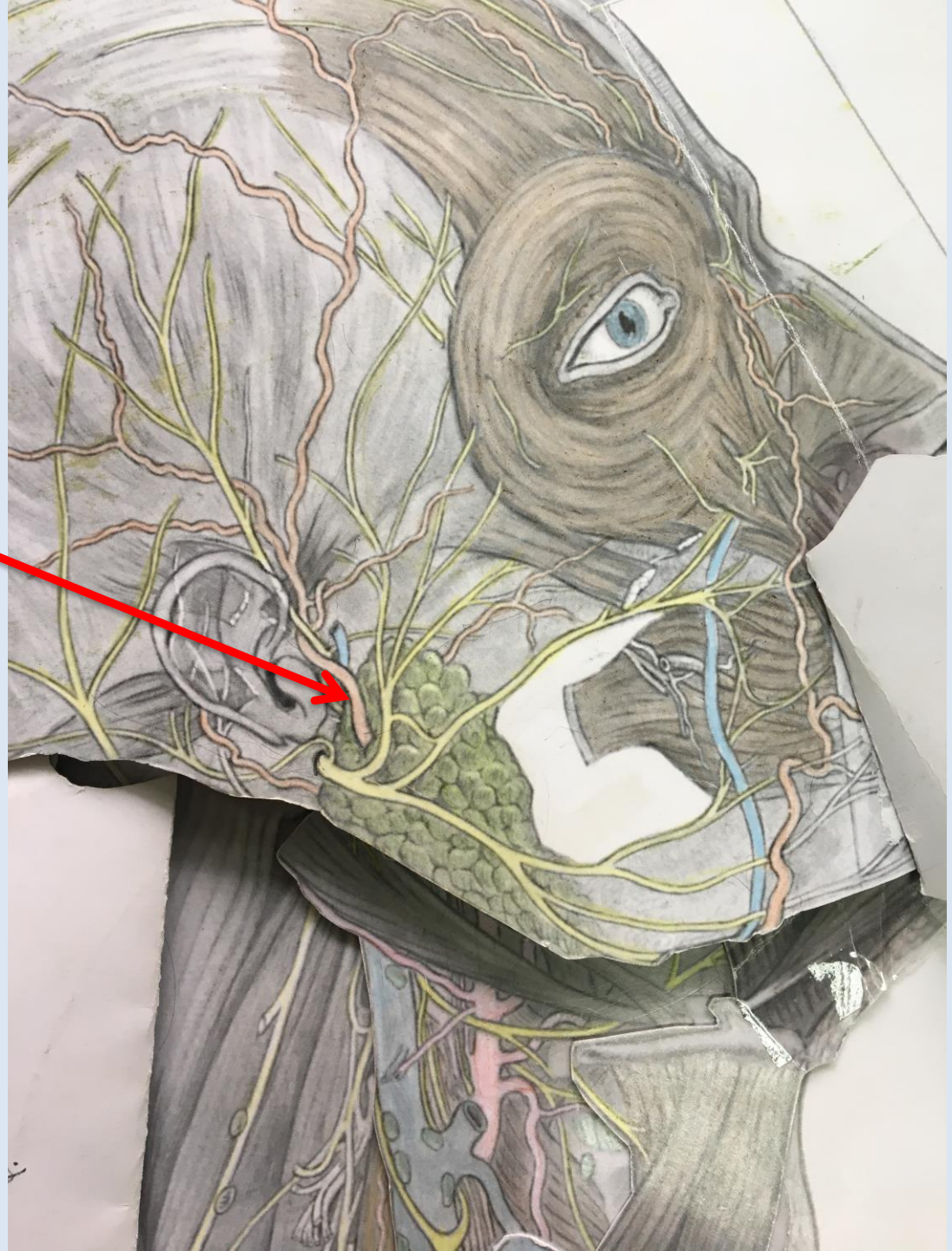

**IRRIGACIÓN CABEZA: ramas
terminales de la carótida externa**
- Art. maxilar interna

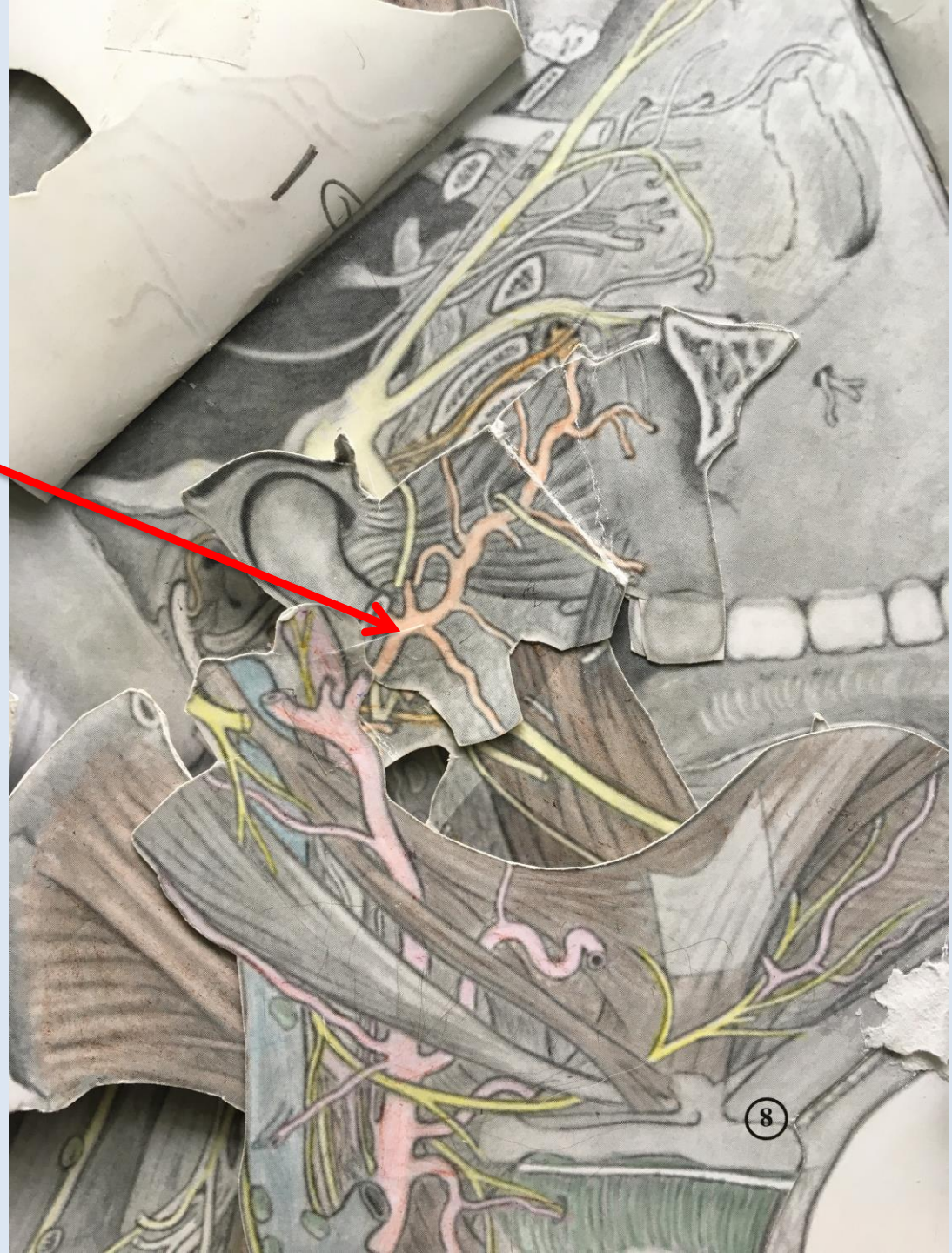

RETORNO VENOSO:

- Vena yugular profunda



RETORNO VENOSO:
- Vena yugular superficial

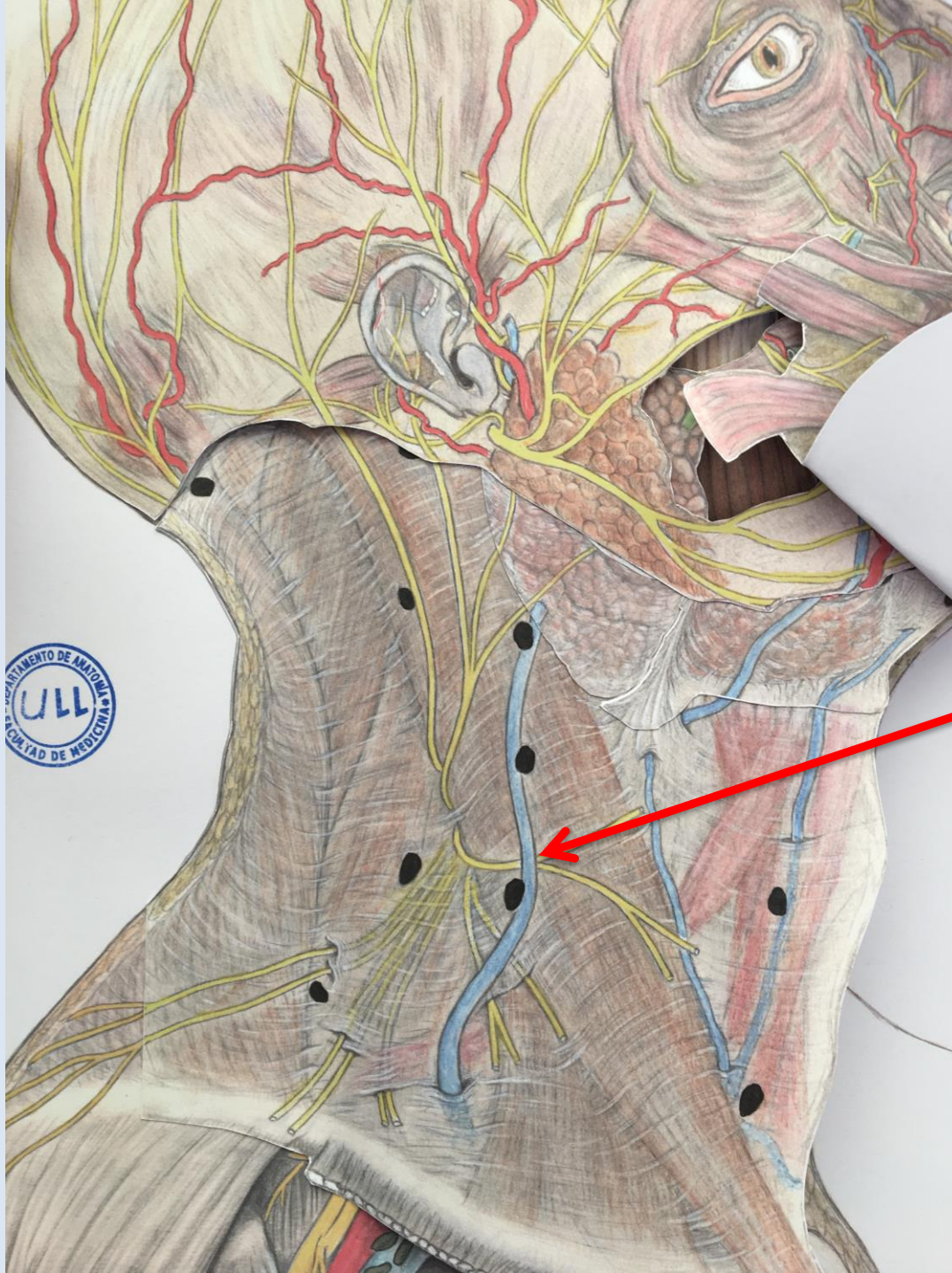

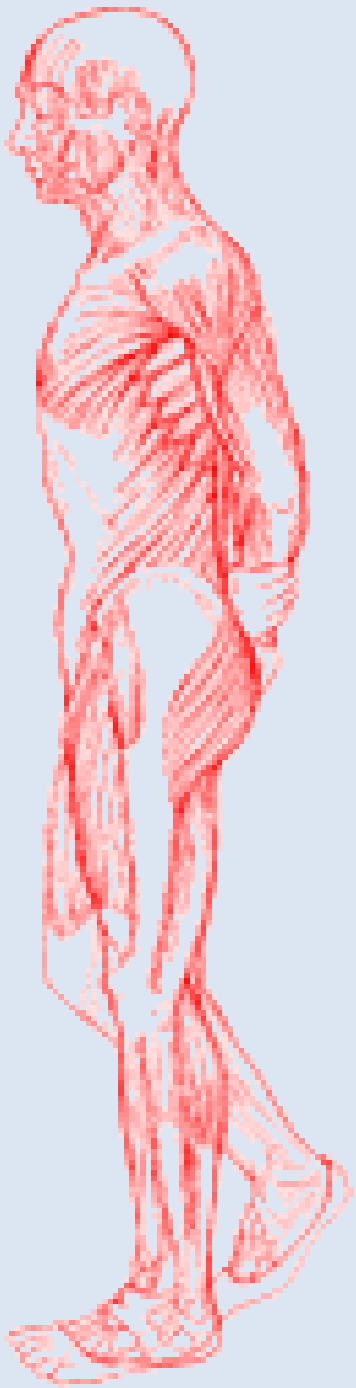

Práctica 3b

Tórax









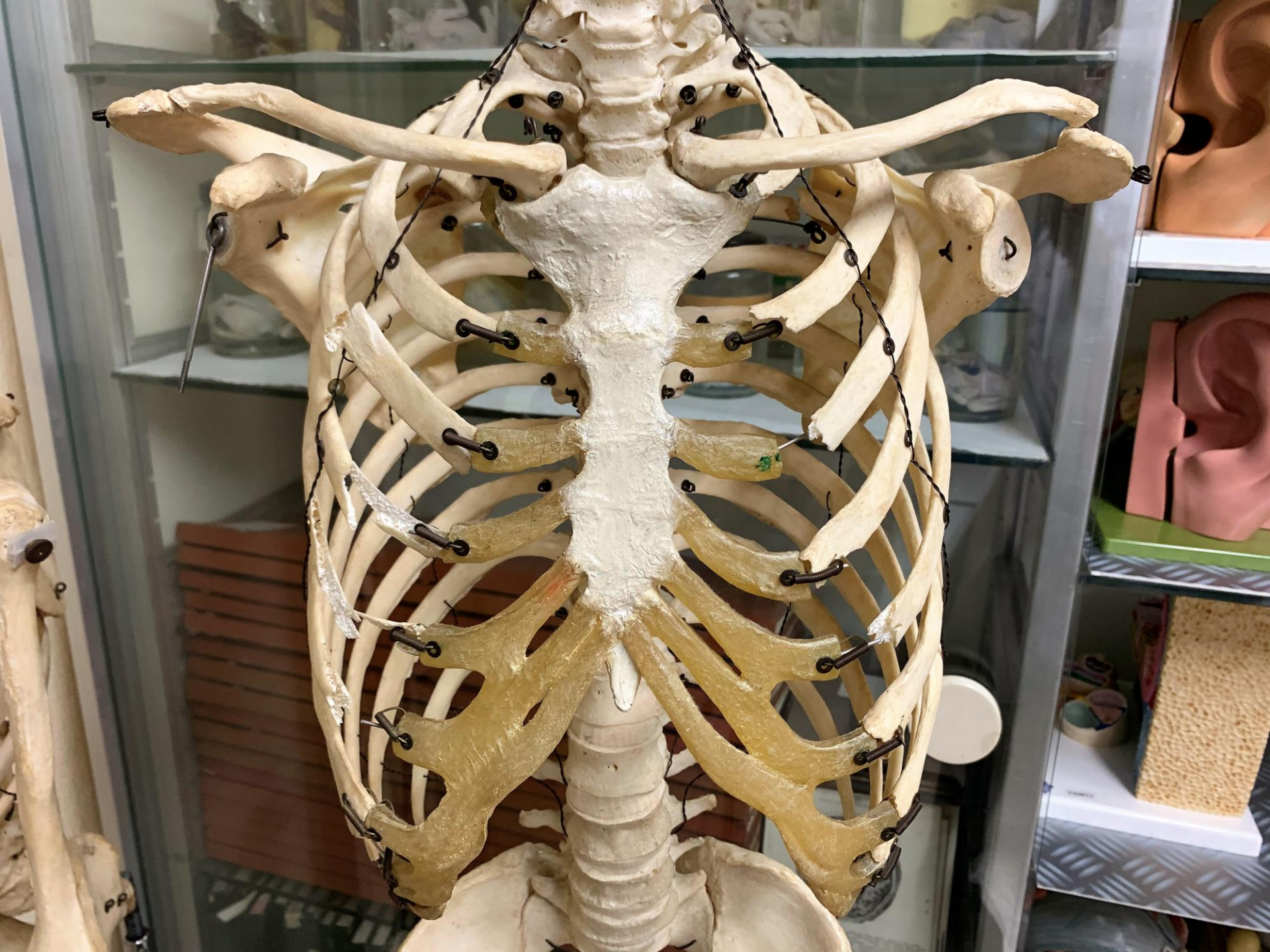

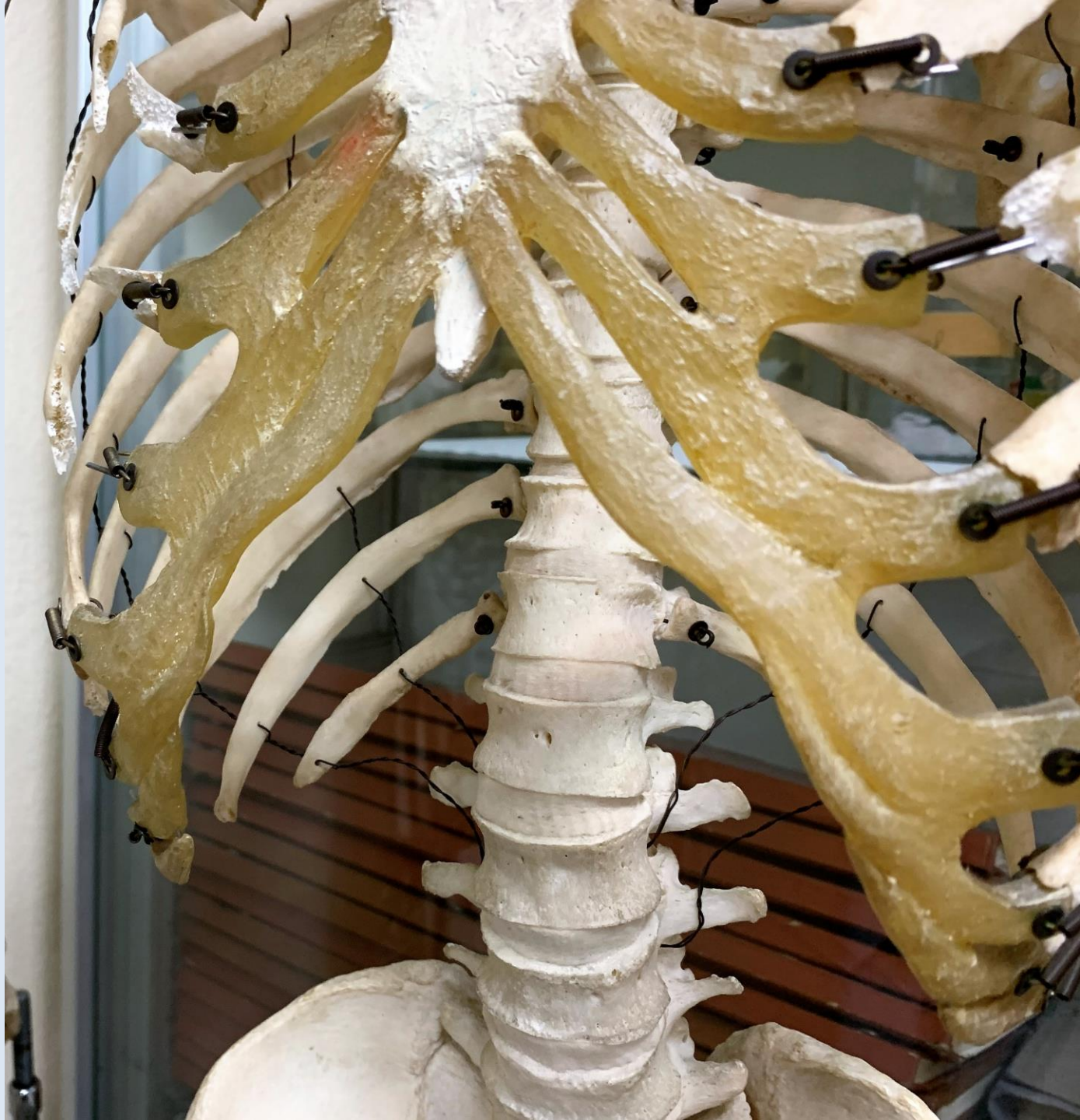

MÚSCULOS DE LA CAJA TORÁCICA



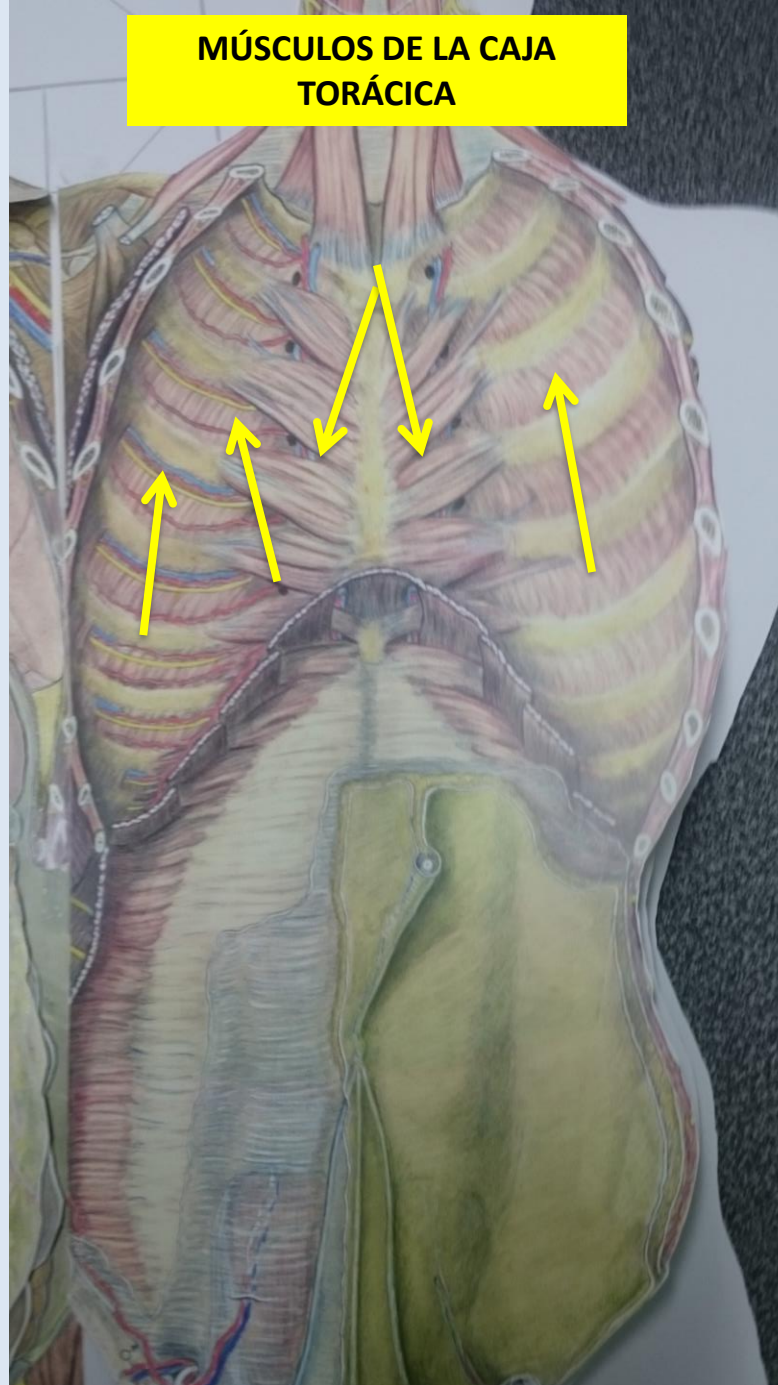

MÚSCULOS DE LA CAJA TORÁCICA



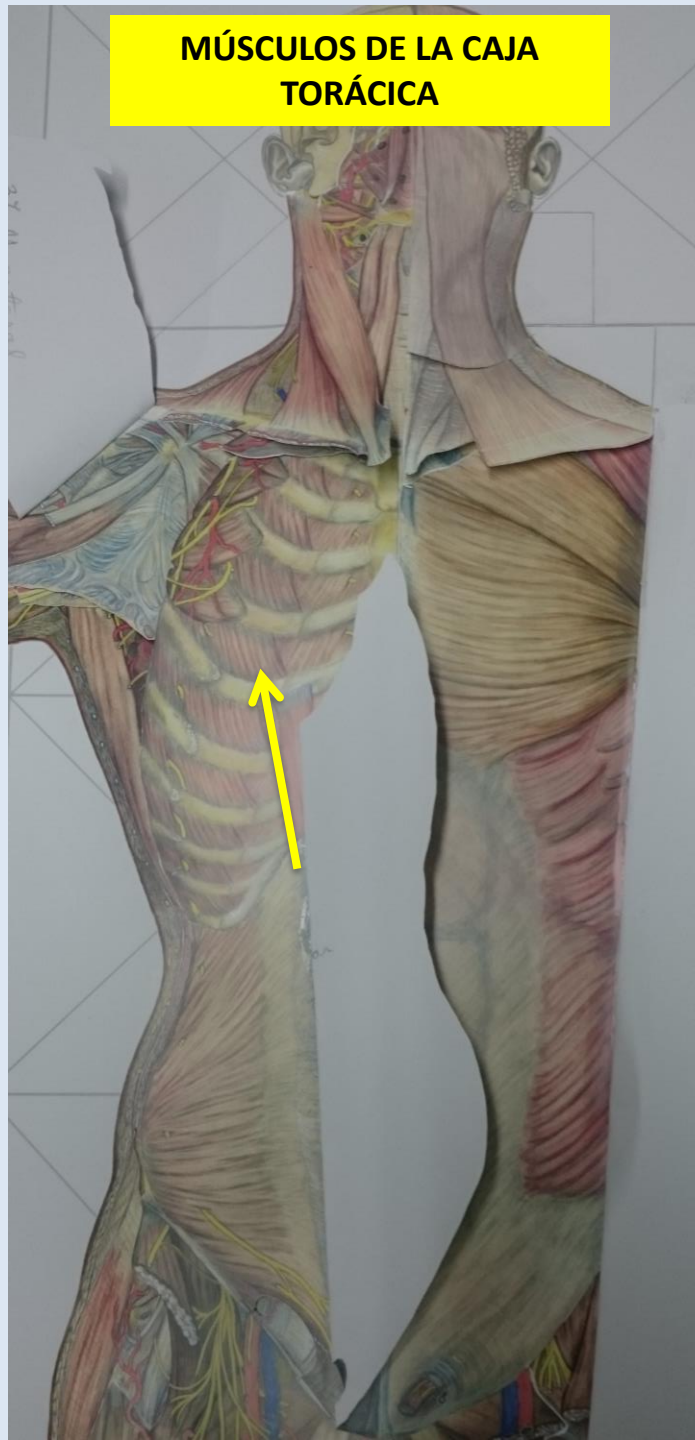

MÚSCULOS DE LA CAJA TORÁCICA



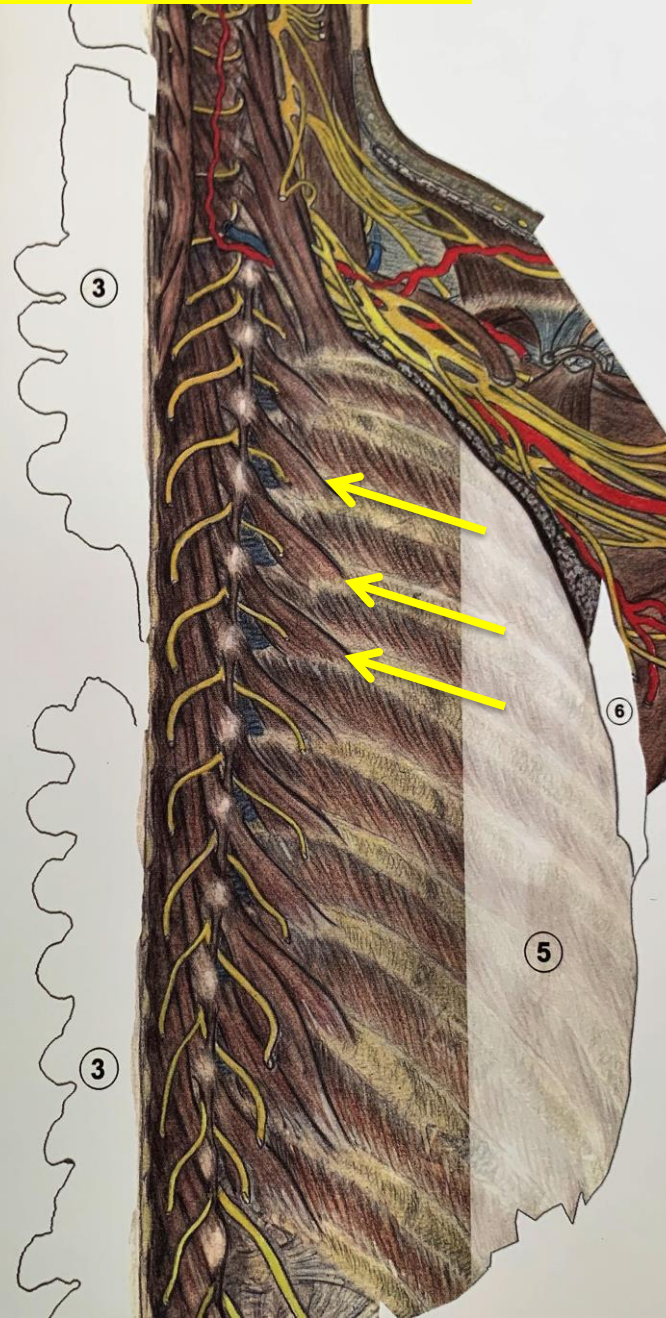

MÚSCULOS DE LA PARED ANTEROLATERAL DEL ABDOMEN



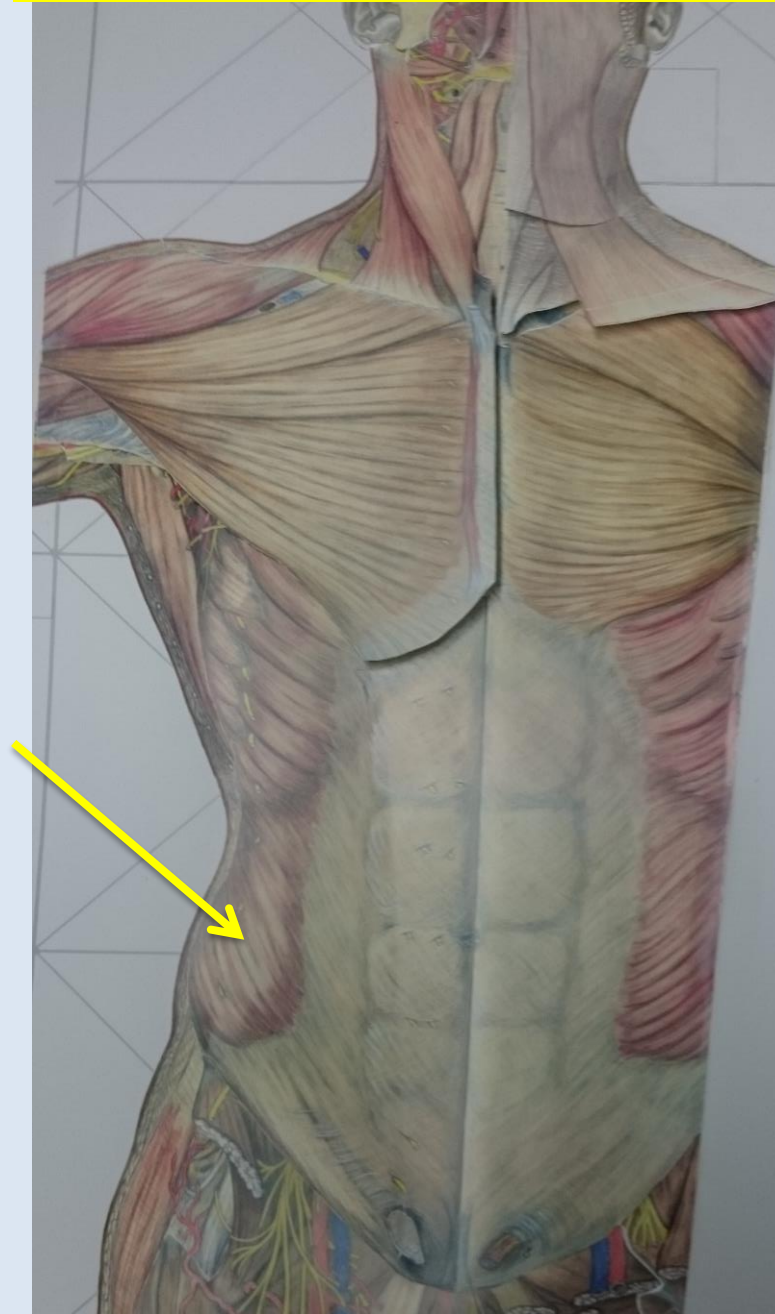

MÚSCULOS DE LA PARED ANTEROLATERAL DEL ABDOMEN



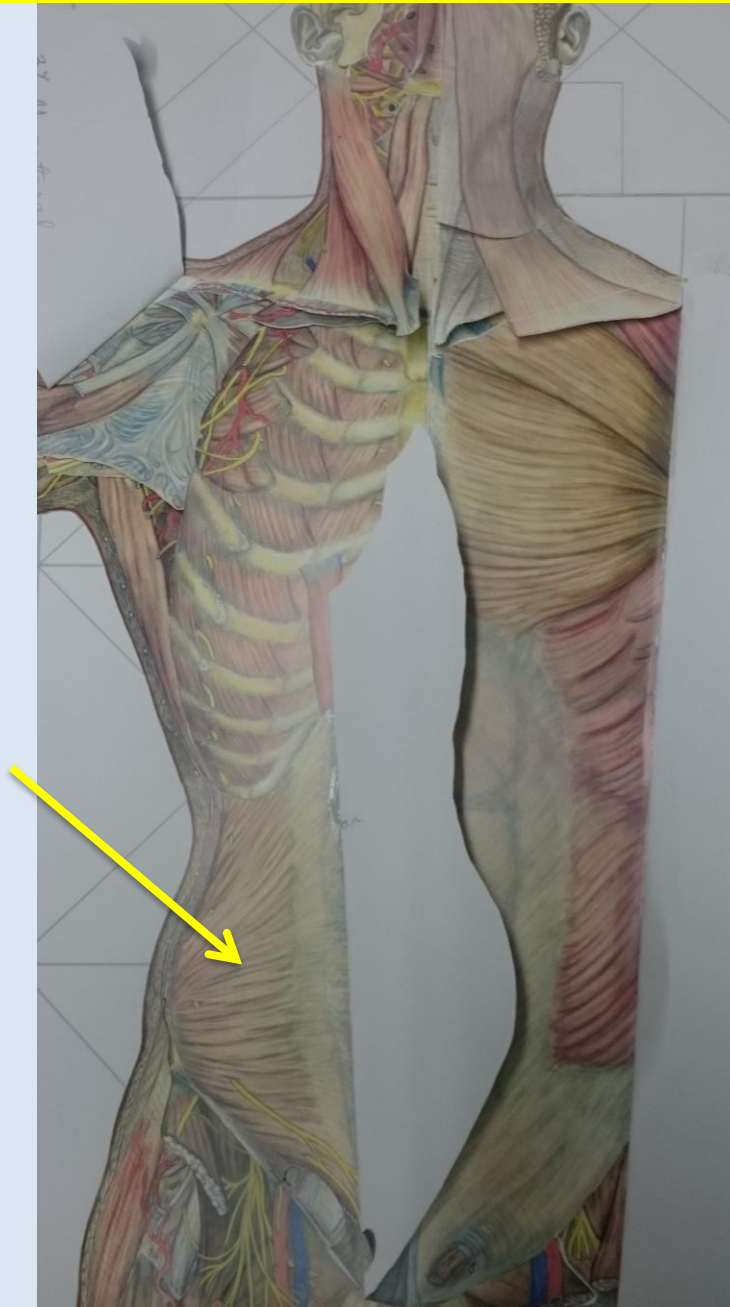

MÚSCULOS DE LA PARED ANTEROLATERAL DEL ABDOMEN



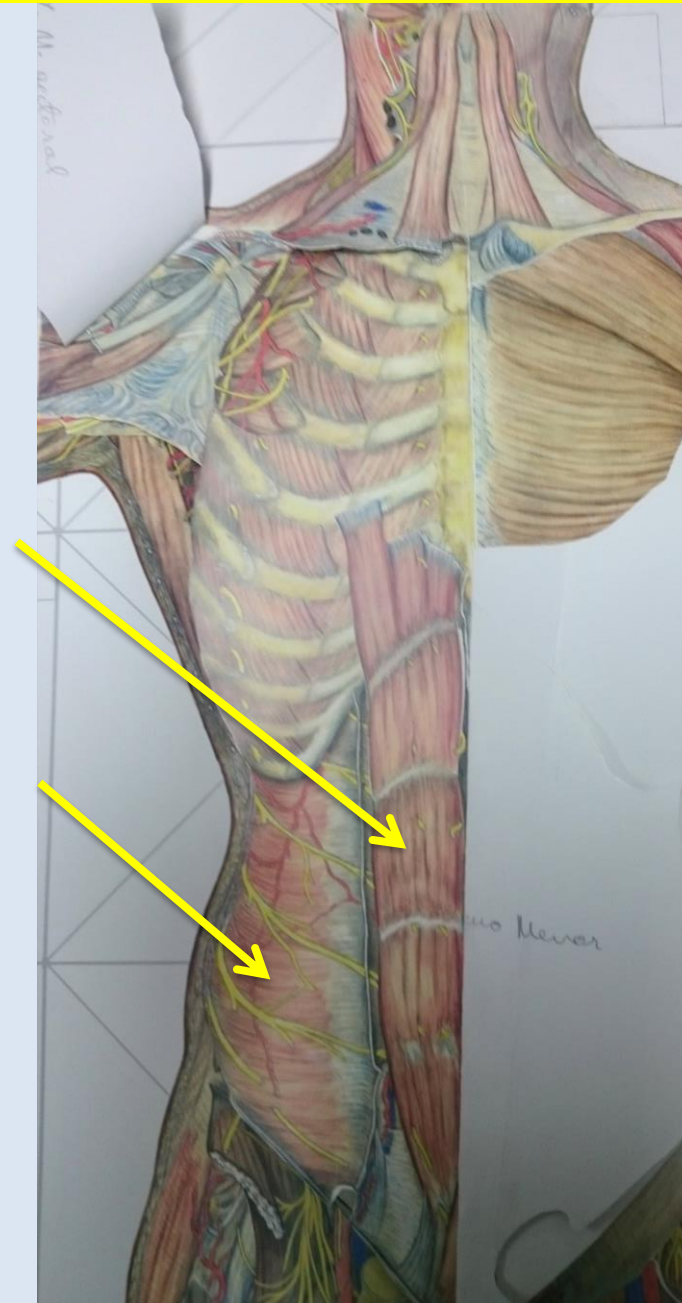

MÚSCULOS DE LA PARED POSTERIOR DEL ABDOMEN



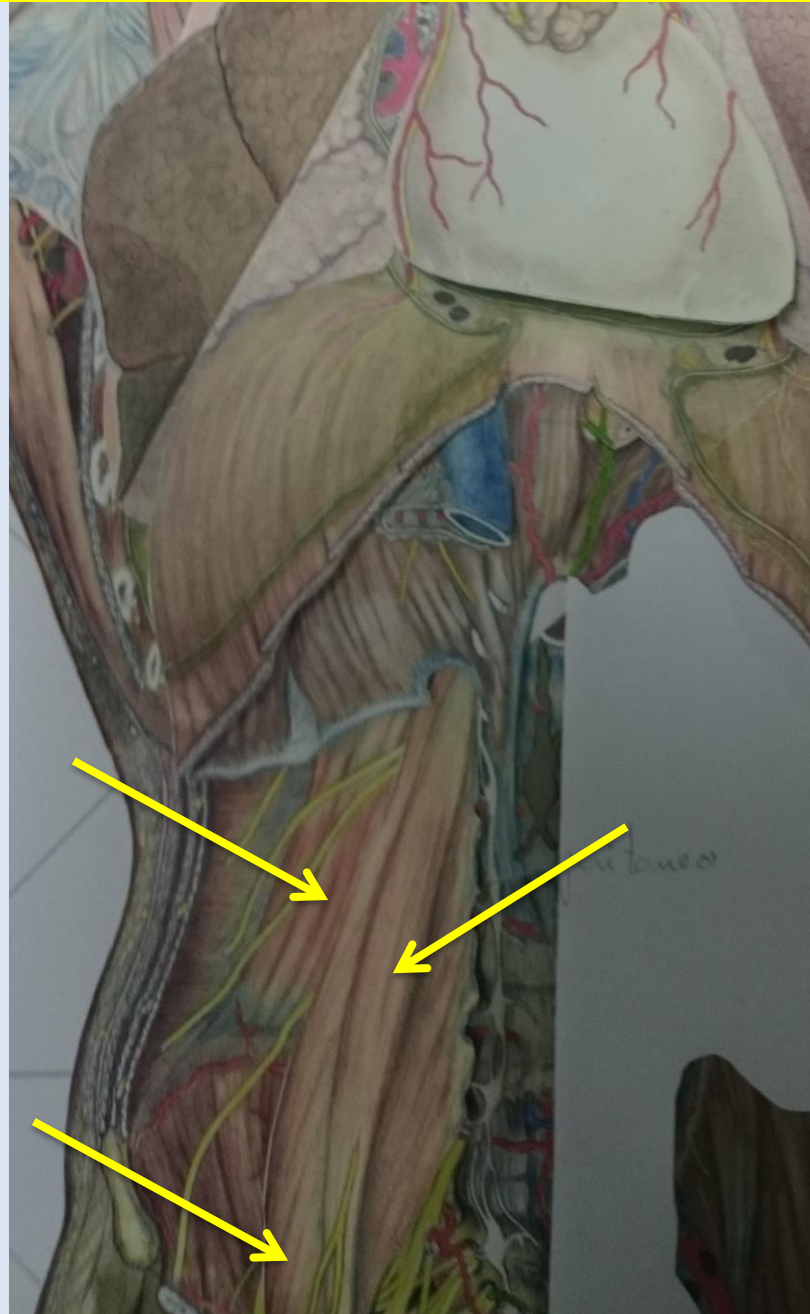

MÚSCULOS DEL TECHO DEL ABDOMEN



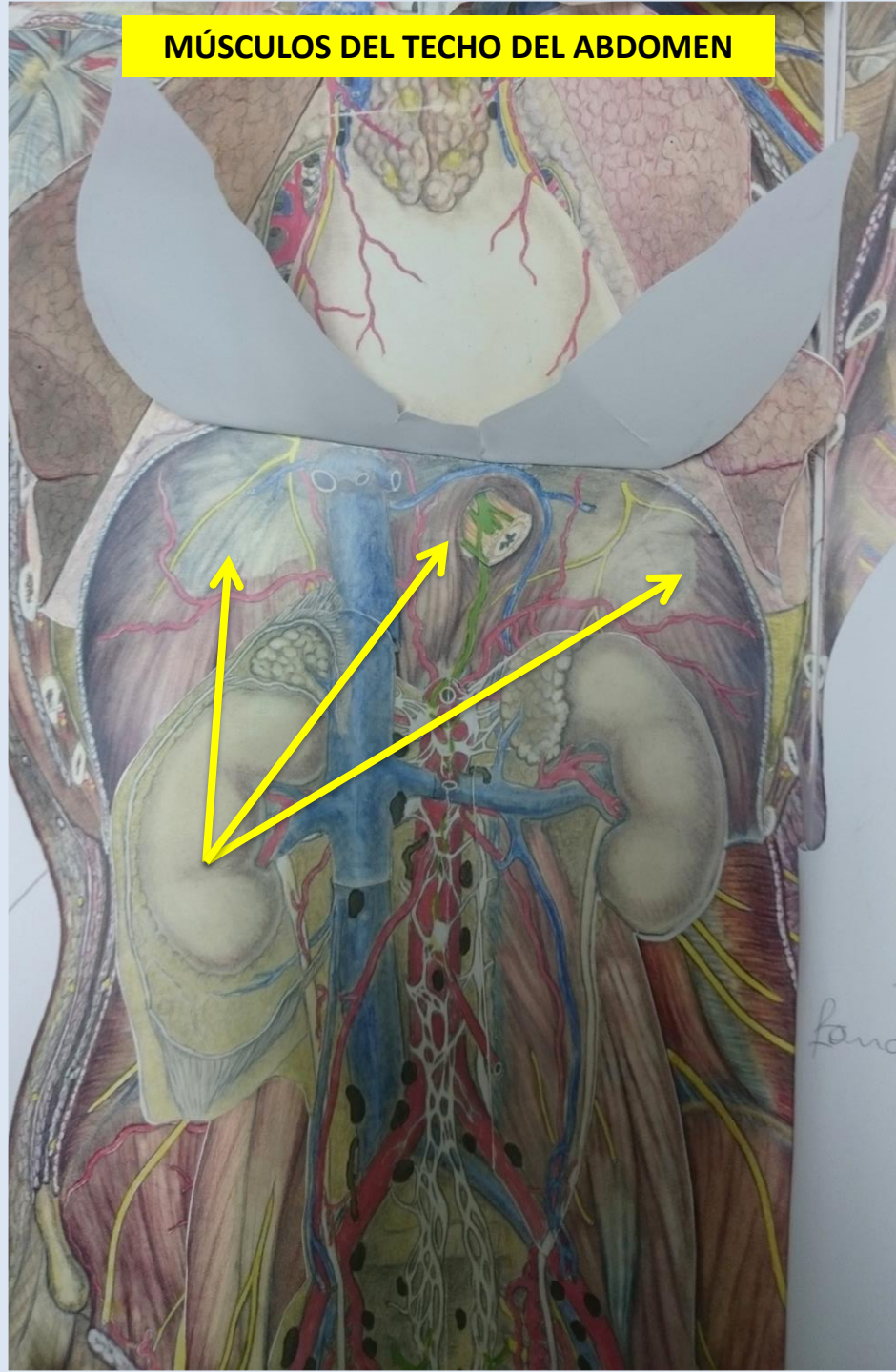

MÚSCULOS DEL TECHO DEL ABDOMEN

