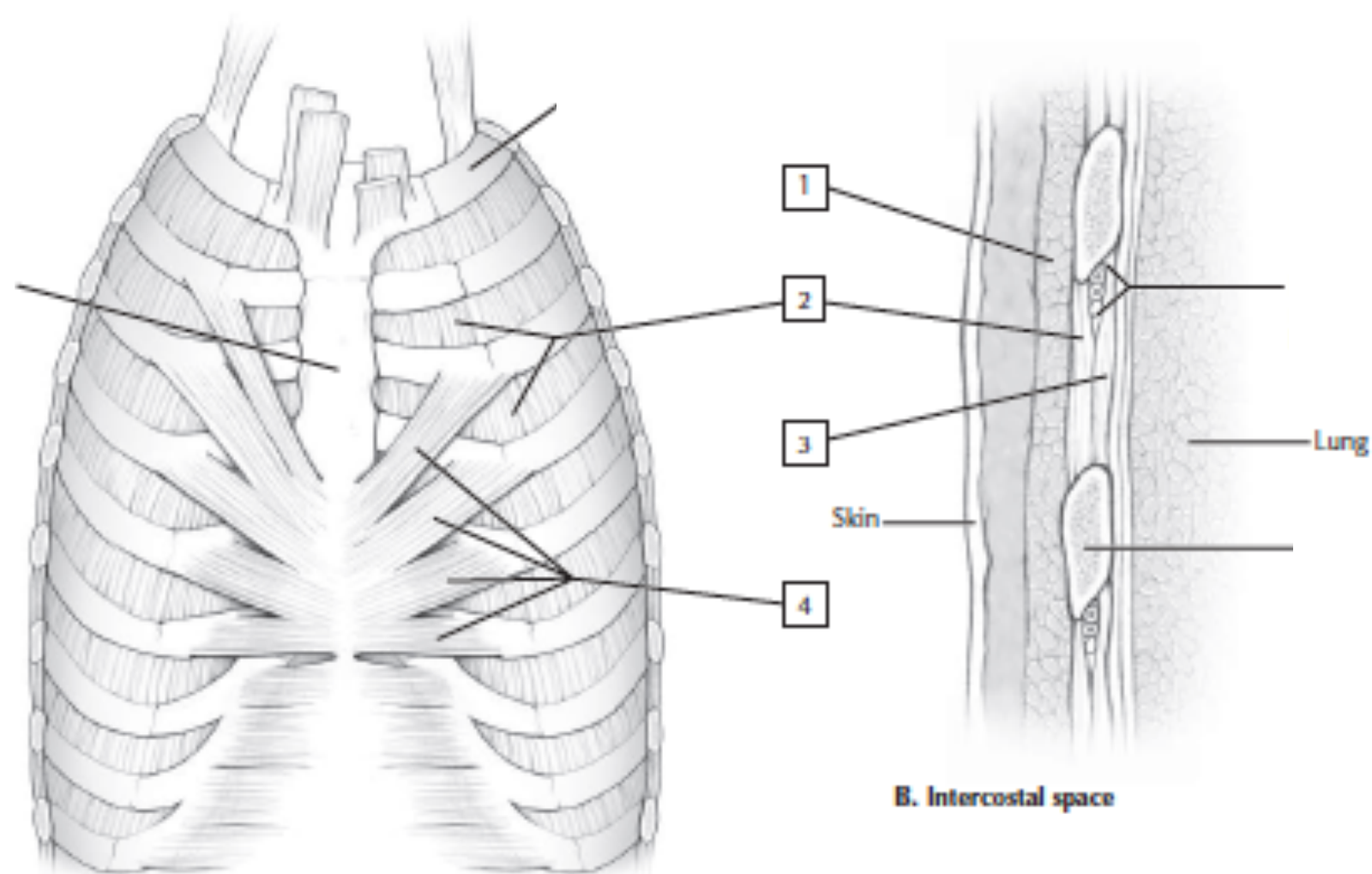


A. Anterior view

B. Intercostal space

Spinal (radicular, or segmental medullary)
branch of posterior intercostal artery
/

Right side:
deeper
dissection

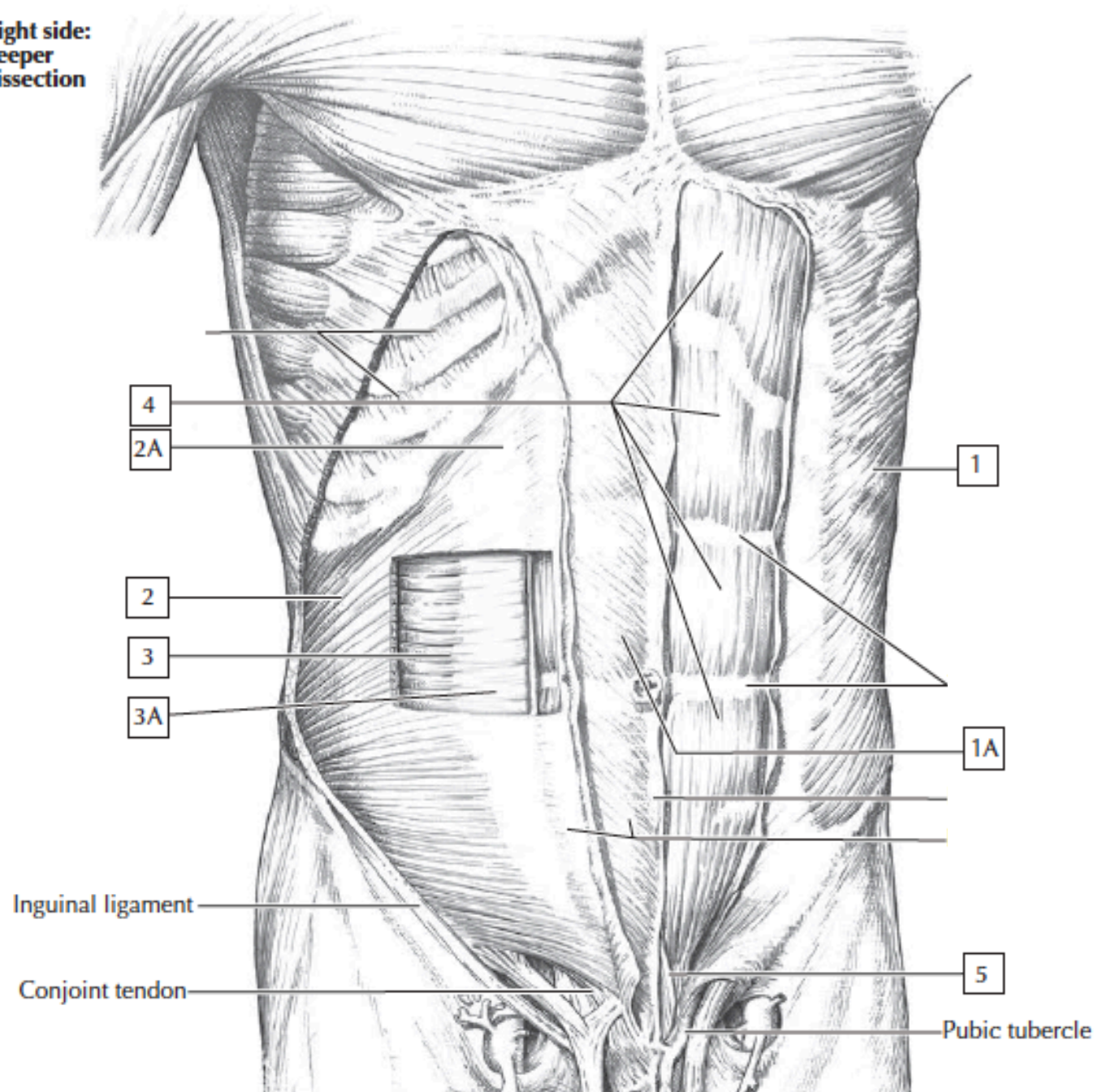

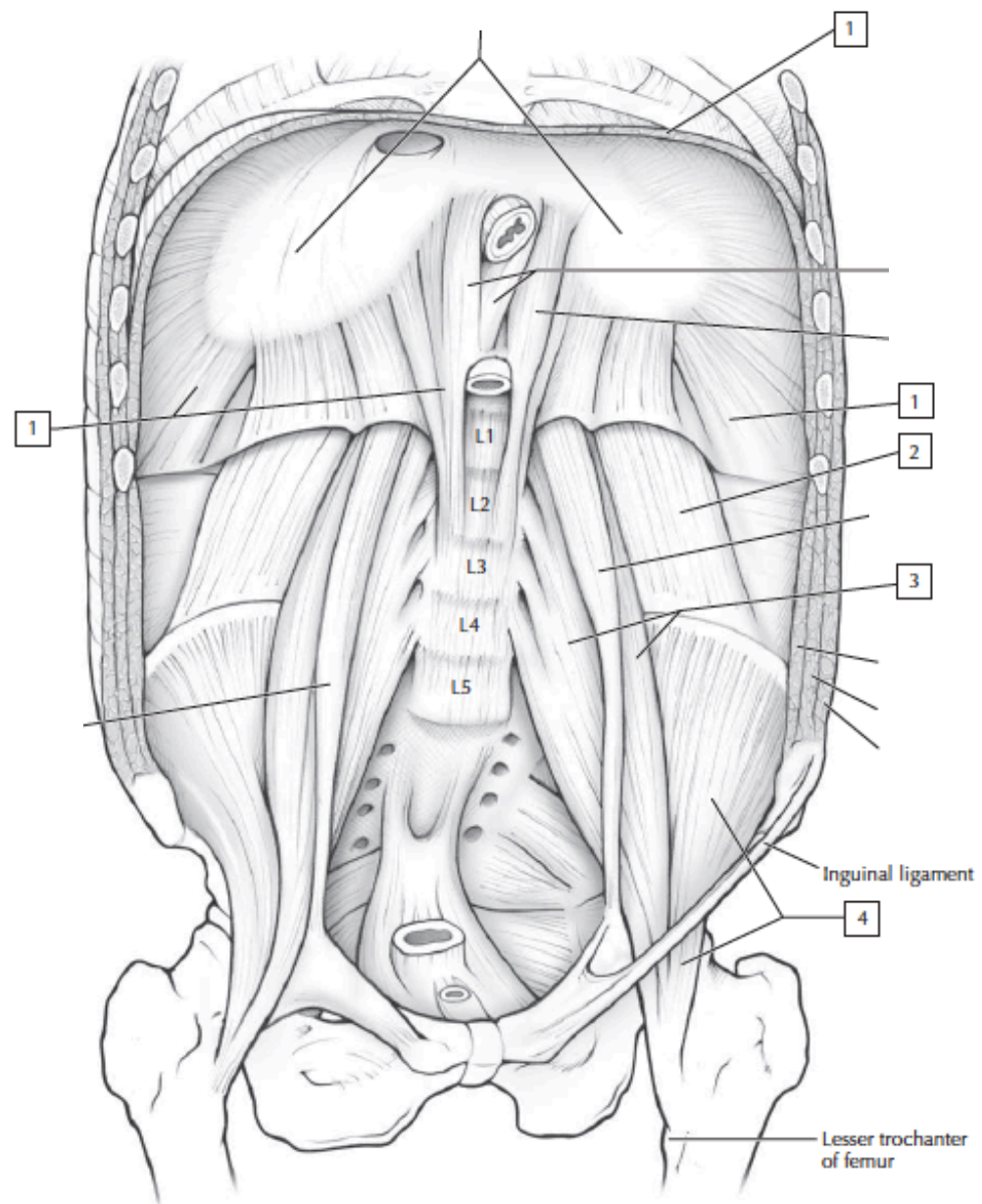

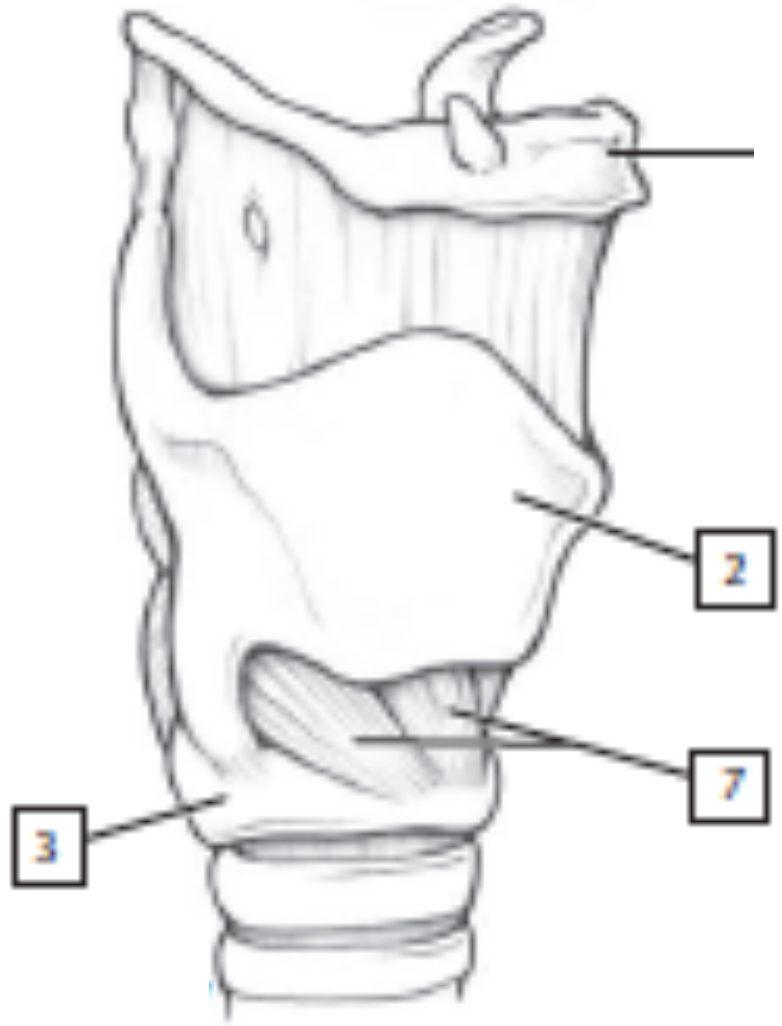

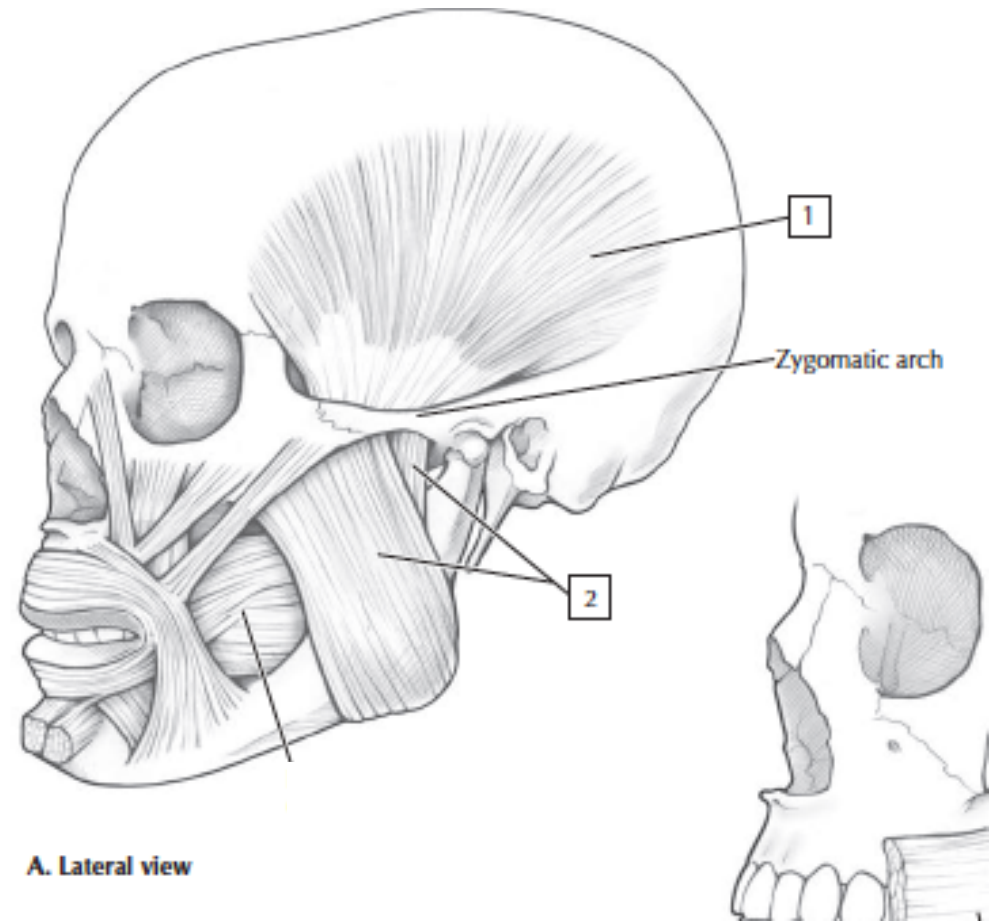

A. Lateral view





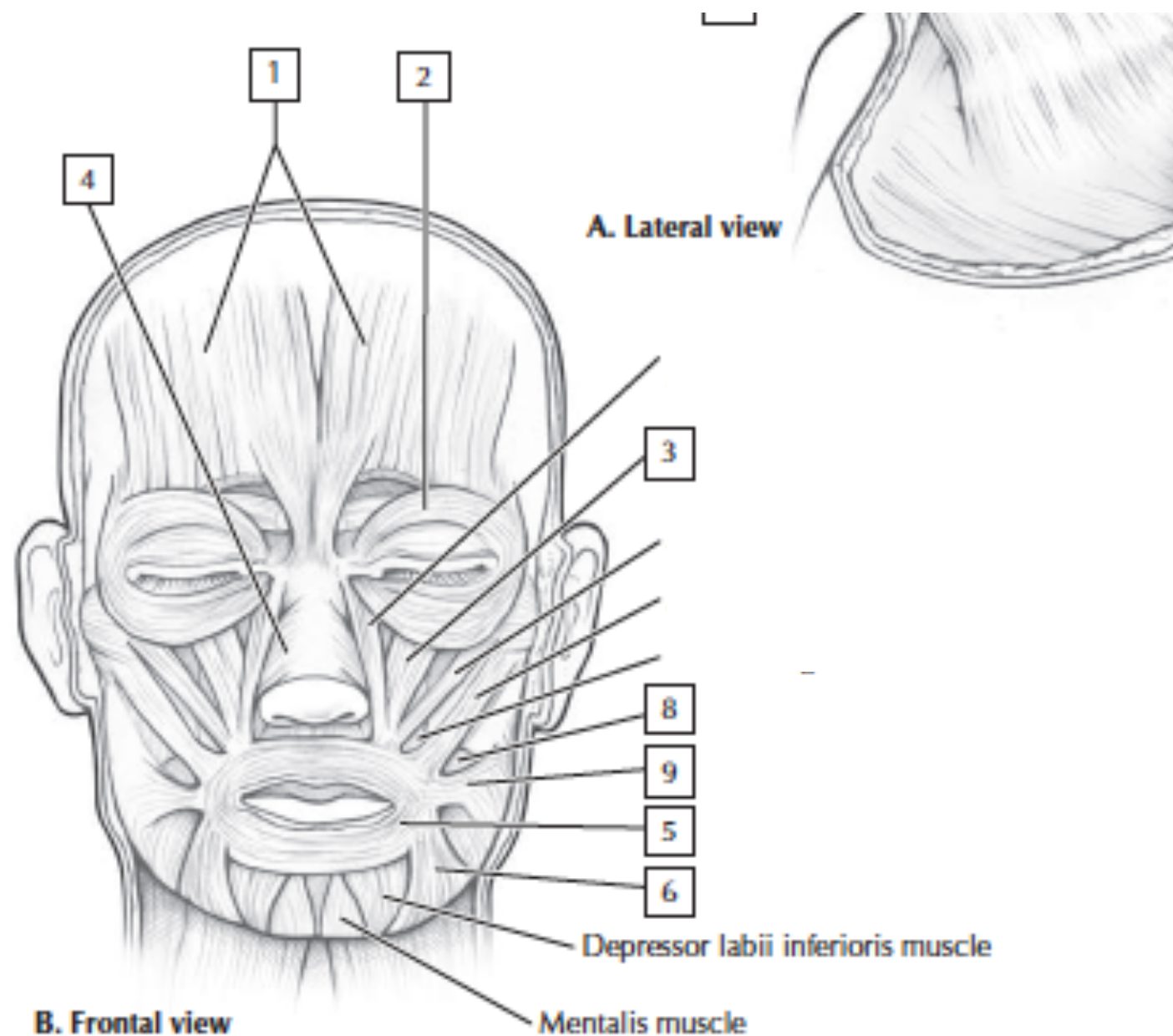

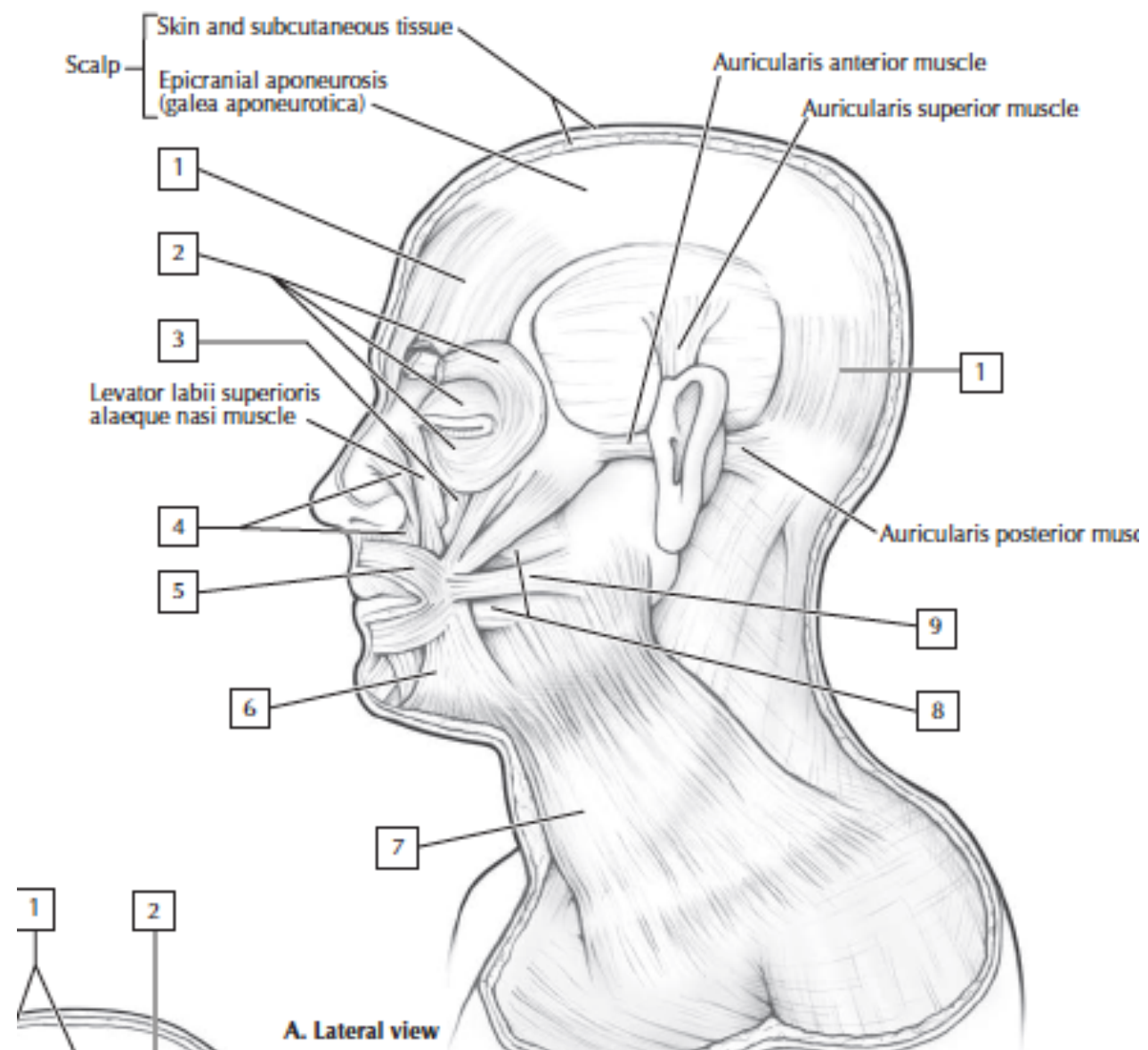

Músculos de la caja torácica



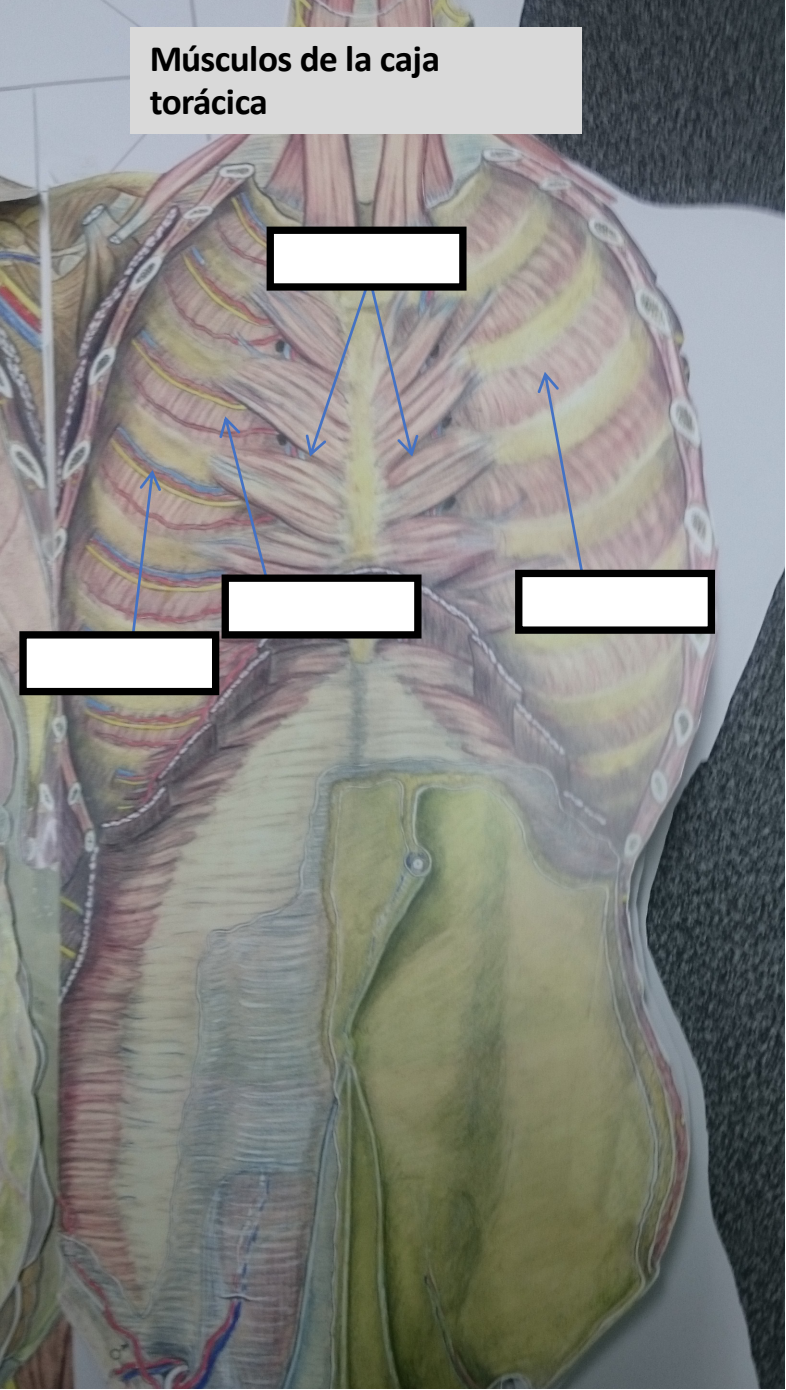

Músculos de la pared anterolateral del abdomen



Músculos de la pared anterolateral del abdomen



Músculos de la pared anterolateral del abdomen



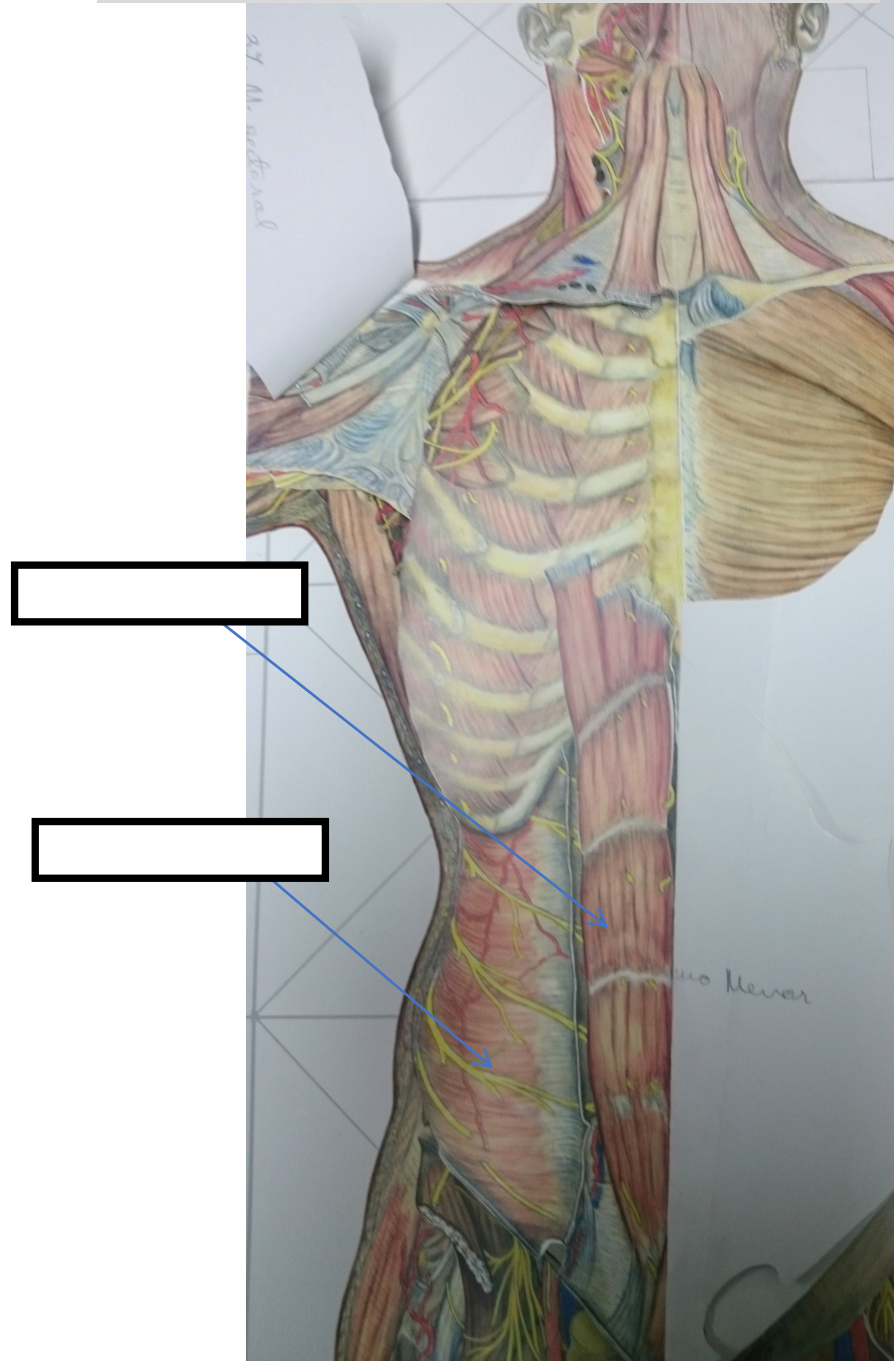

Músculos de la caja torácica

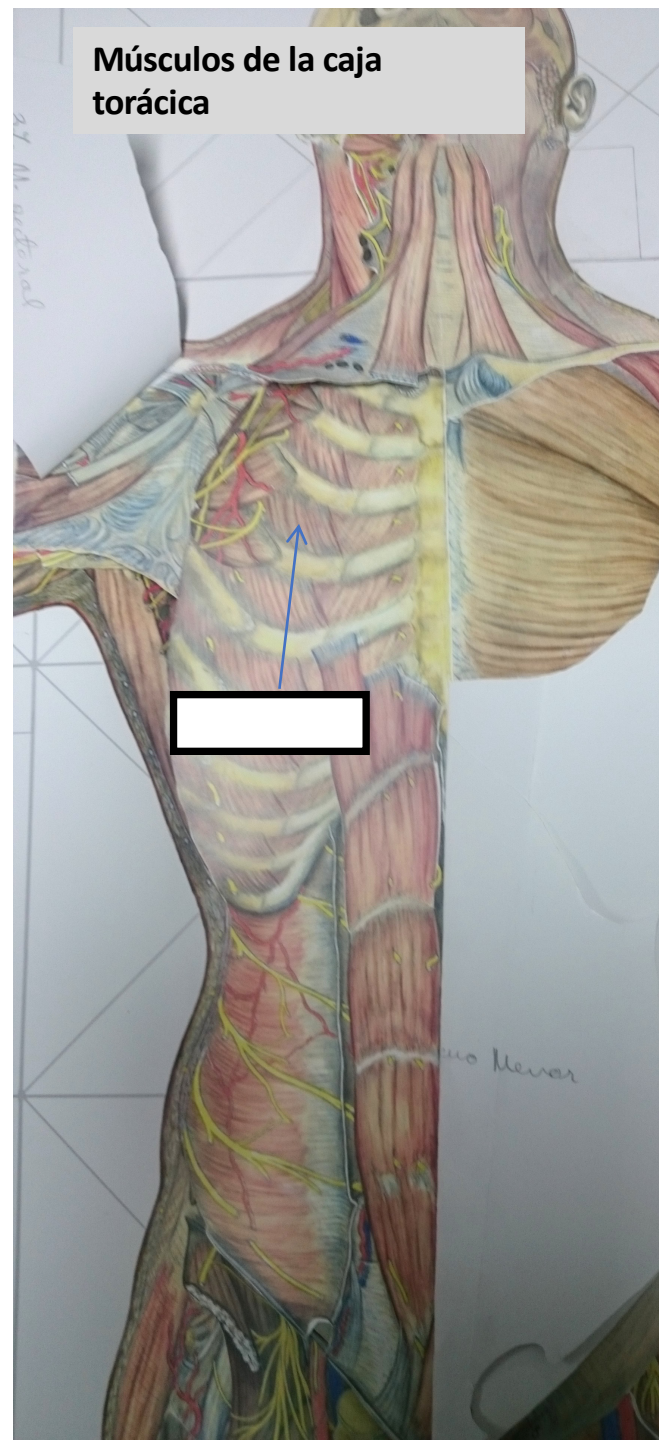

Músculos de la pared posterior del abdomen



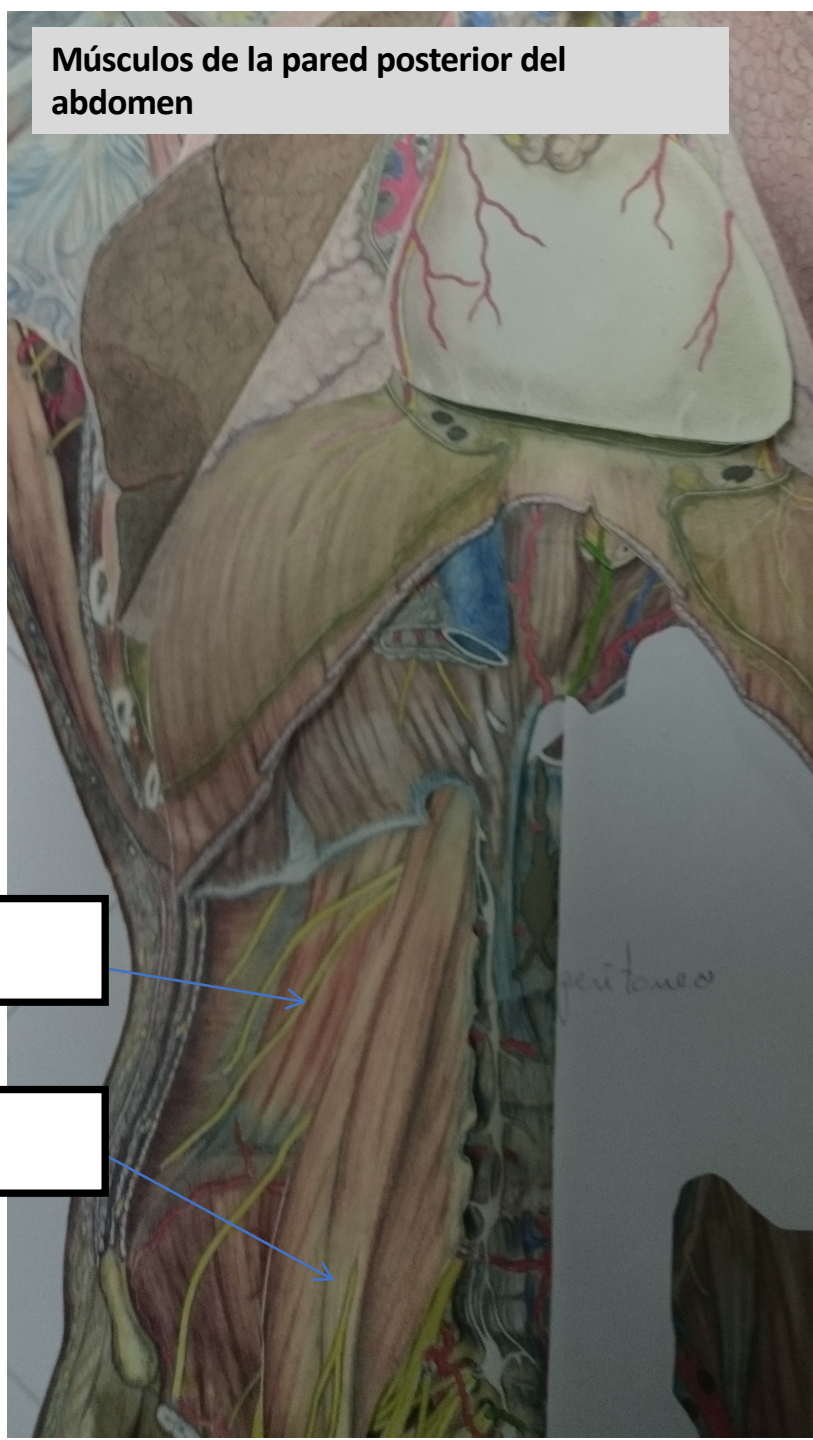

A

B





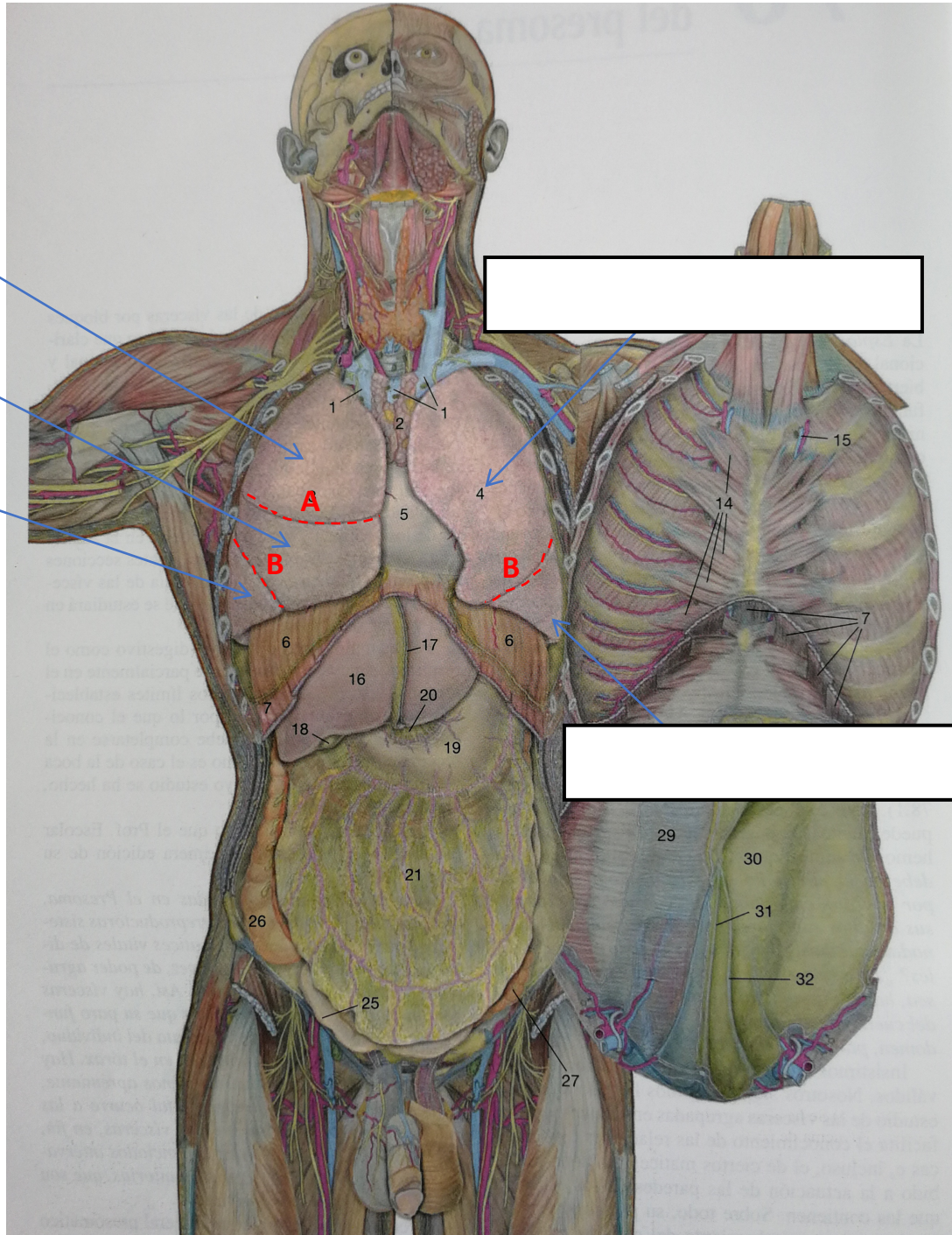

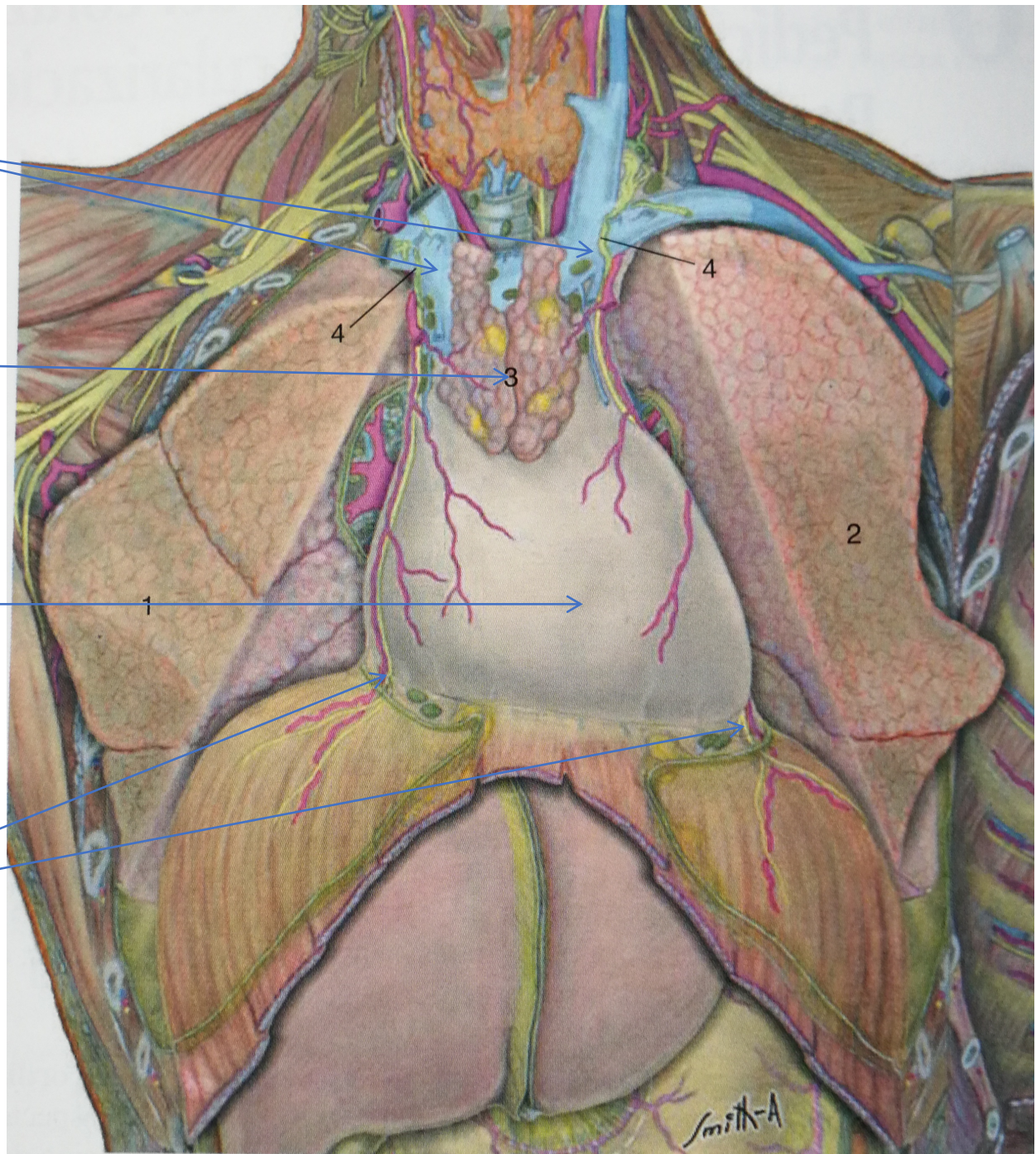

A

B

C

D

E

F



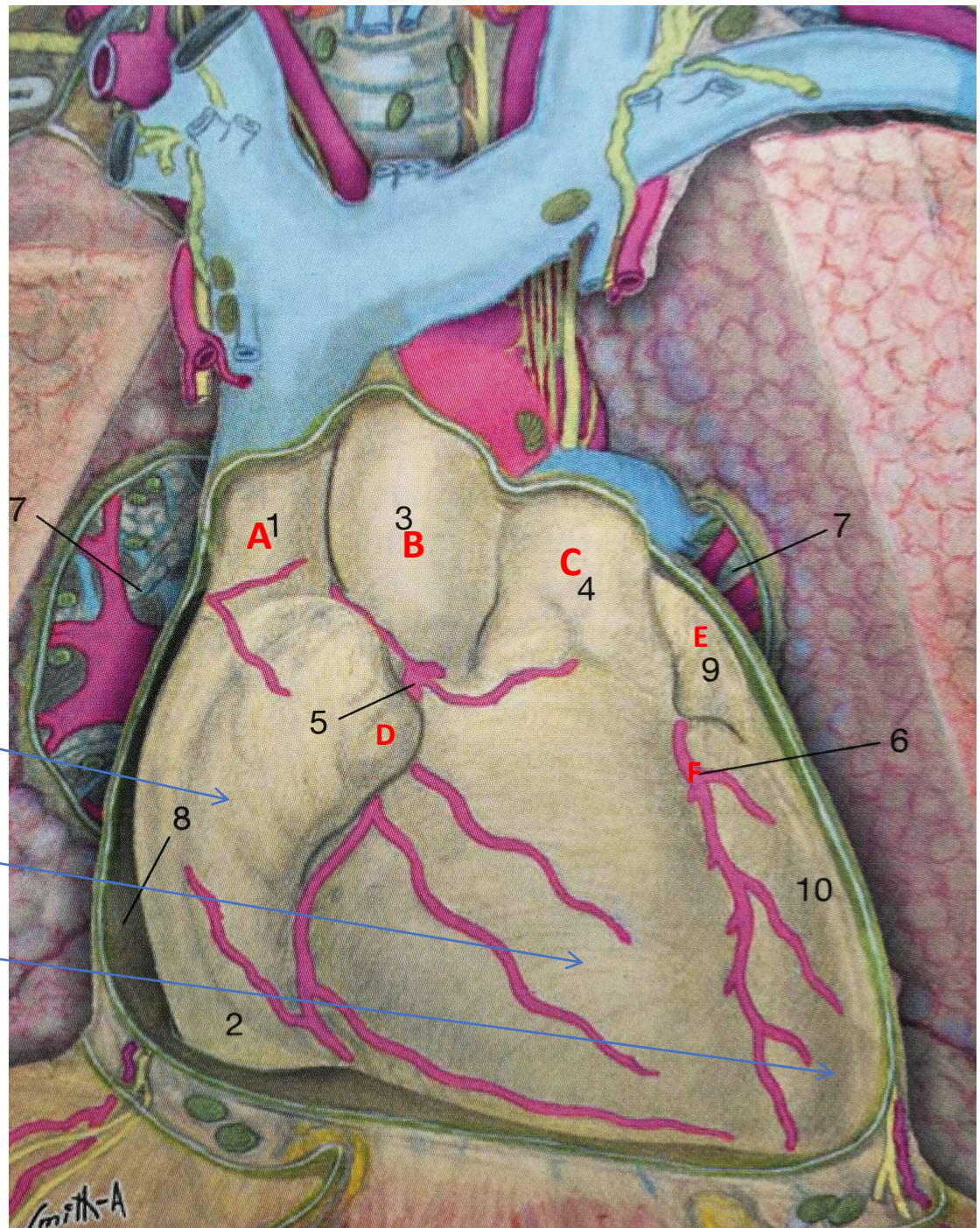

A

B

C

D

E



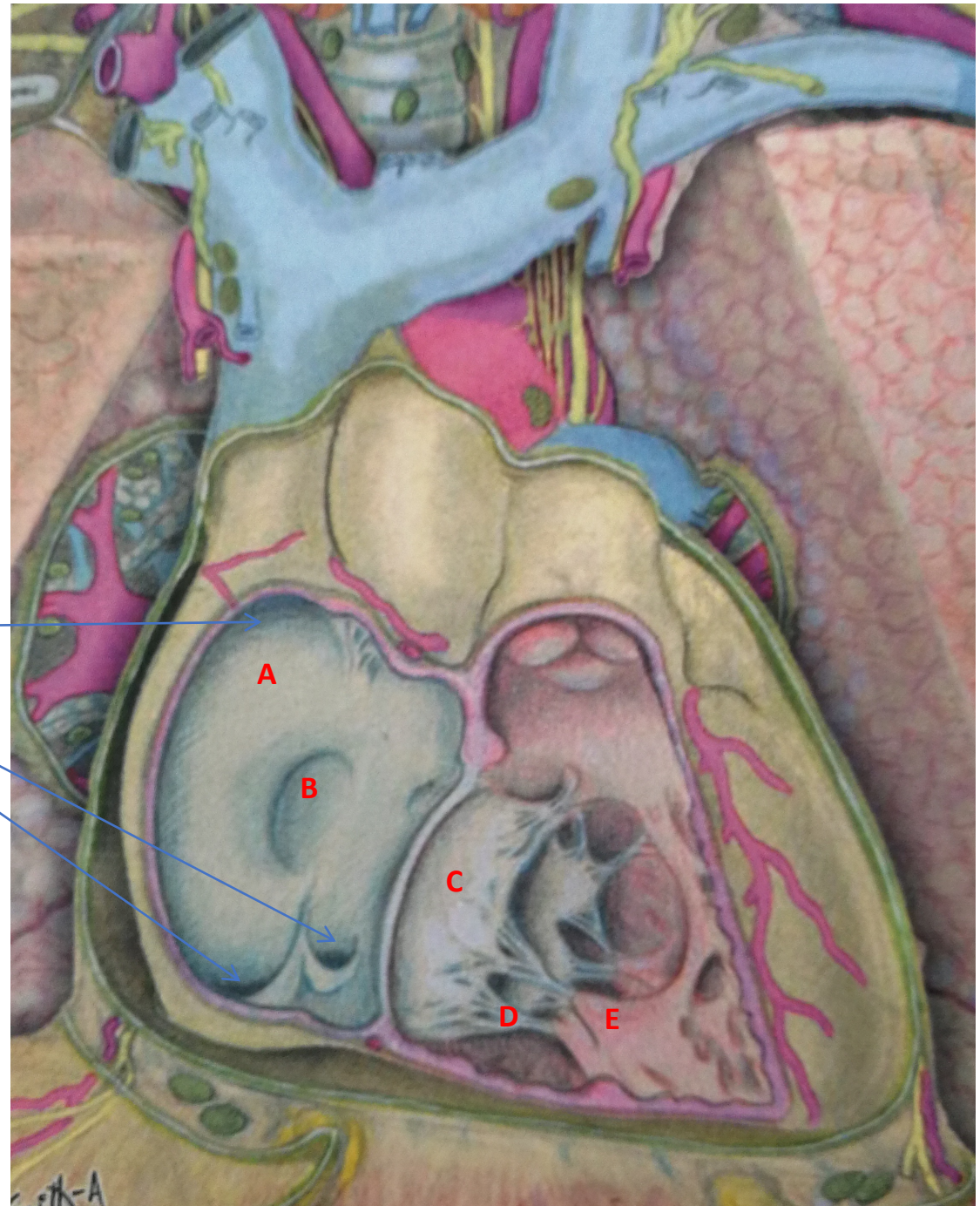

A
B
C
D
E



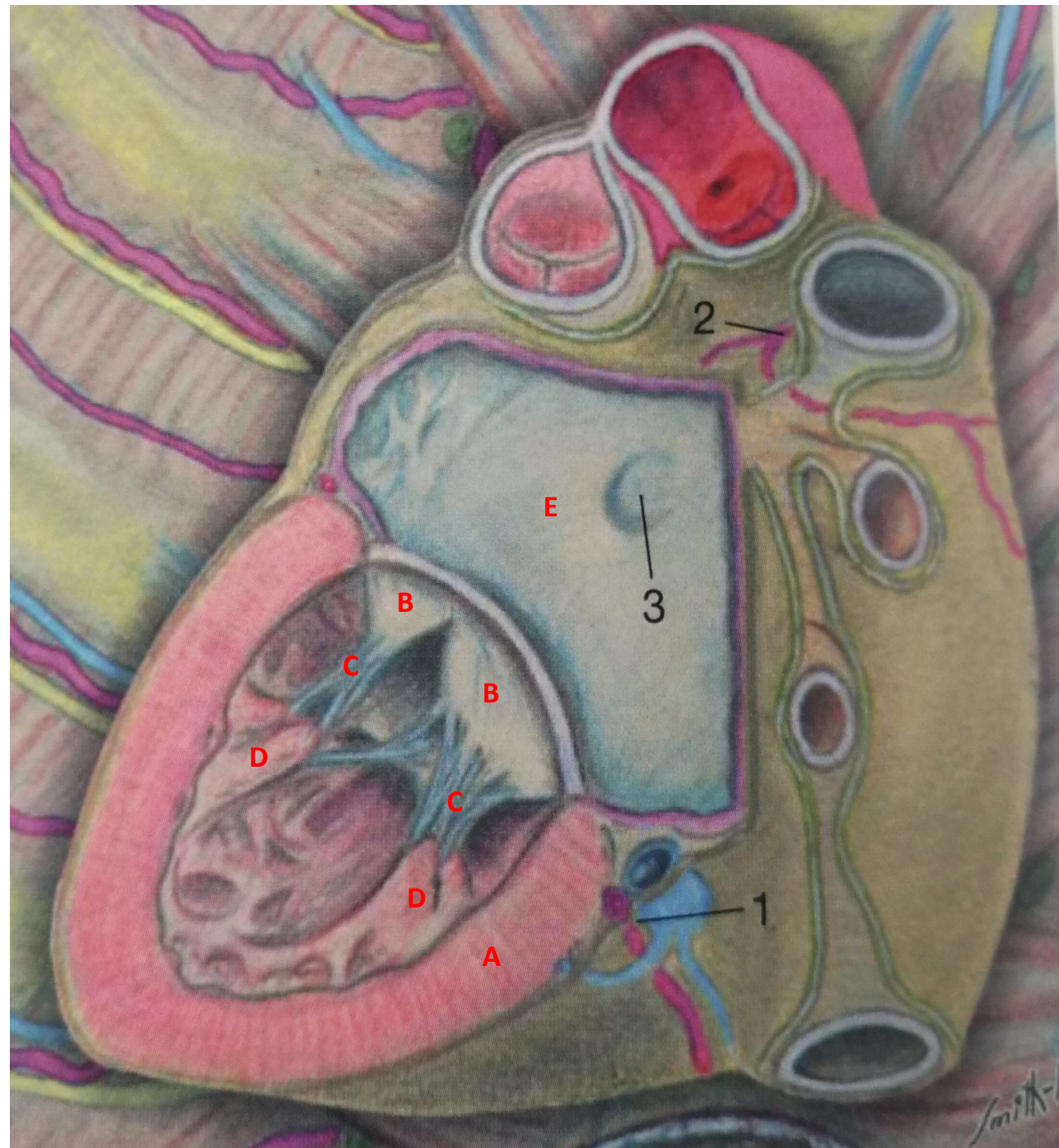

A

B

C

D

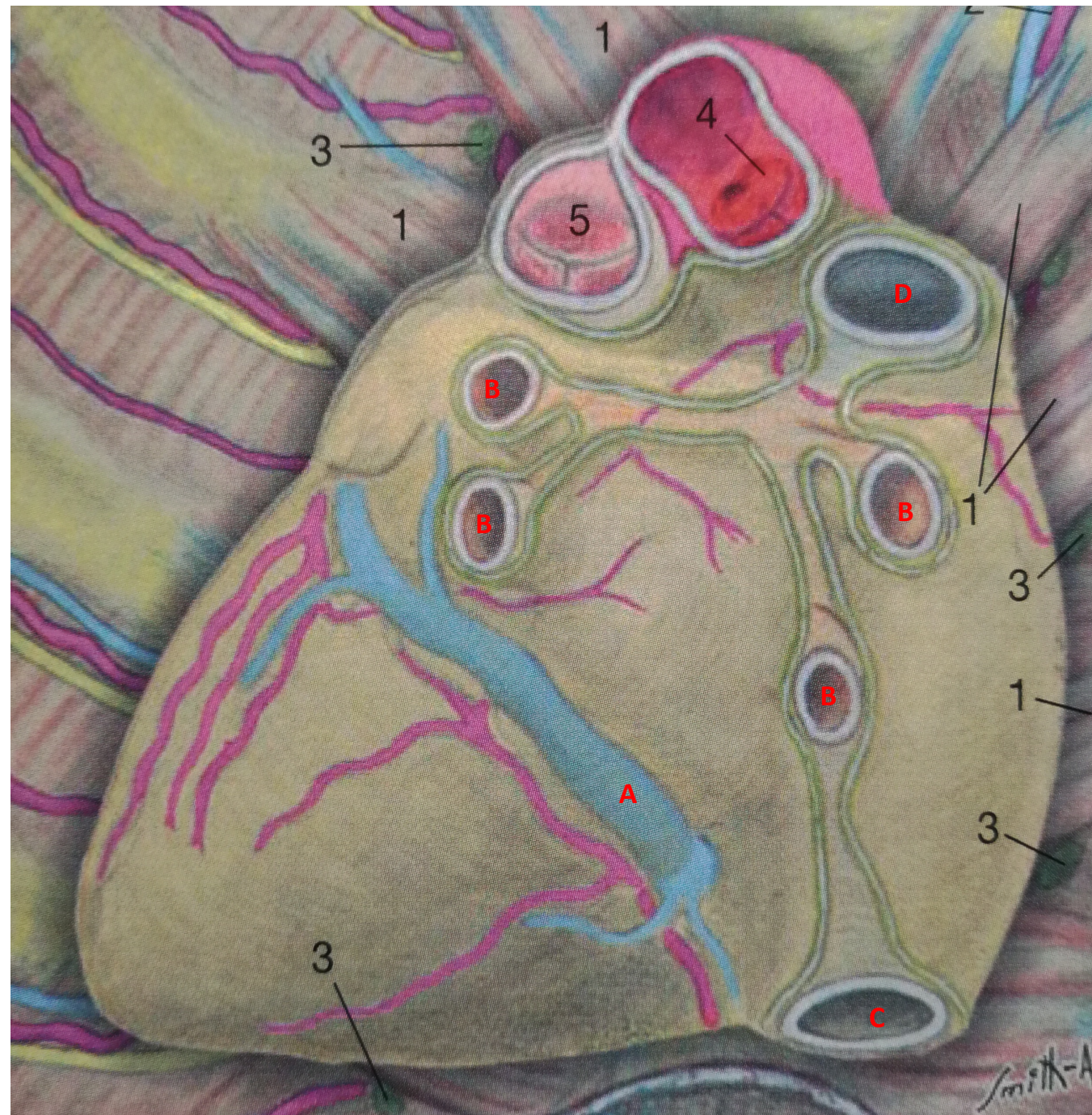

A
B
C
D



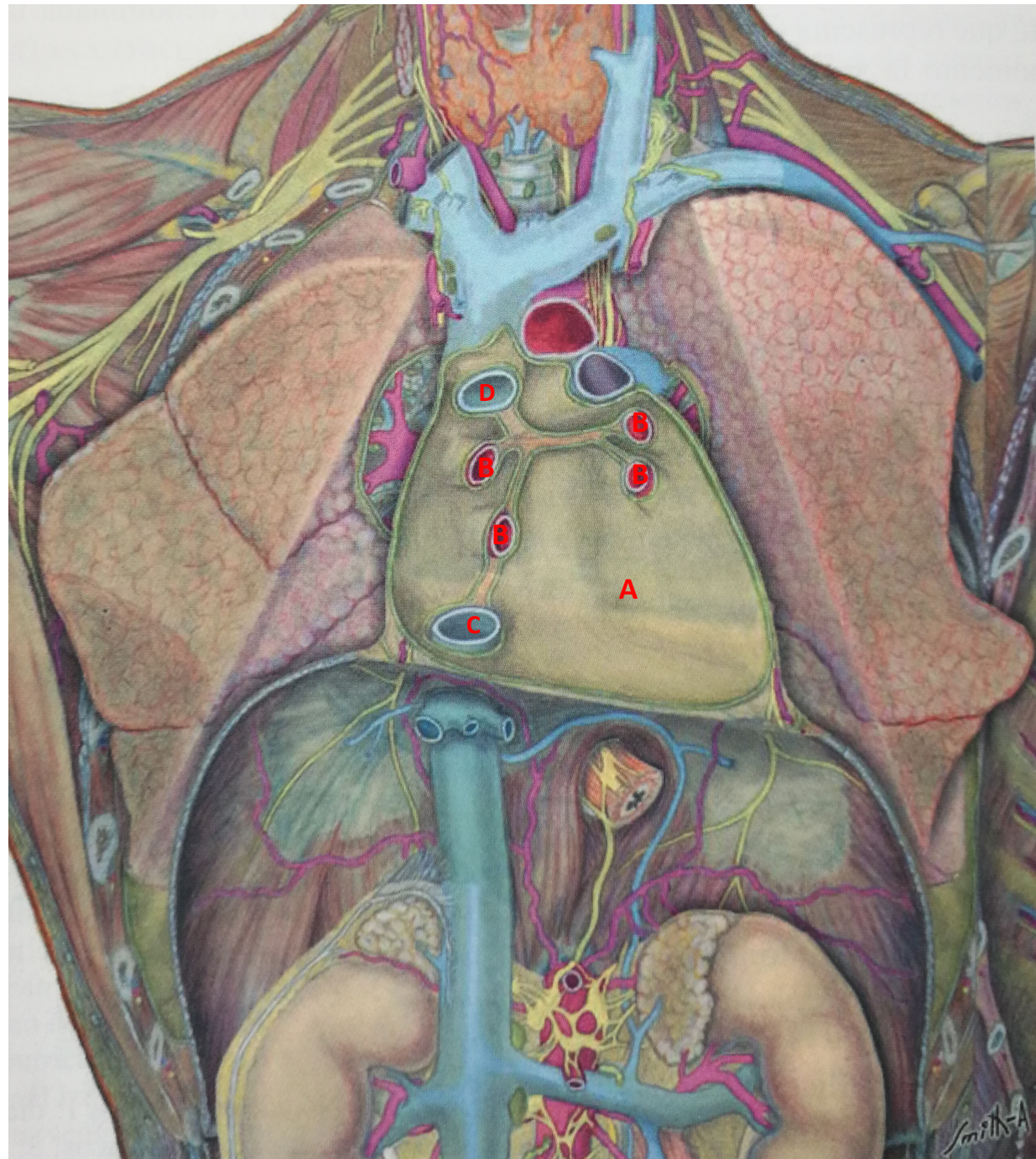

A
B
C
D
E
F
G
H
I
J





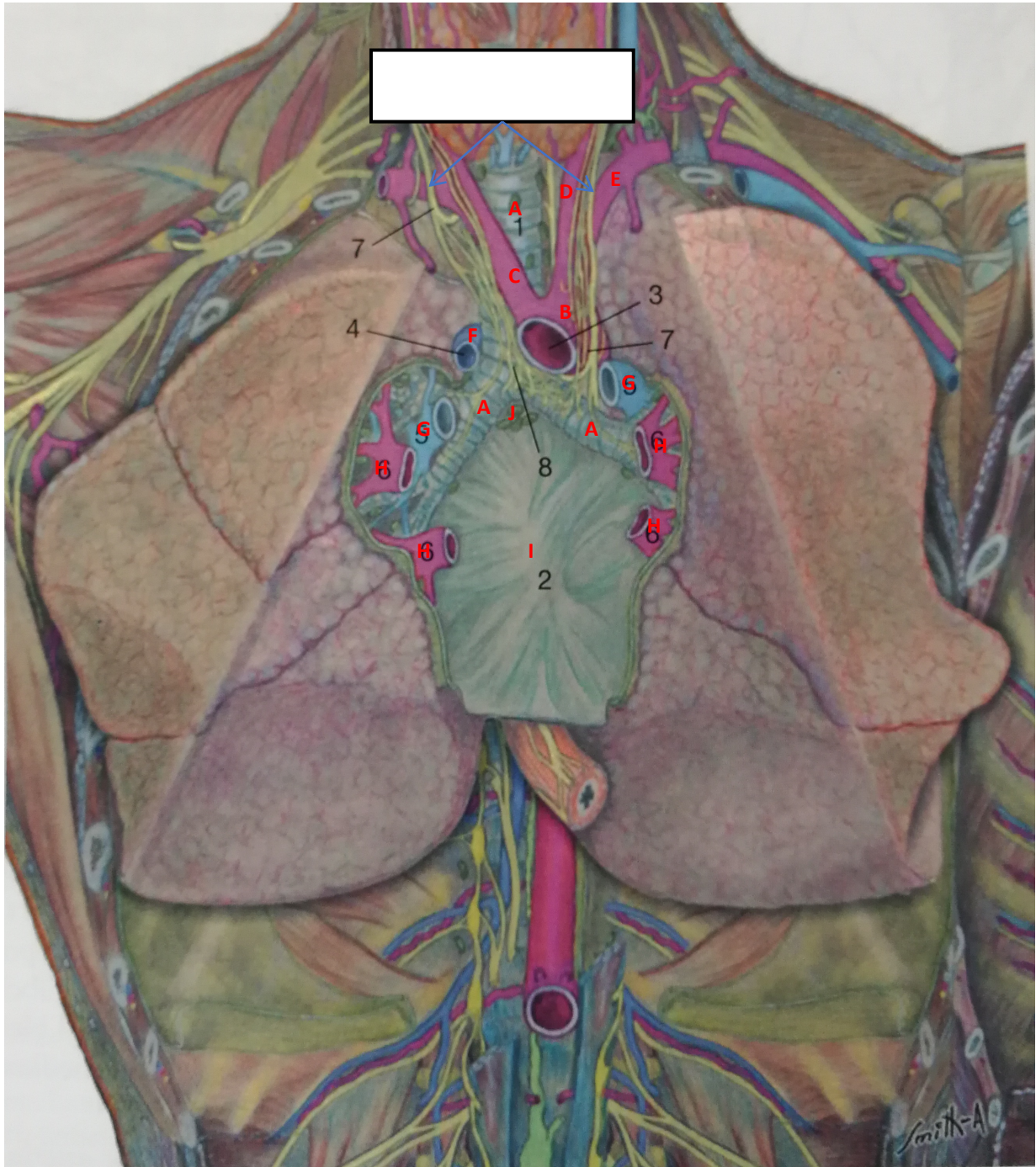

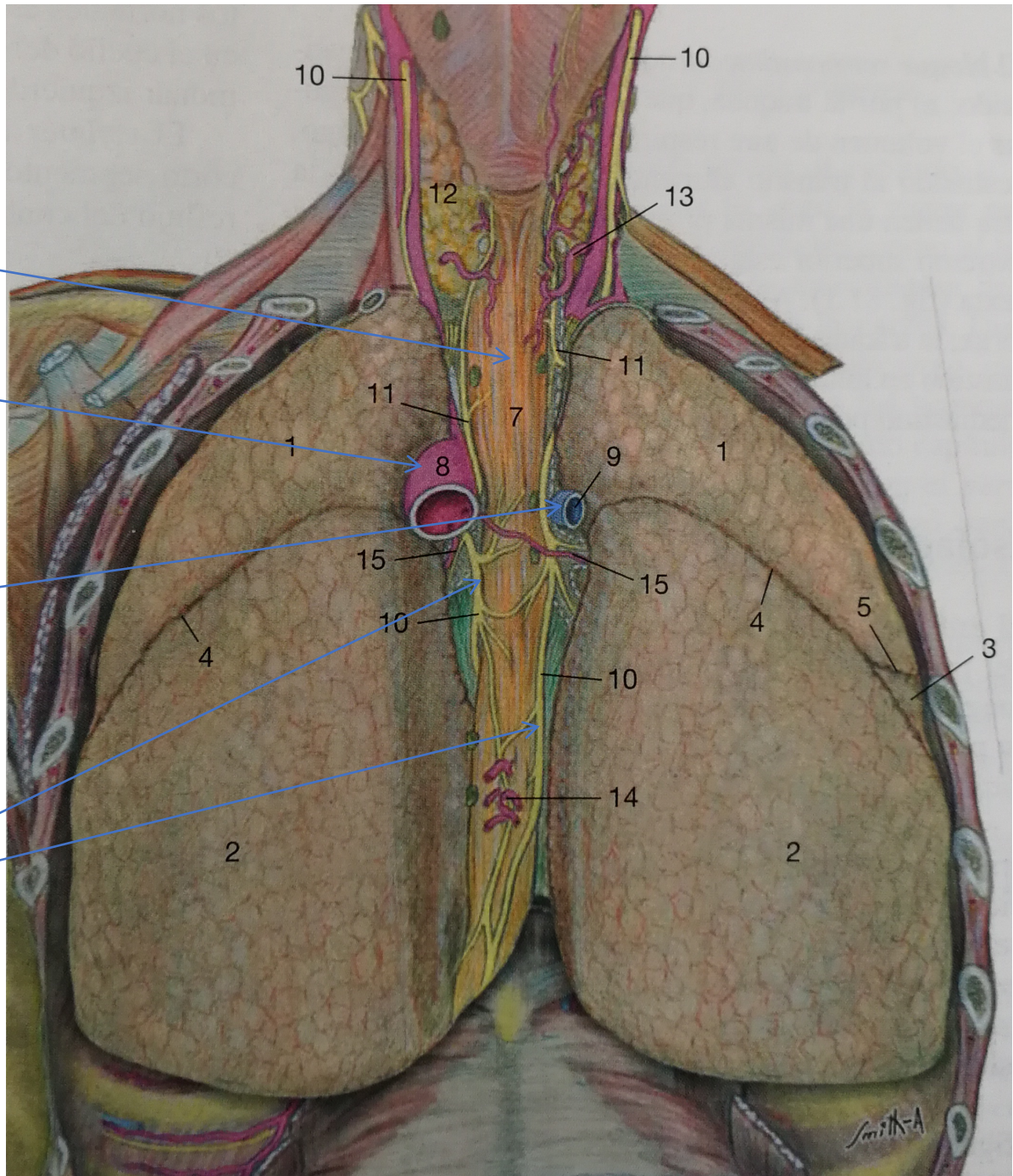

A
B
C
D
E

