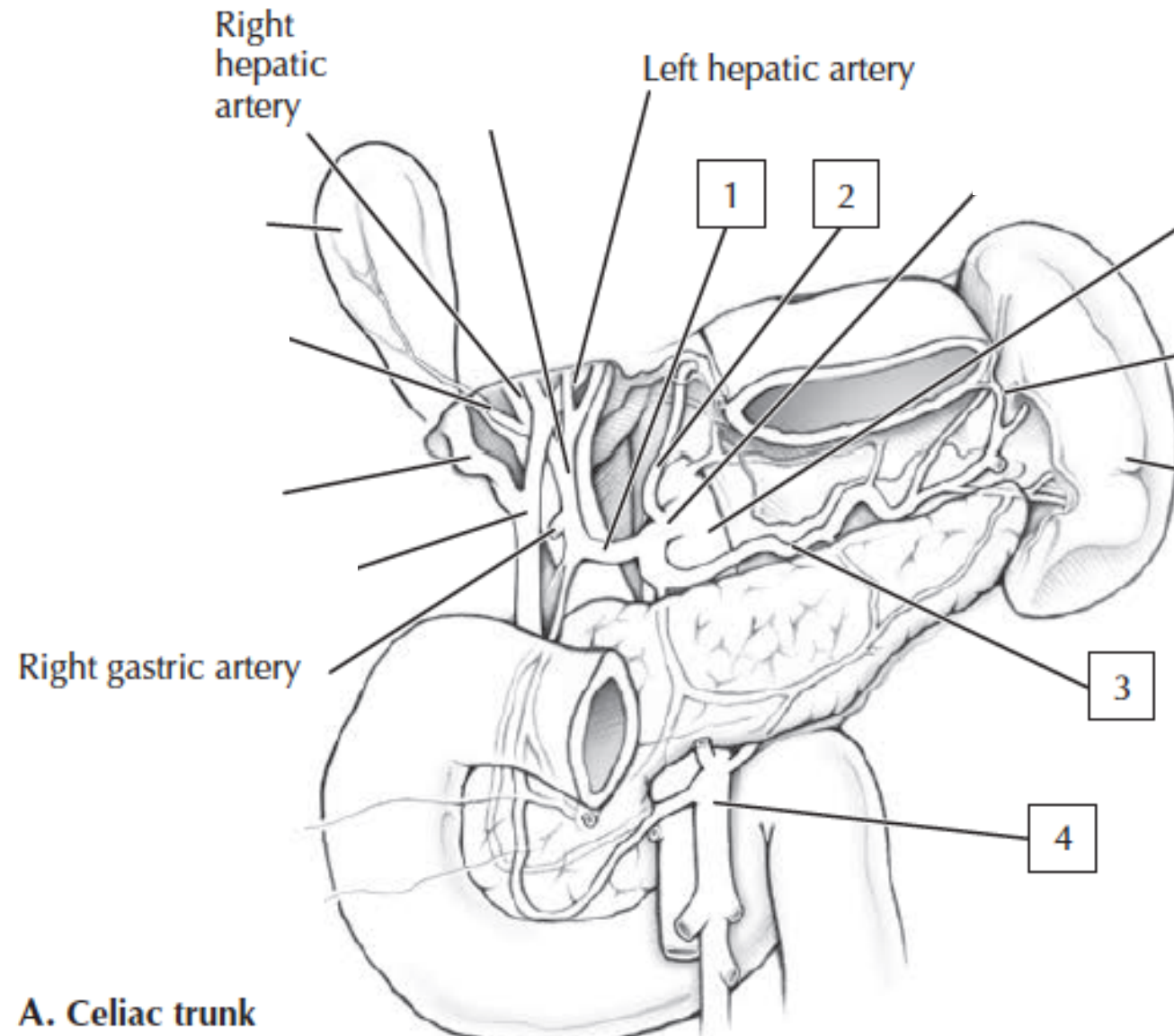
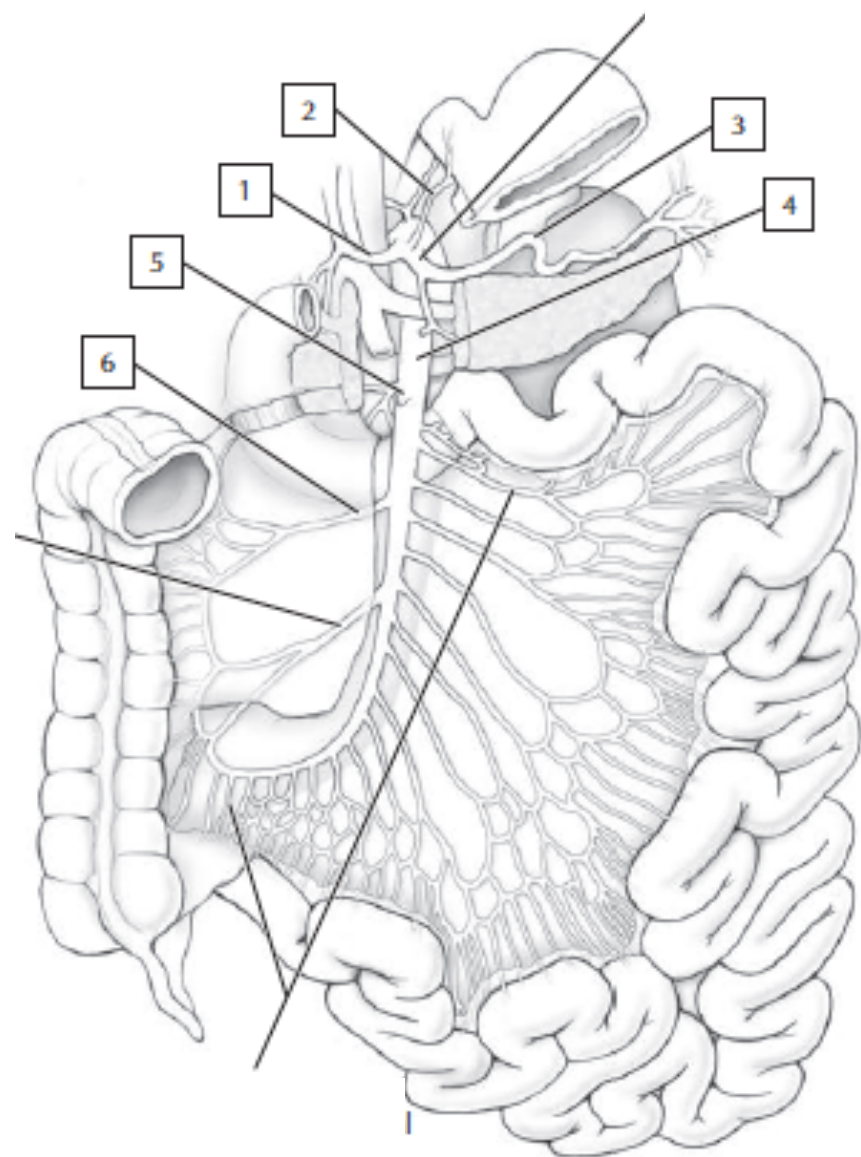
B. Superior mesenteric

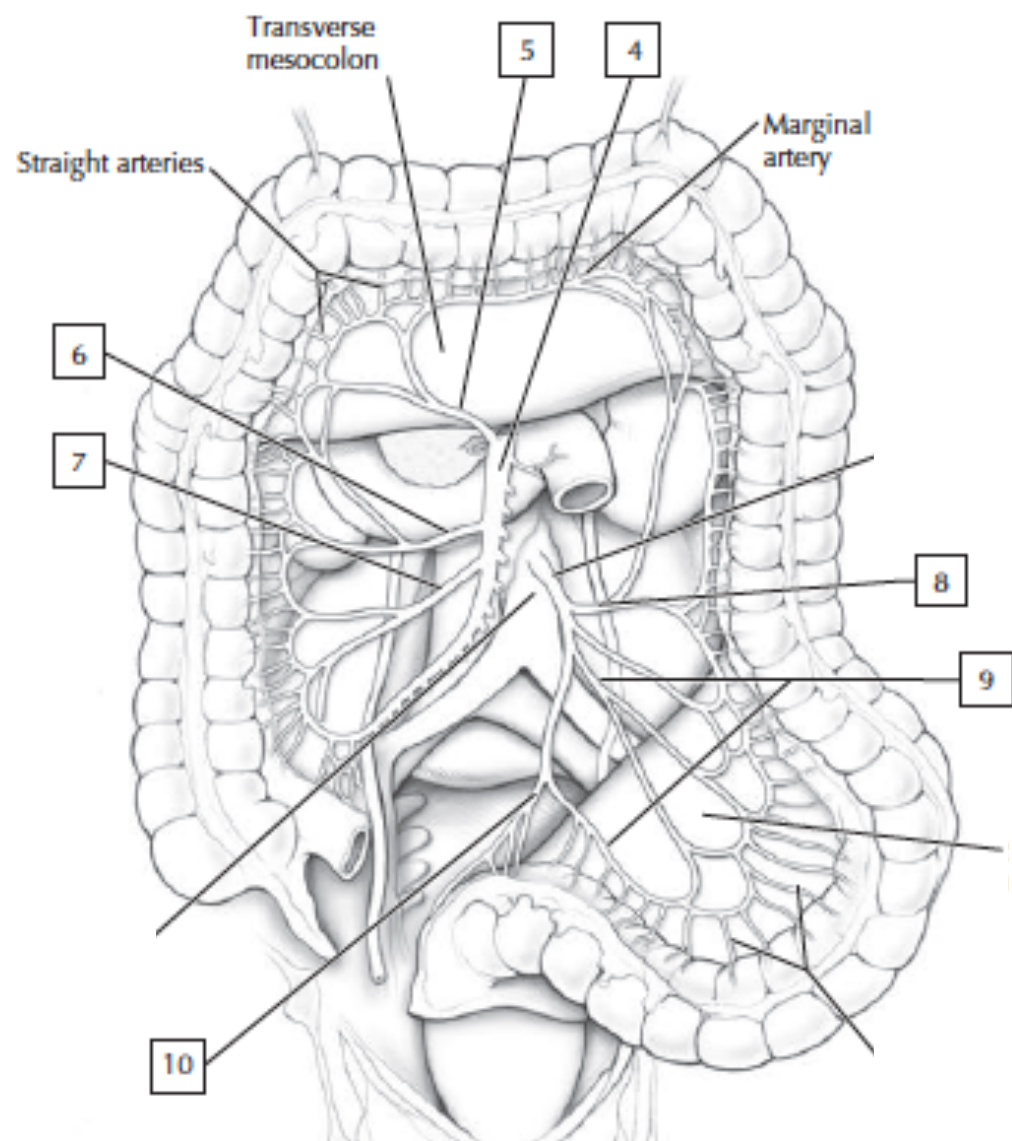

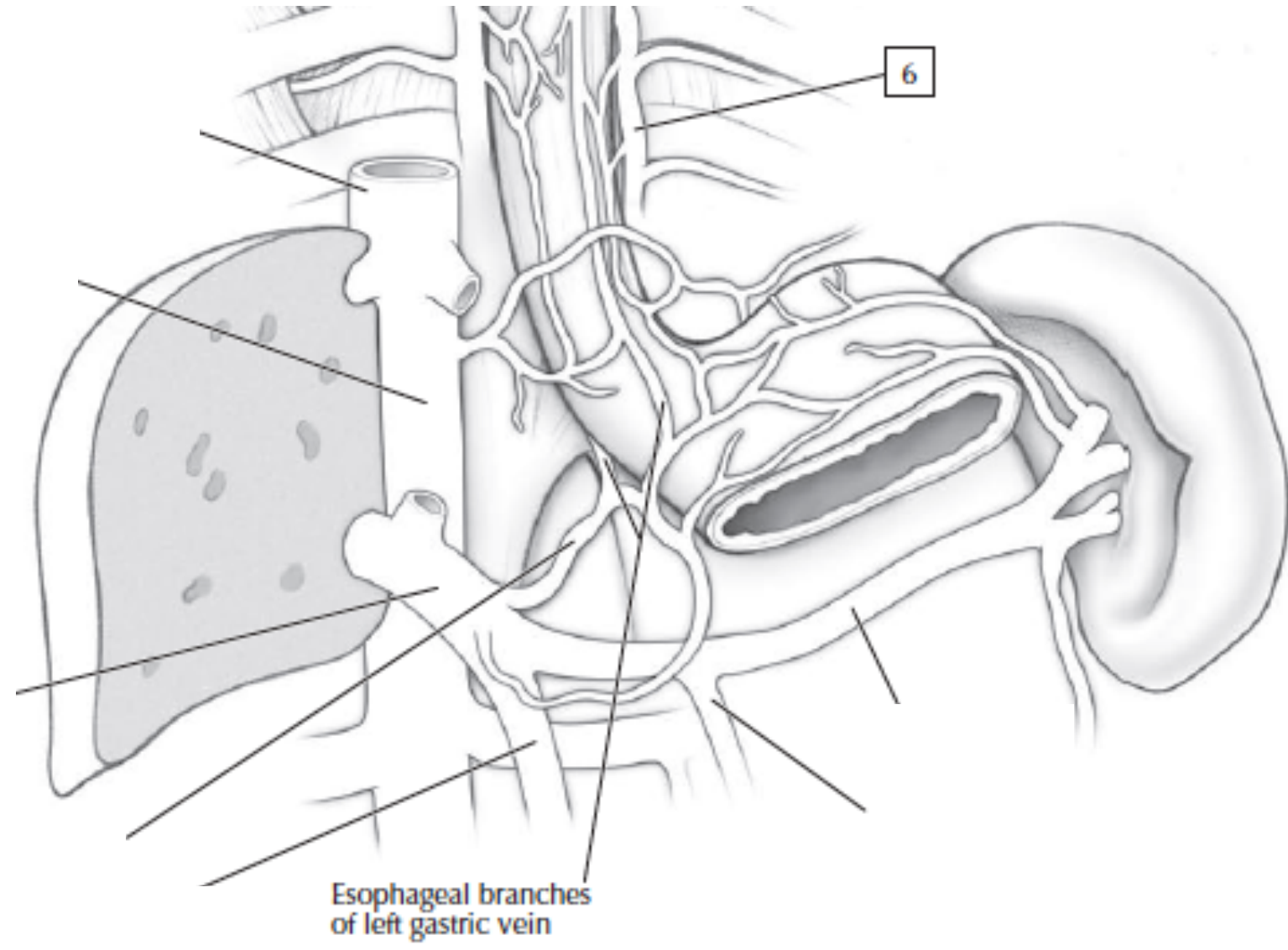

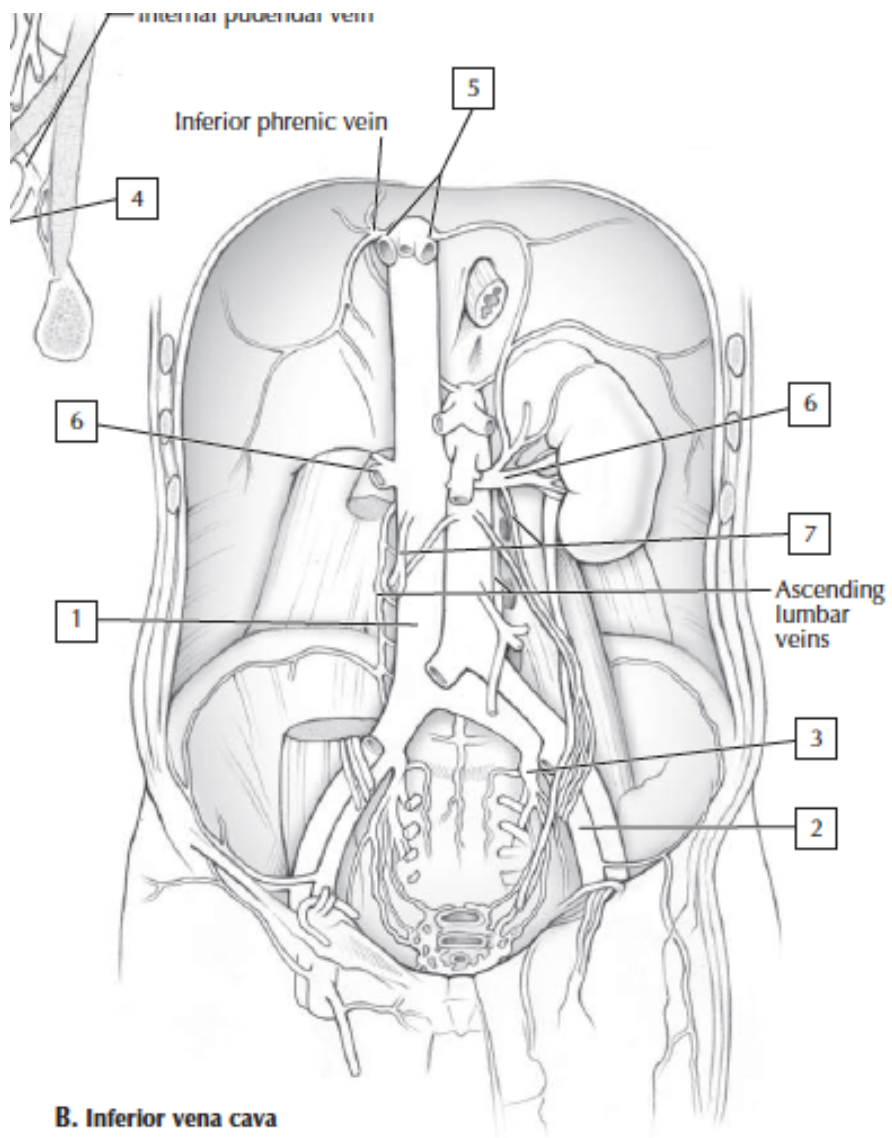

B. Inferior vena cava

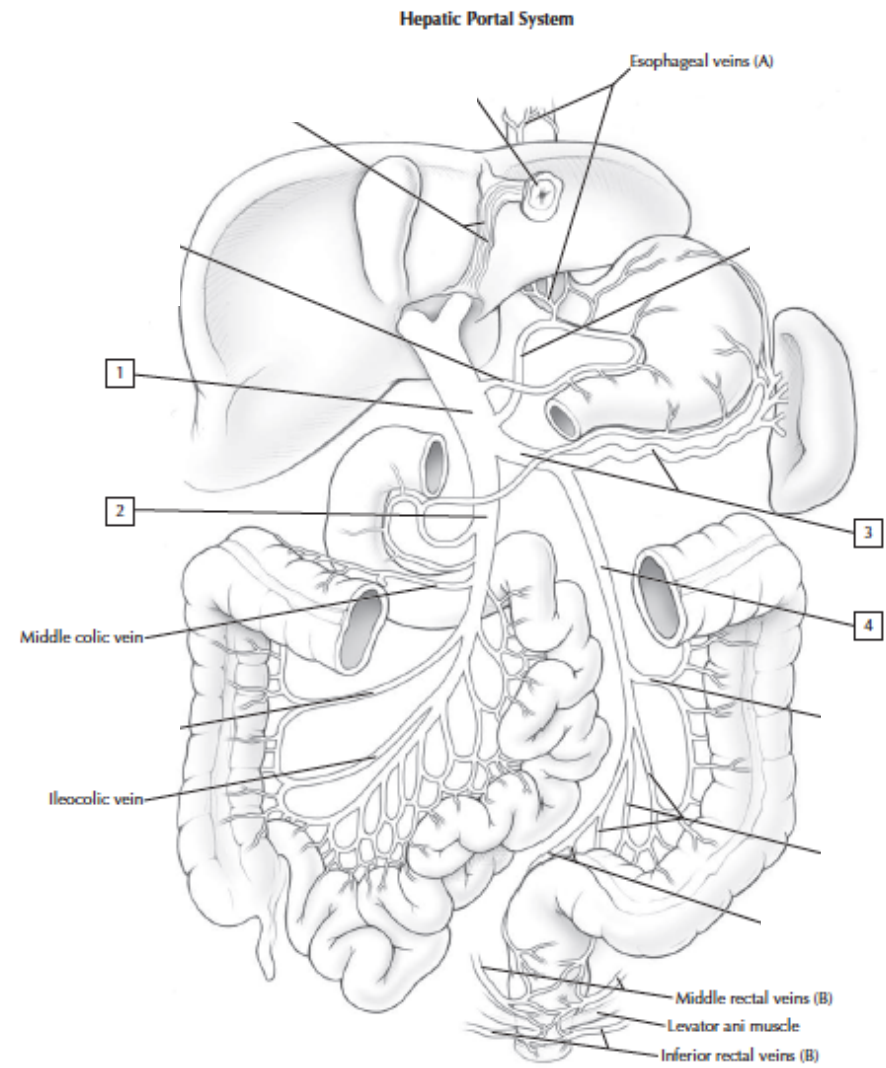

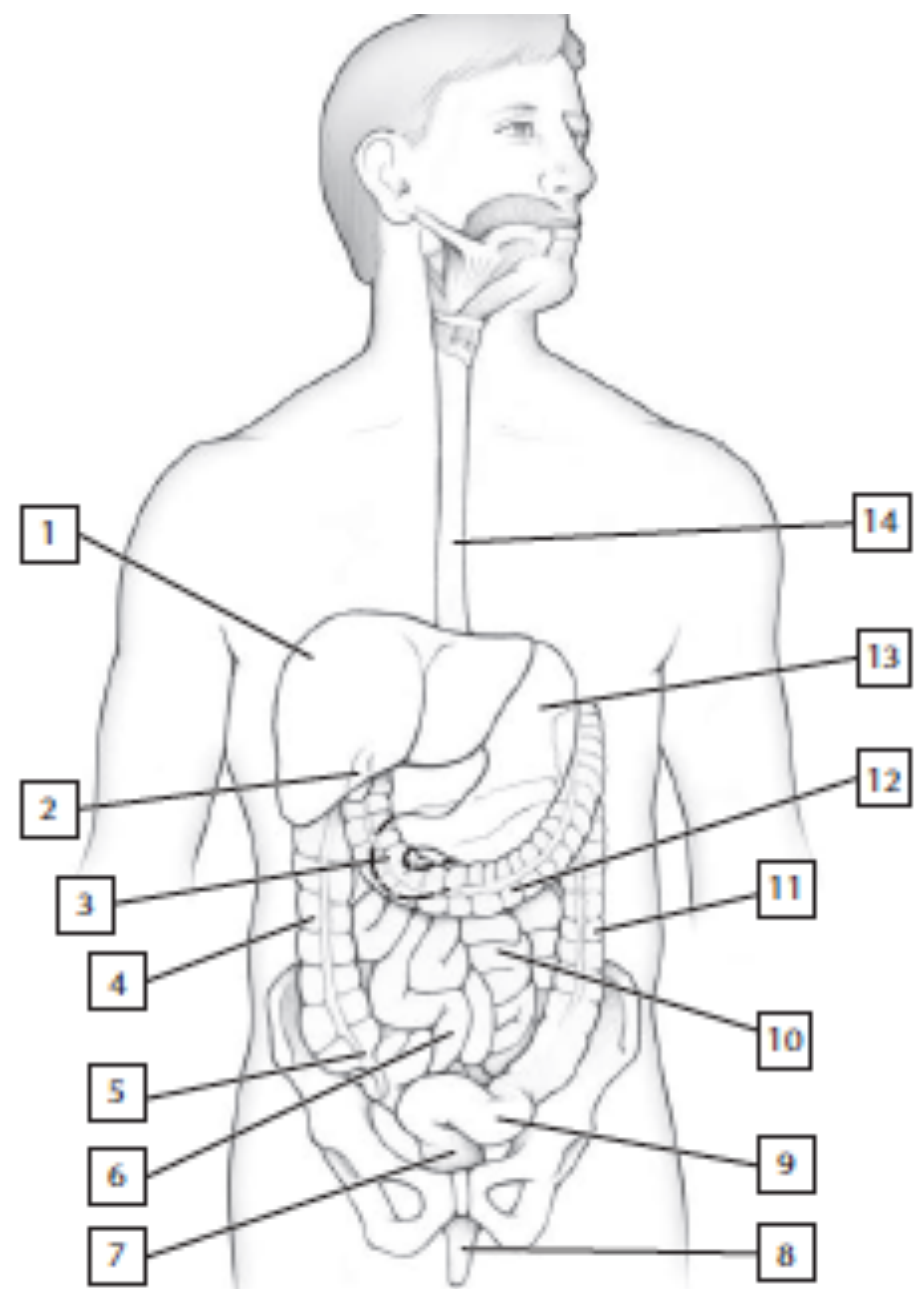

A. Organization of gastrointestinal system



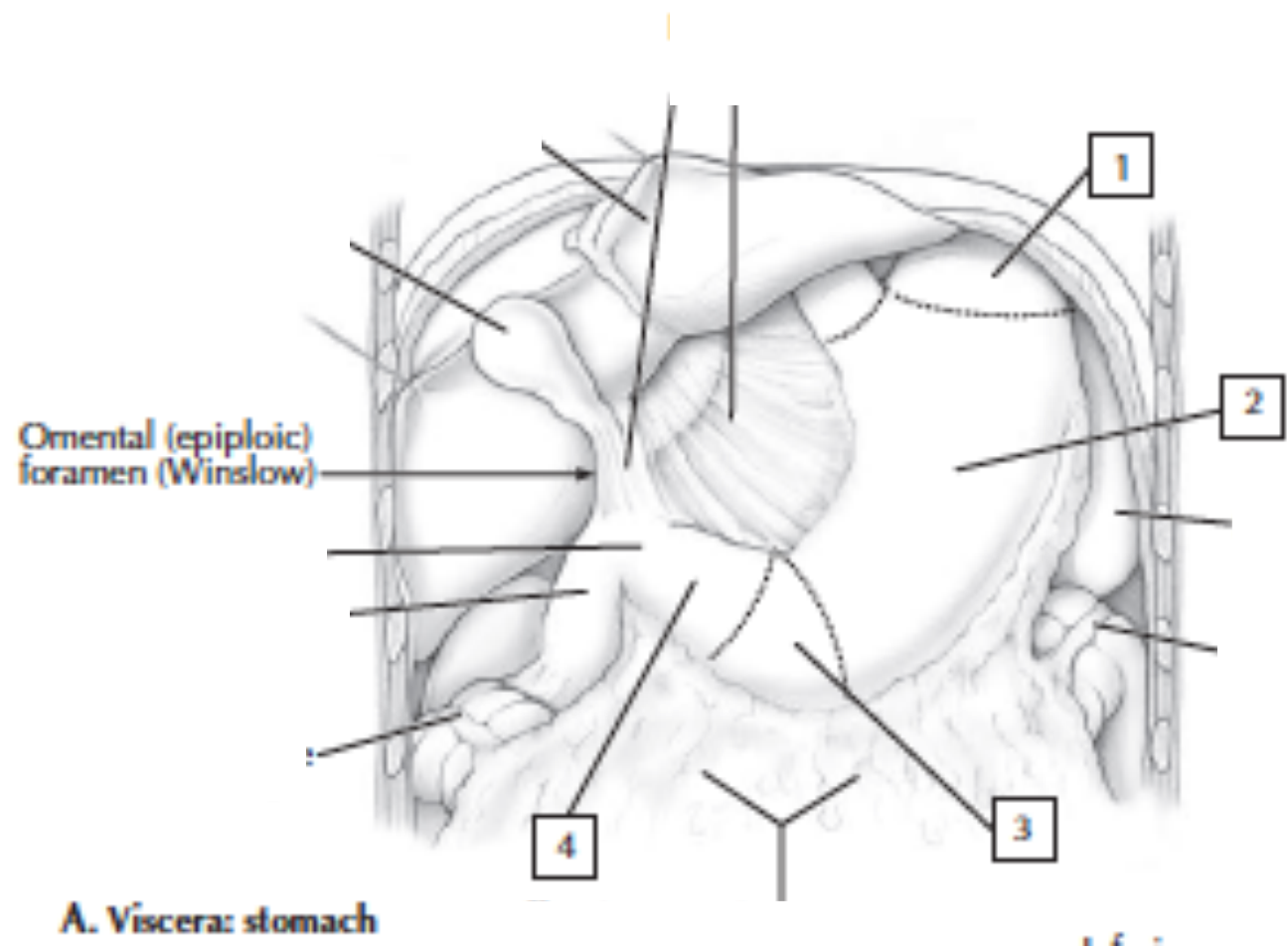

A. Viscera: stomach



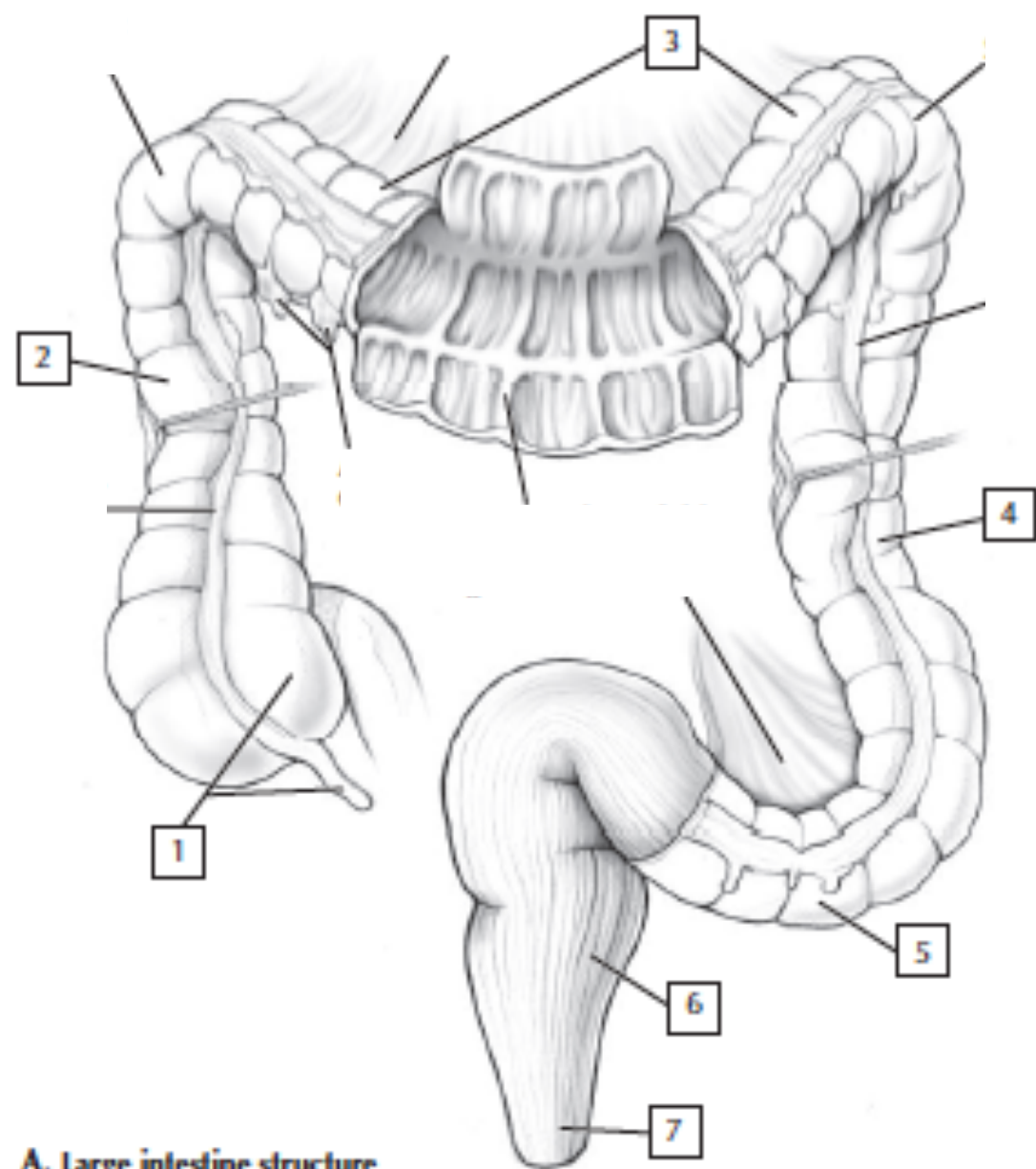

A. Large intestine structure



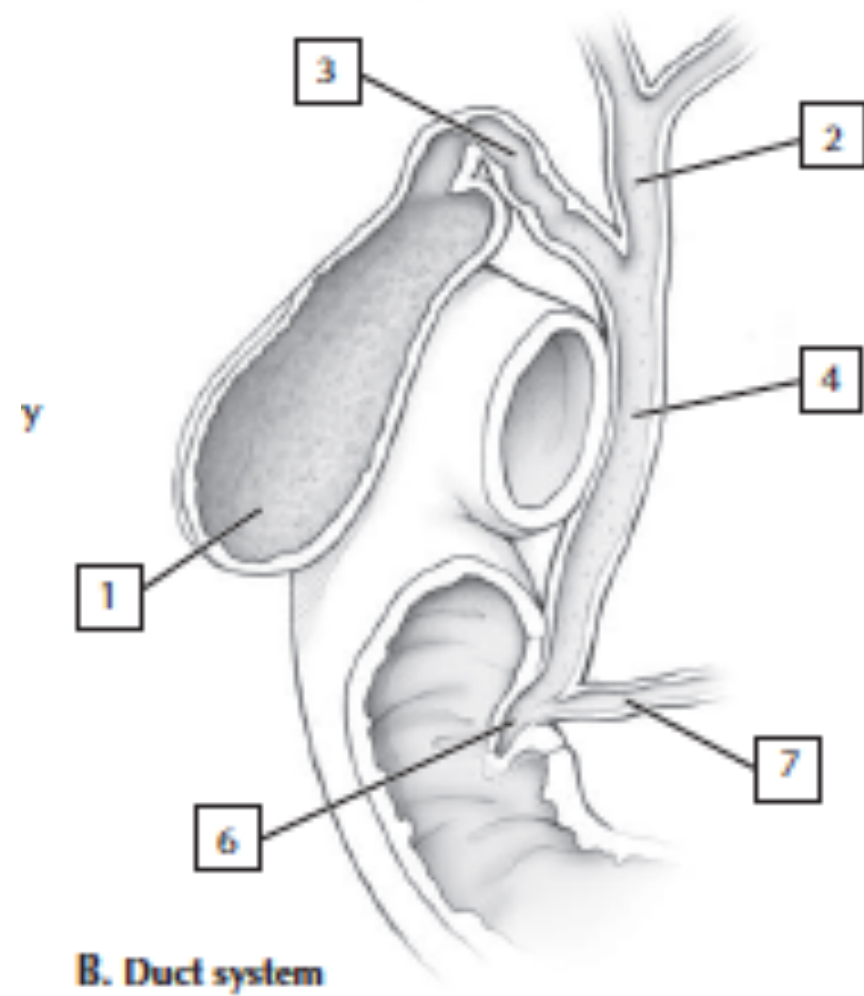

B. Duct system



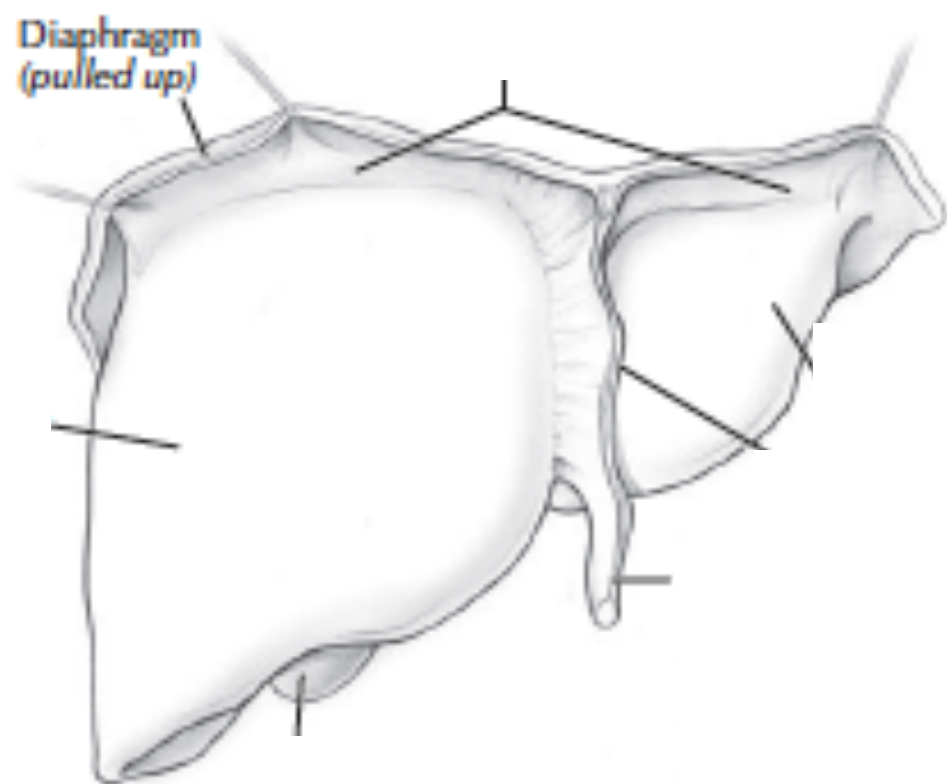

A. Liver: anterior view



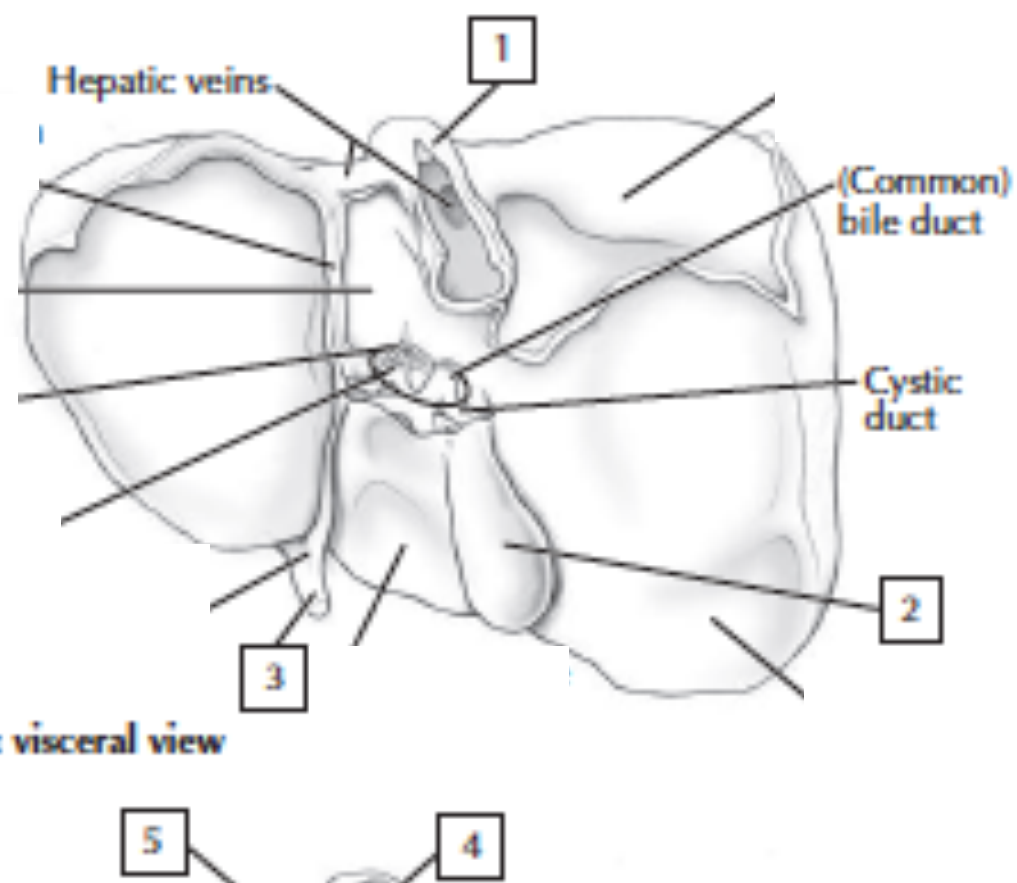

B. Liver: visceral view

