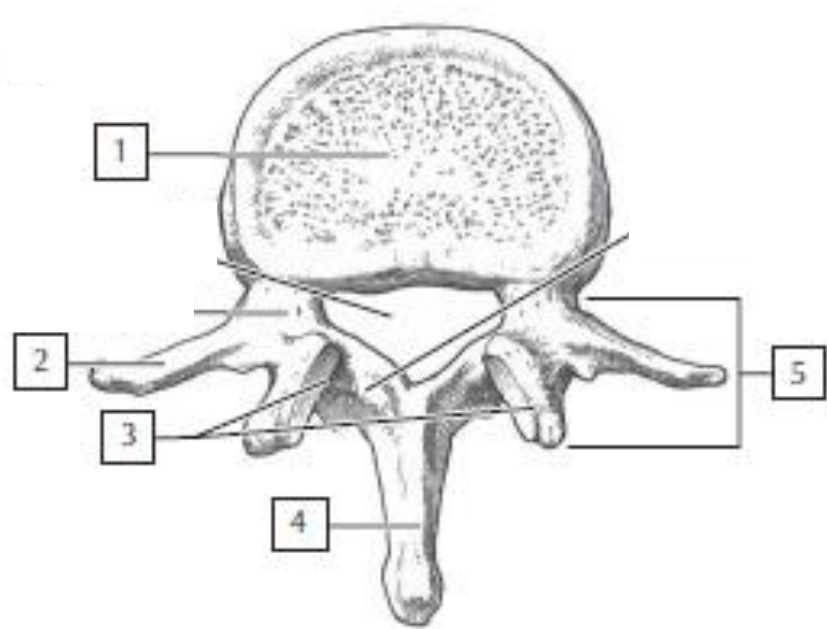
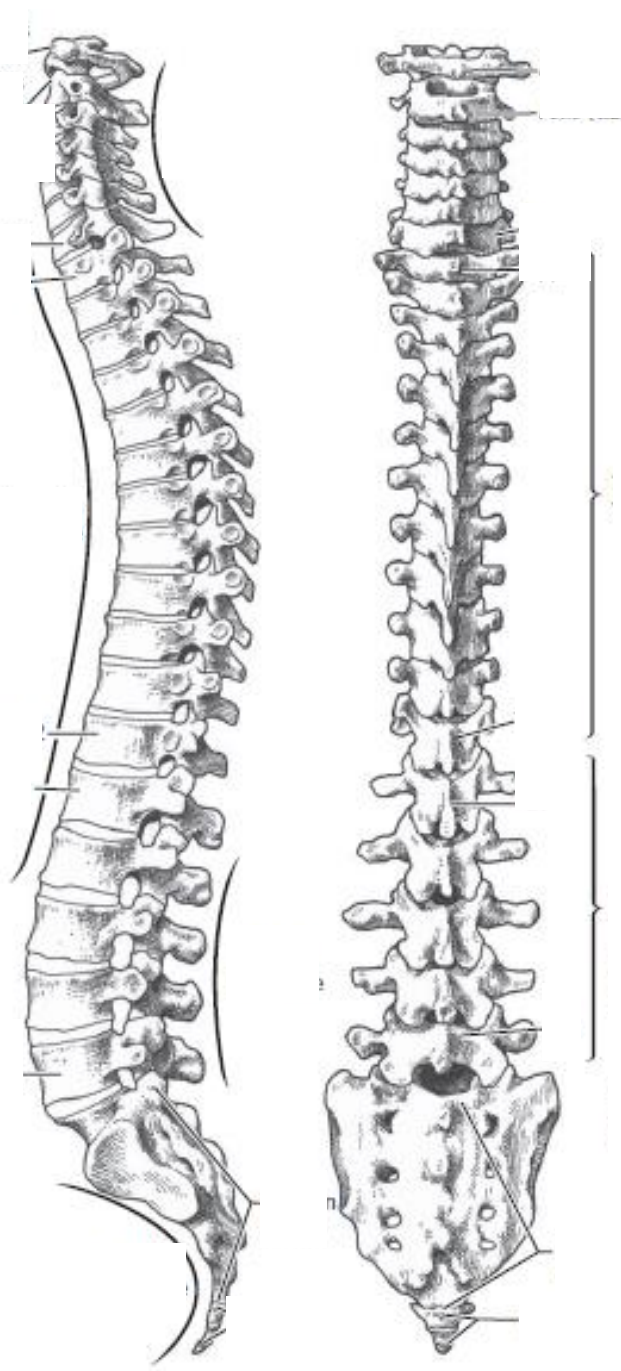
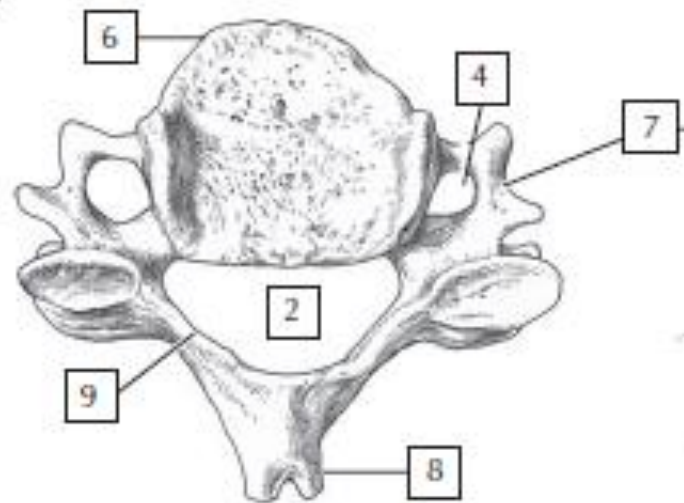
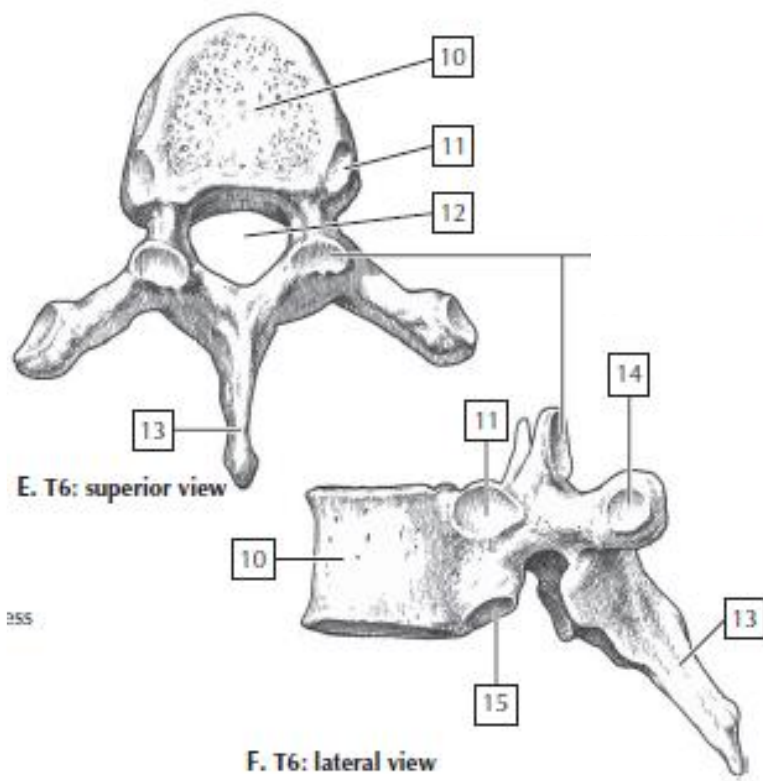
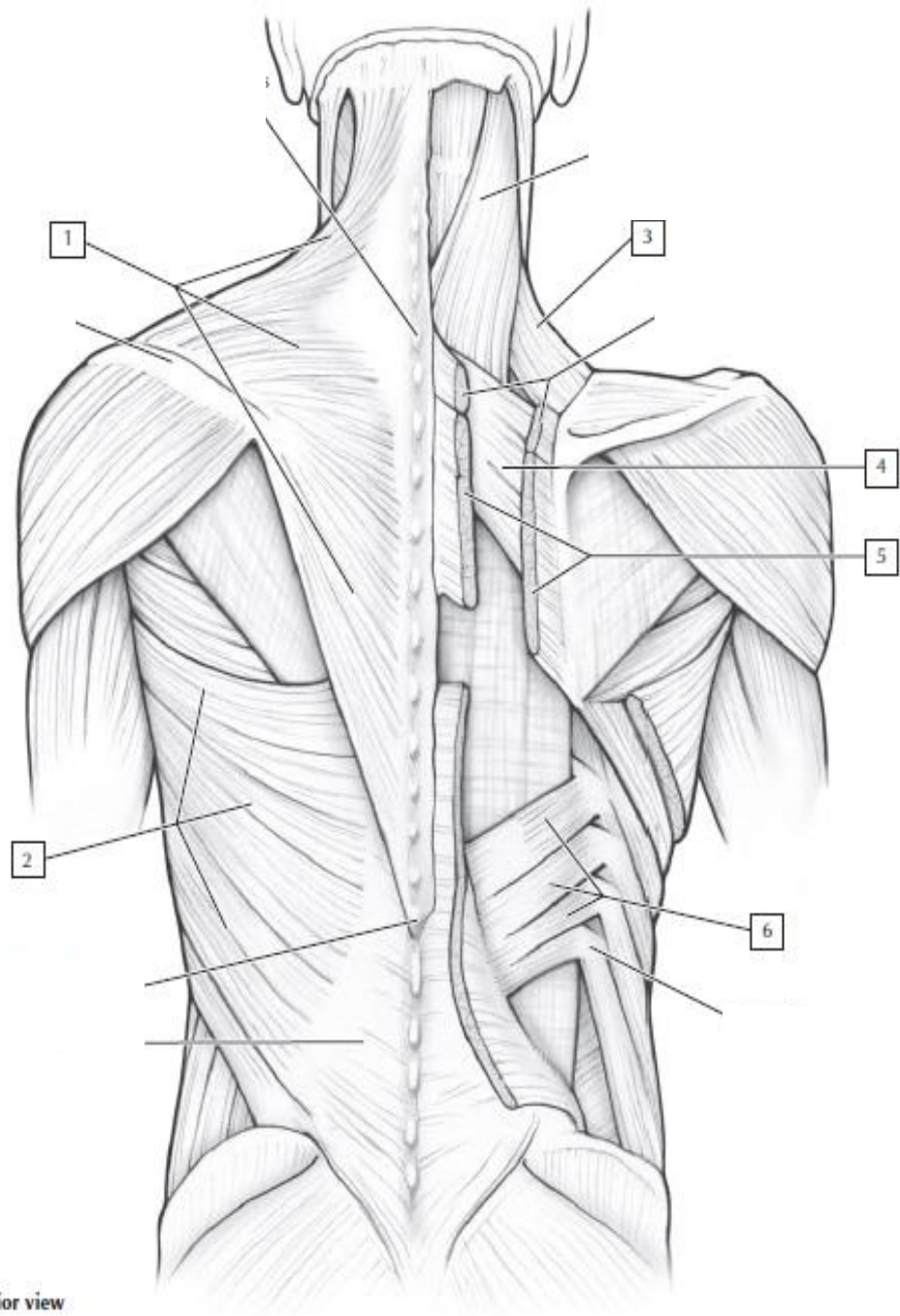
Posterior view

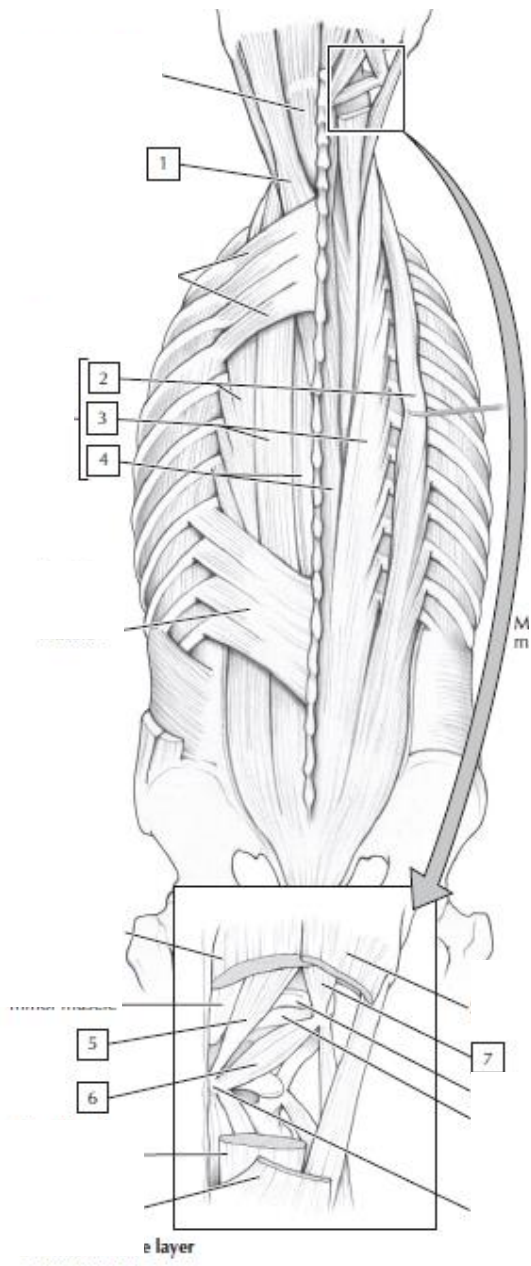

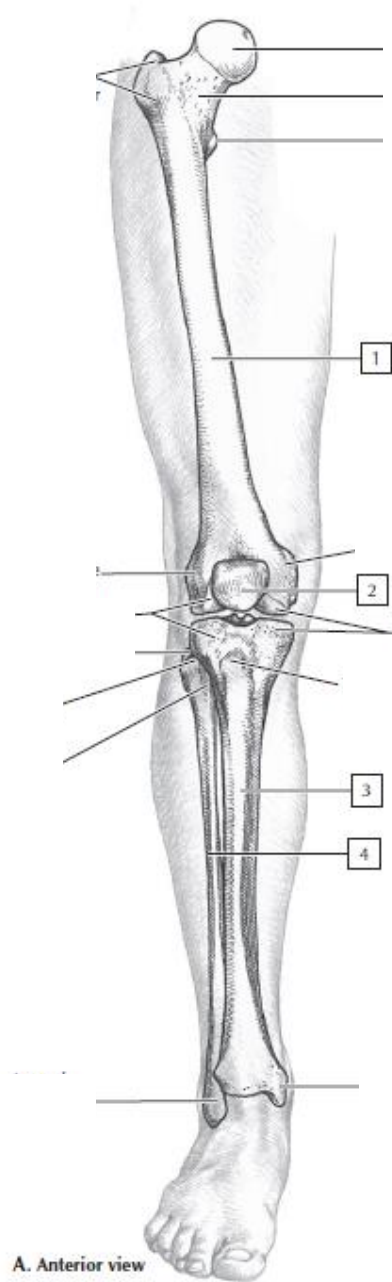

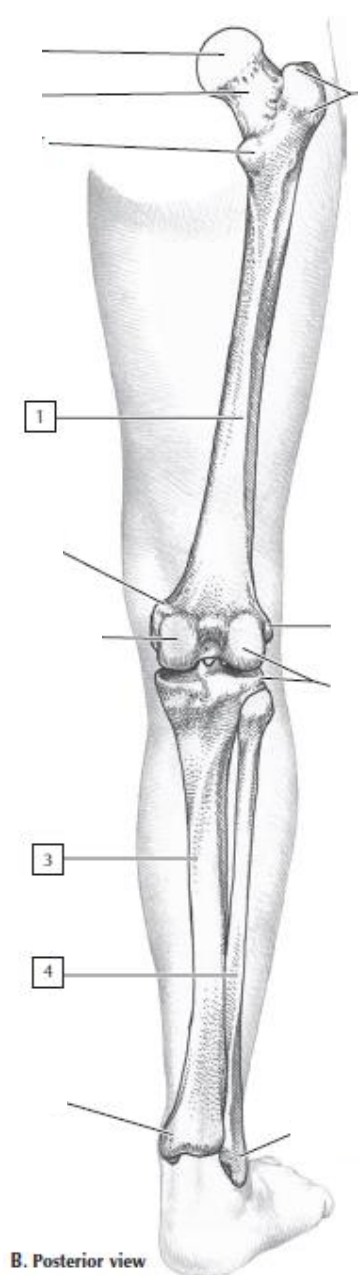

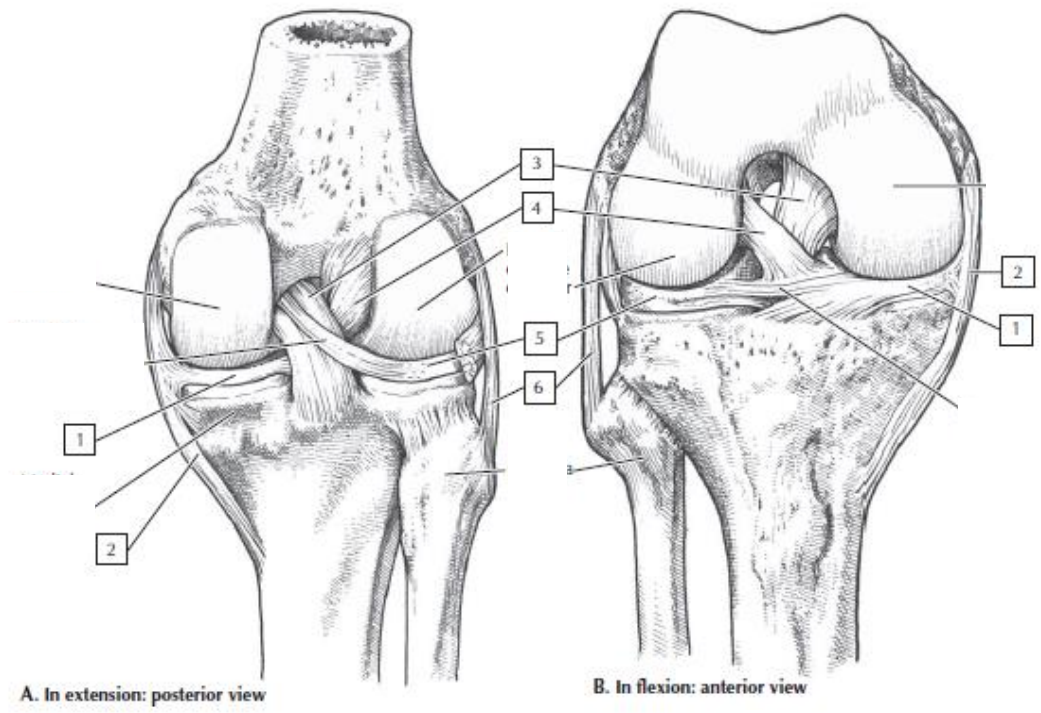

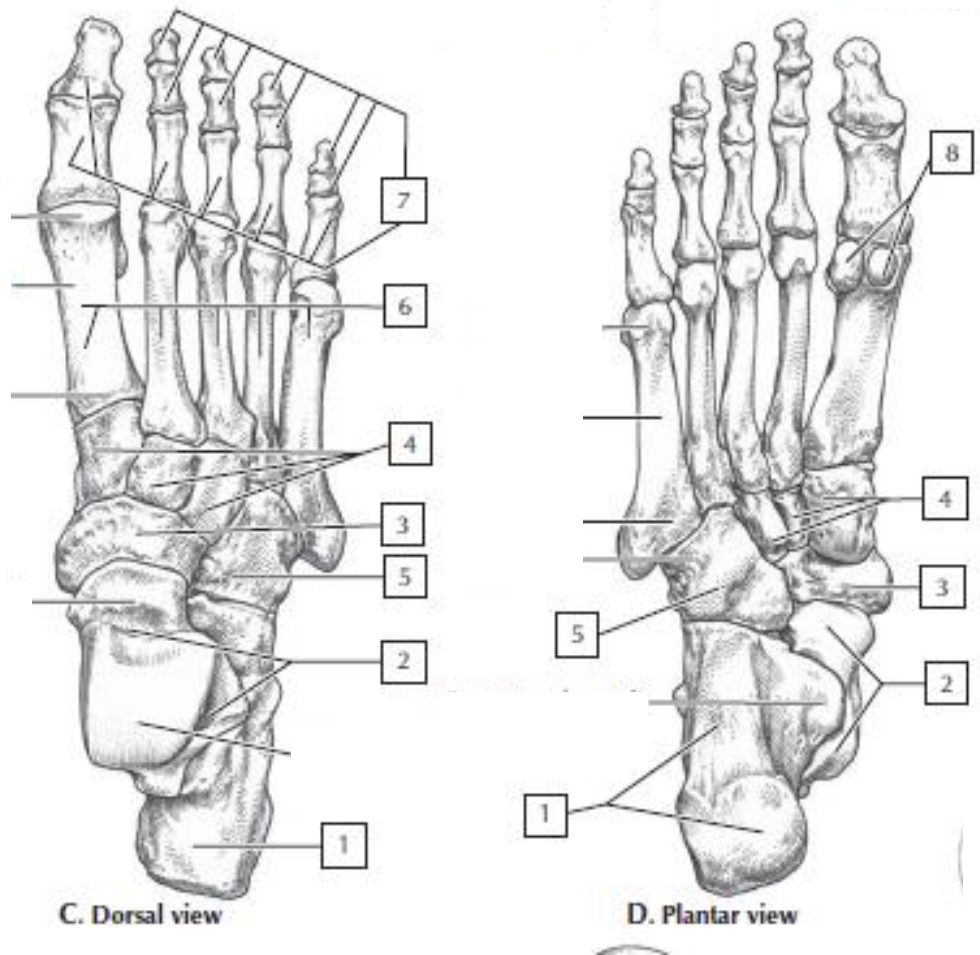

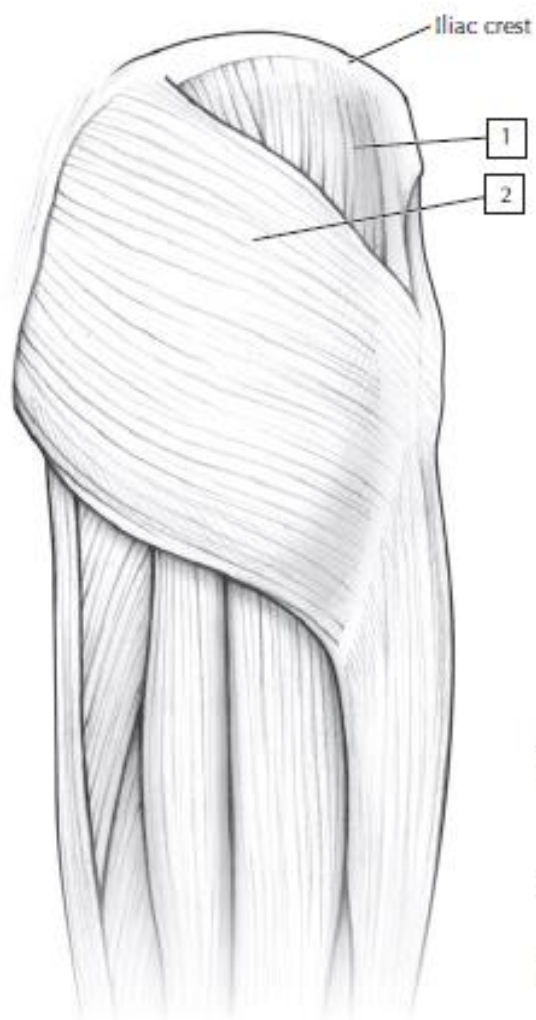

A. Posterior view, superficial dissection

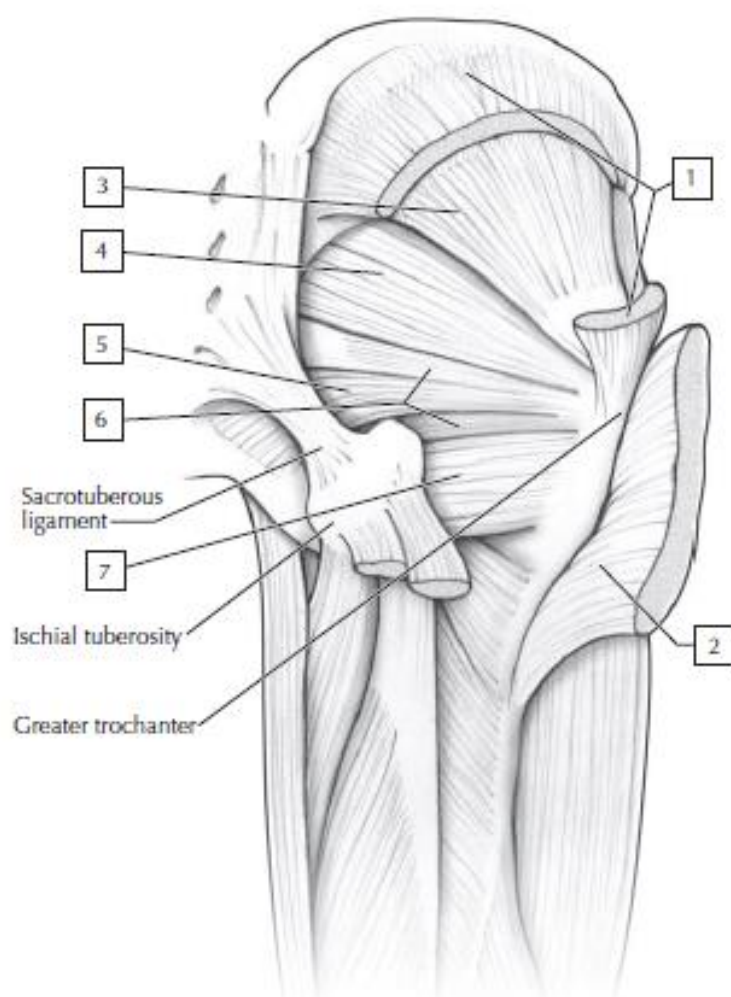

B. Posterior view, deeper dissection

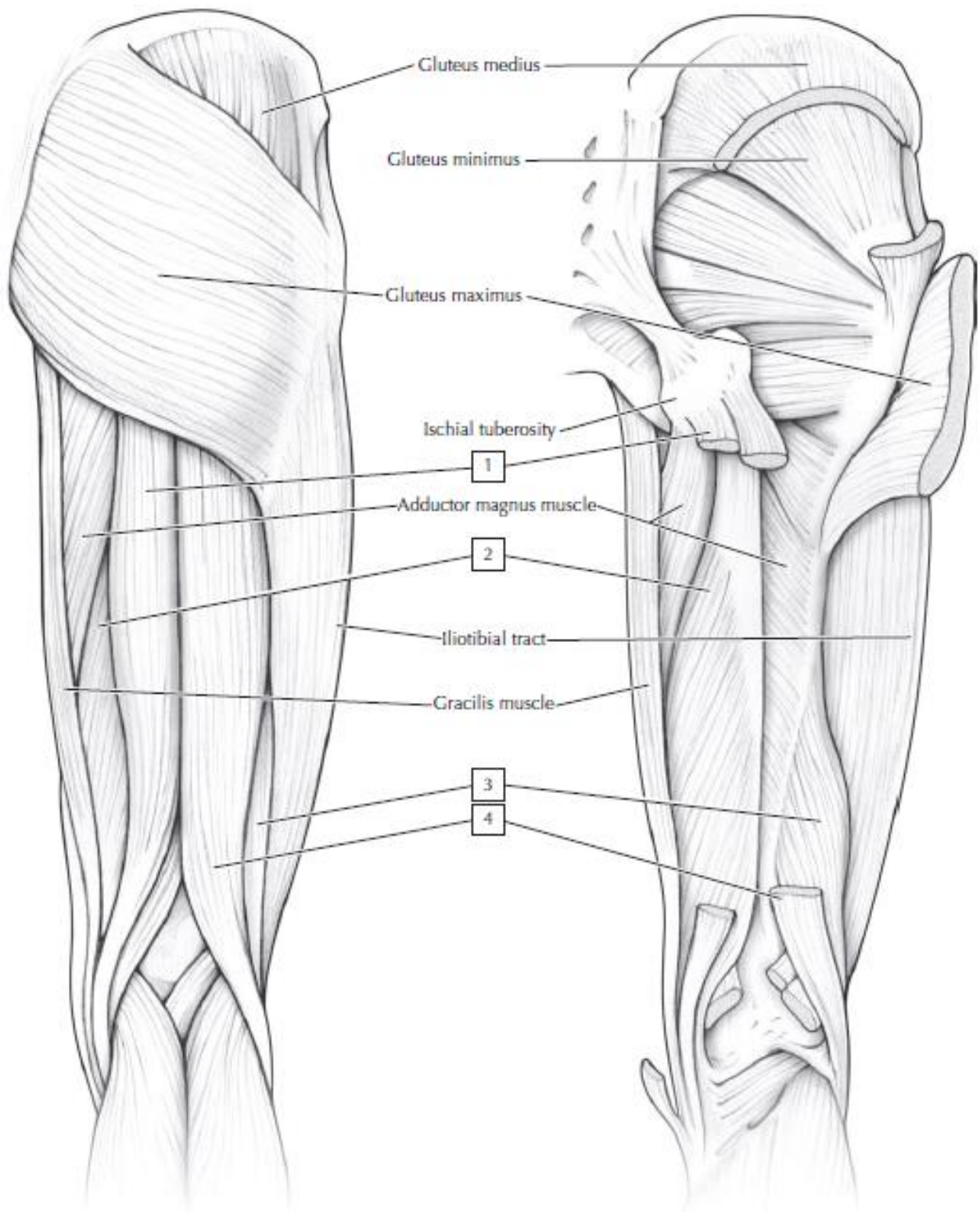

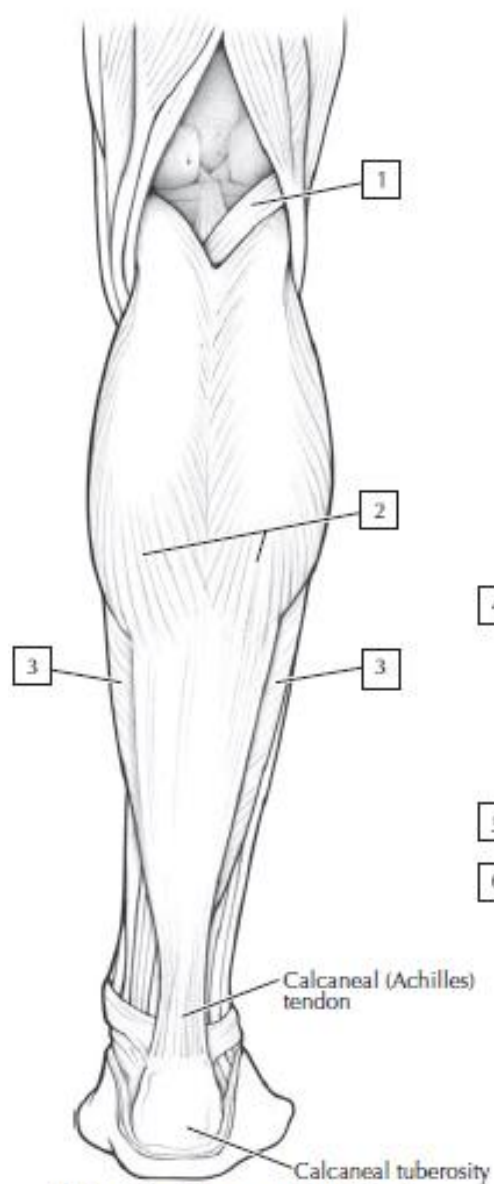

A. Posterior view, superficial dissection

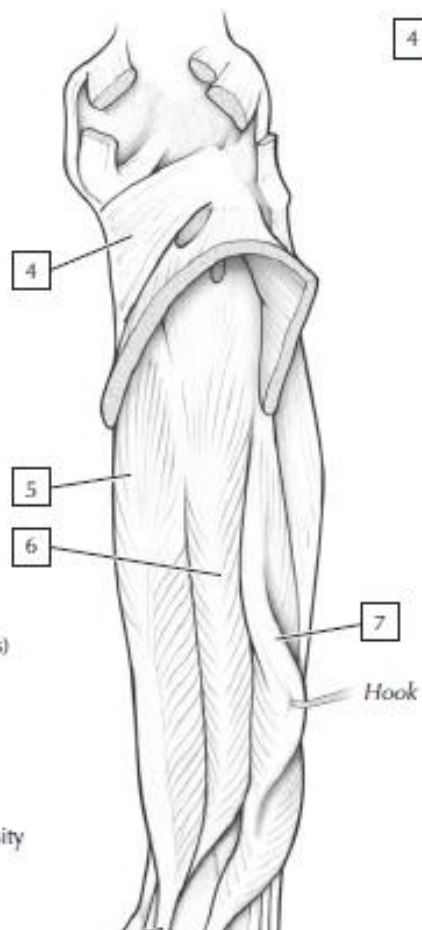

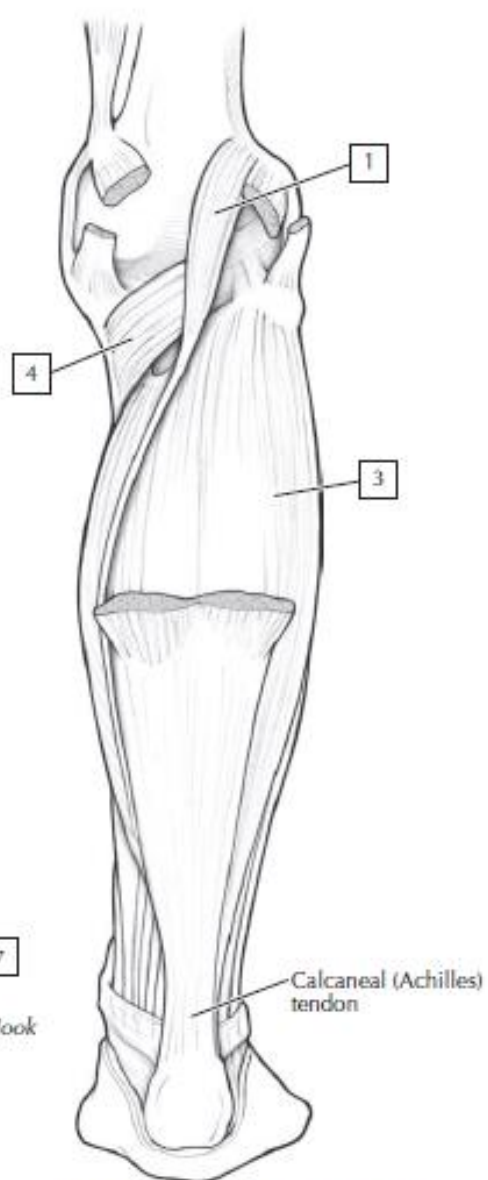

C. Posterior view, intermediate dissection

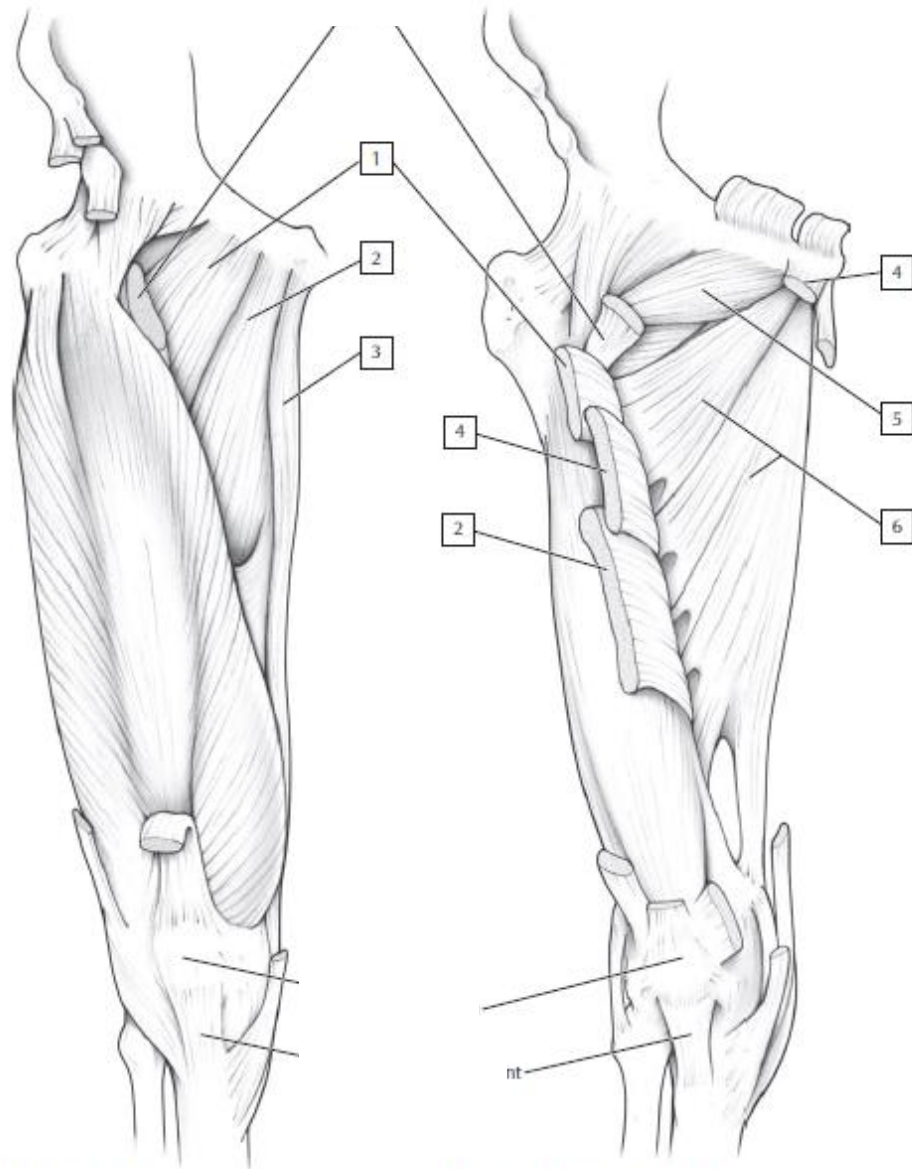

A. Anterior view

B. Anterior view, deep dissection



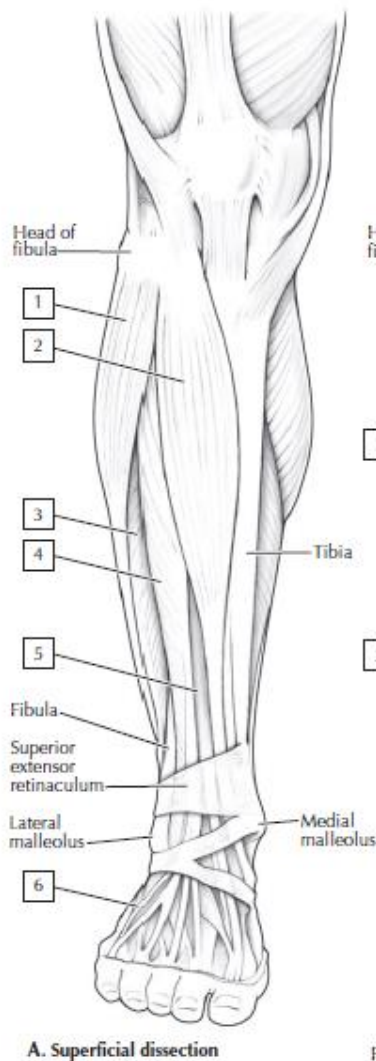

A. Superficial dissection



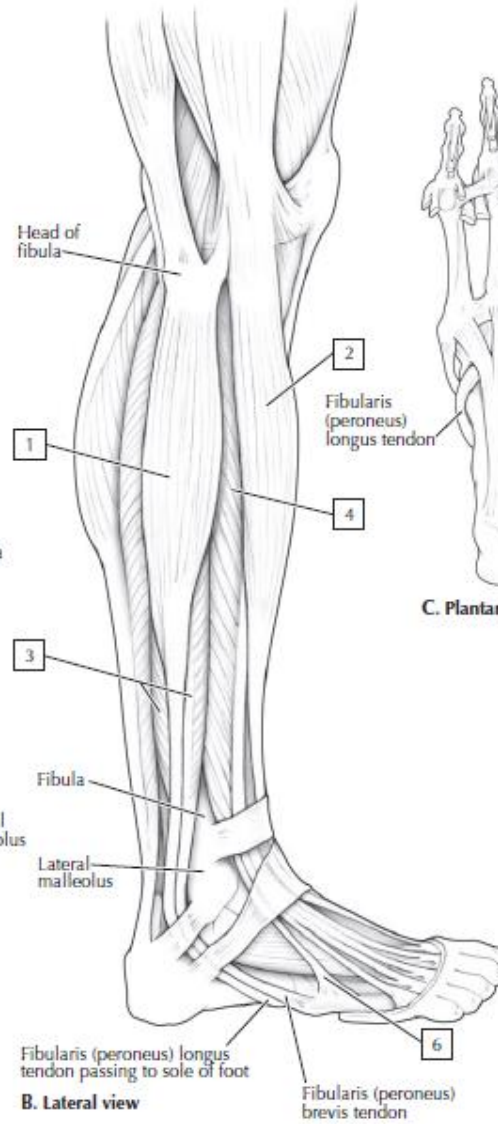

B. Lateral view



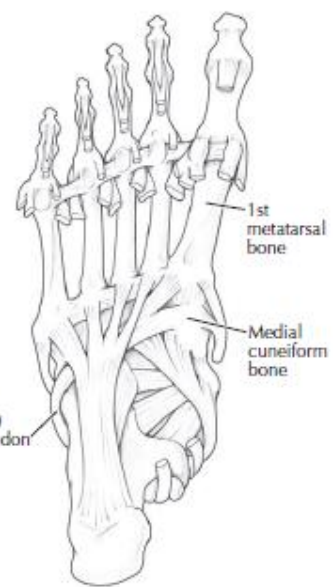

C. Plantar view