- 1) Arteria hepática común
- 2) Arteria gástrica izquierda
- 3) Arteria esplénica
- 4) Arteria mesentérica superior

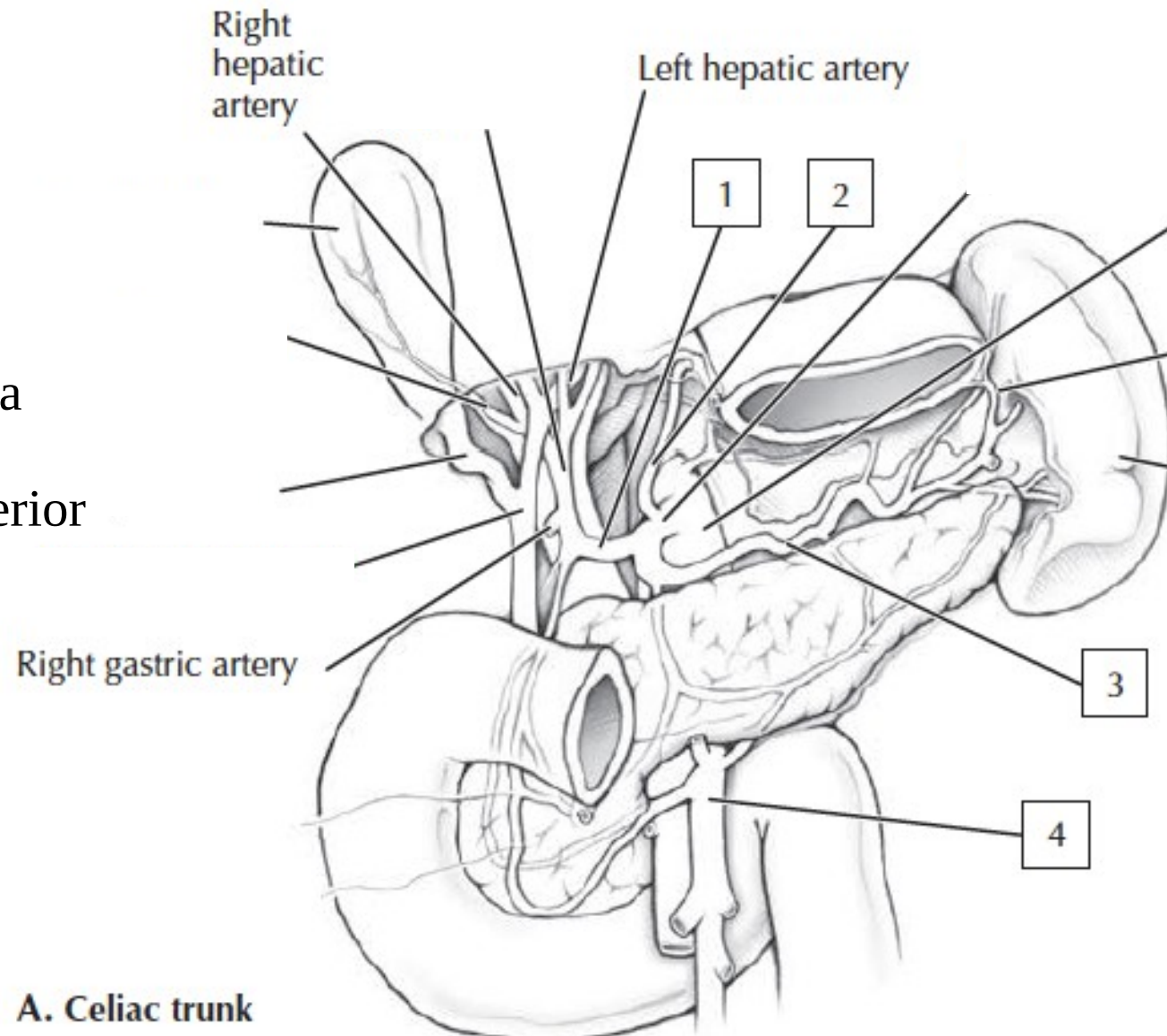

- 1) Hepática común
- 2) Gástrica izquierda
- 3) Esplénica
- 4) Mesentérica superior
- 5) Cólica media
- 6) Cólica derecha

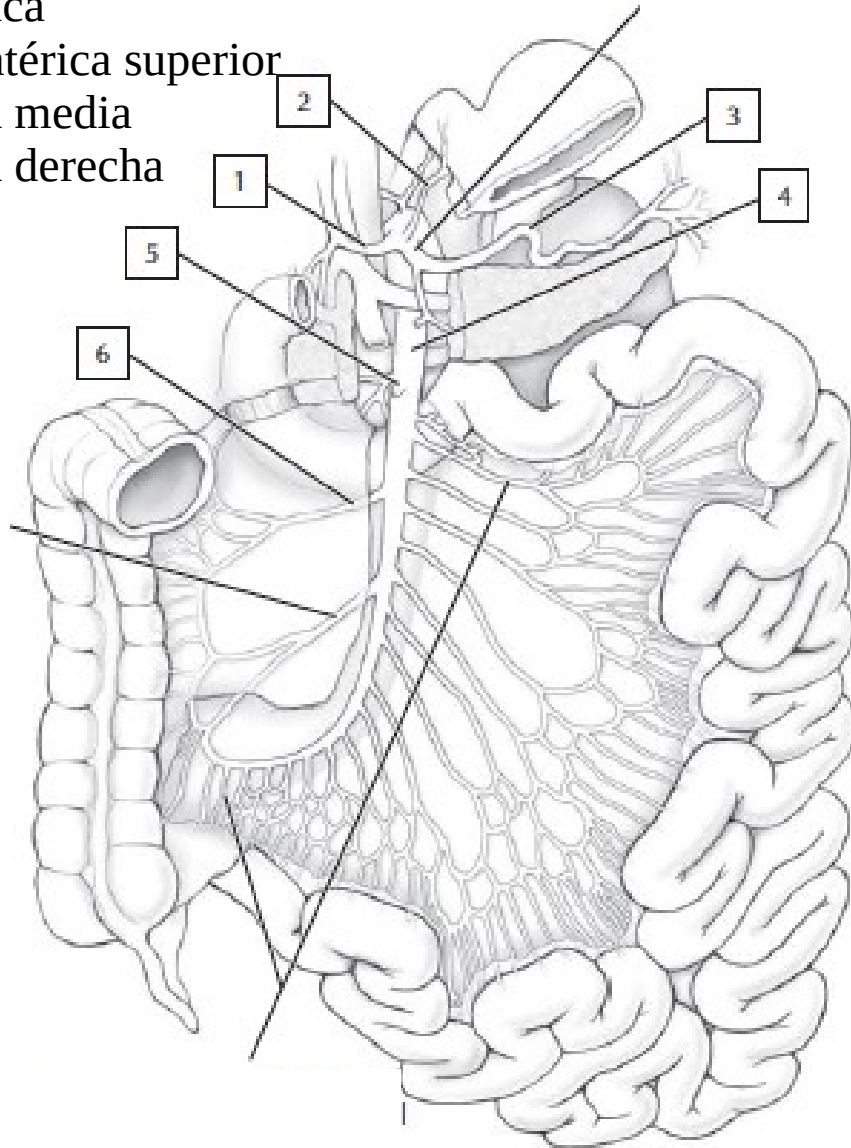

B. Superior mesenteric

- 7) Ileocólica
- 8) Cólica izquierda
- 9) Sigmoideas
- 10) Rectal superior

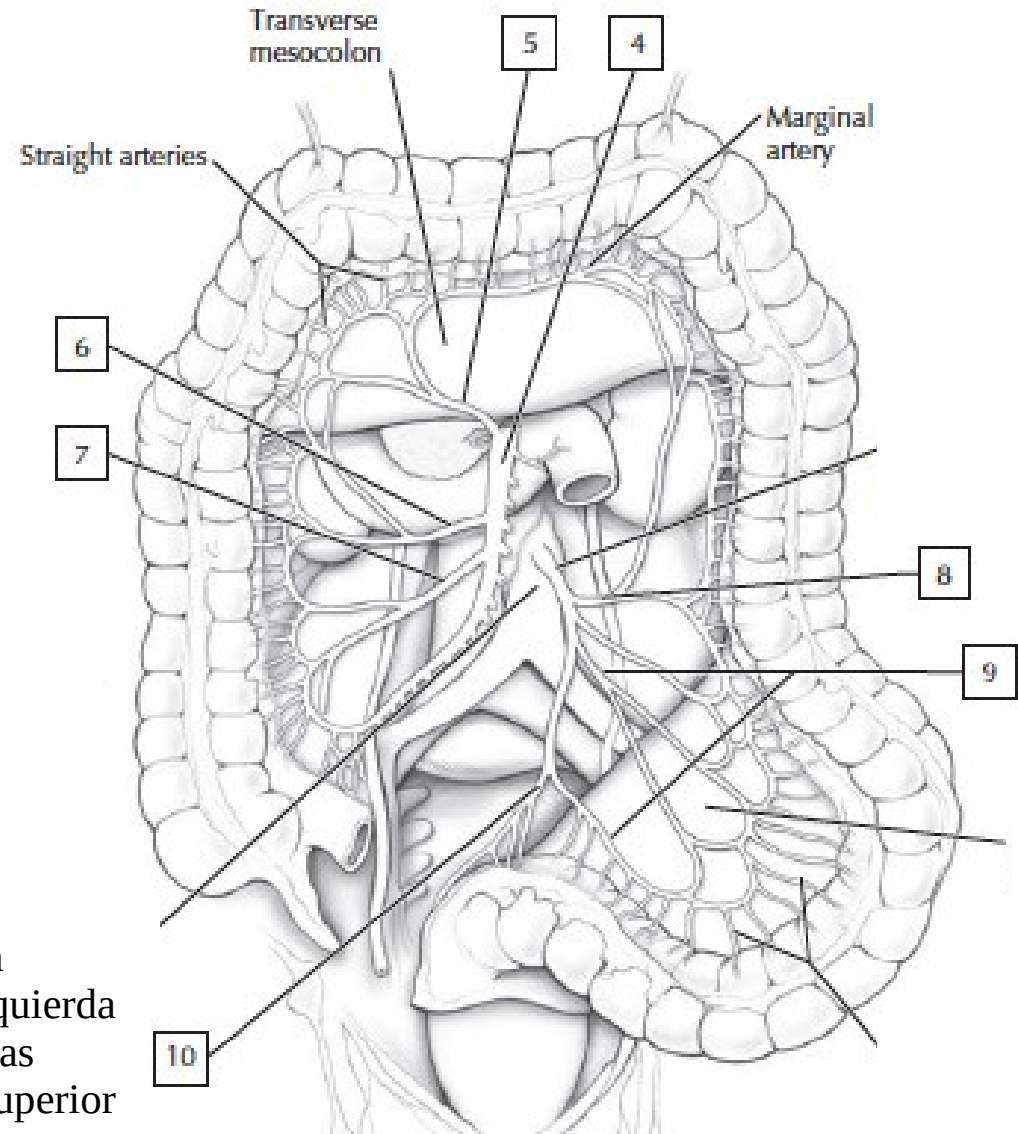

6) Vena hemiácigos



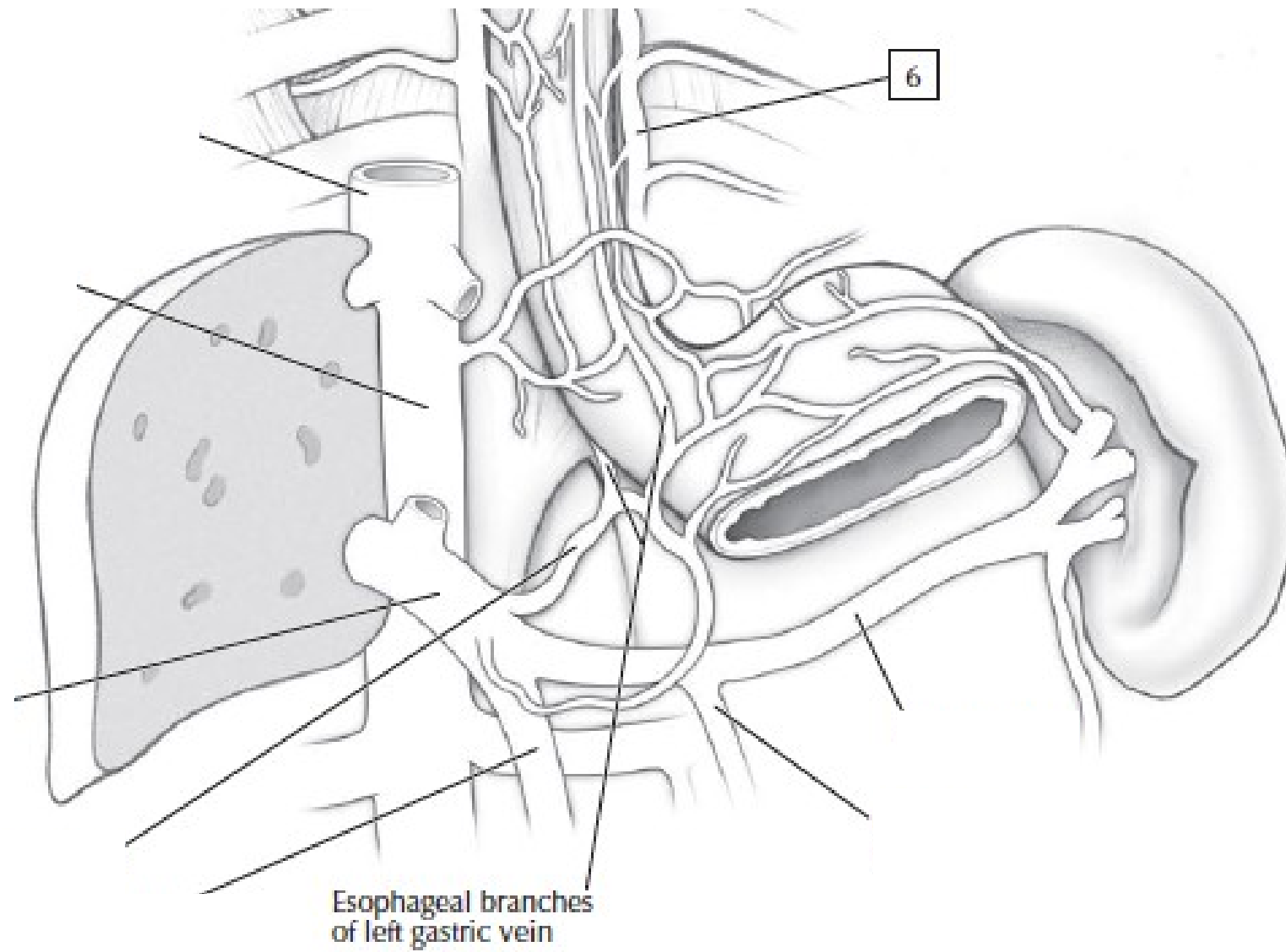

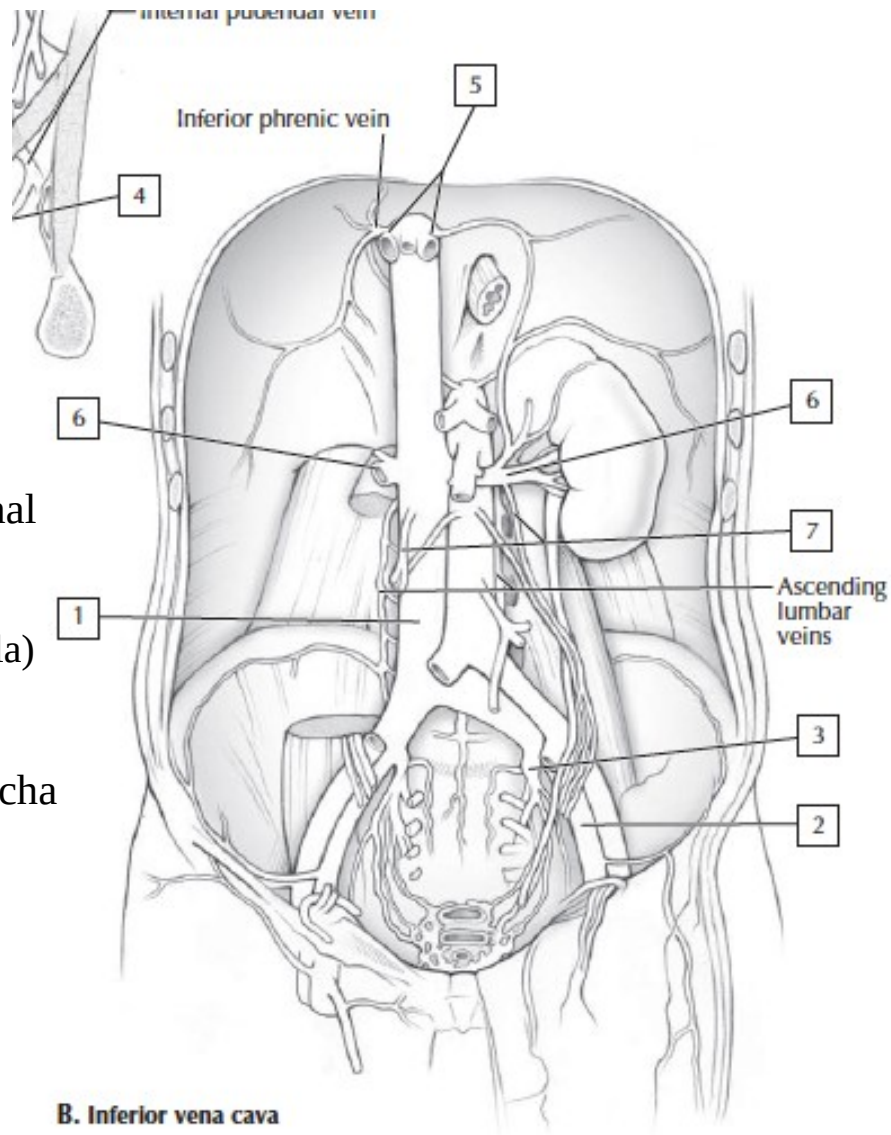

- 1) Vena Cava abdominal
- 2) Vena ilíaca externa
- 3) Venas ilíaca interna
- 4) (no se ve lo que señala)
- 5) Venas hepáticas
- 6) Vena renal
- 7) Vena testicular derecha

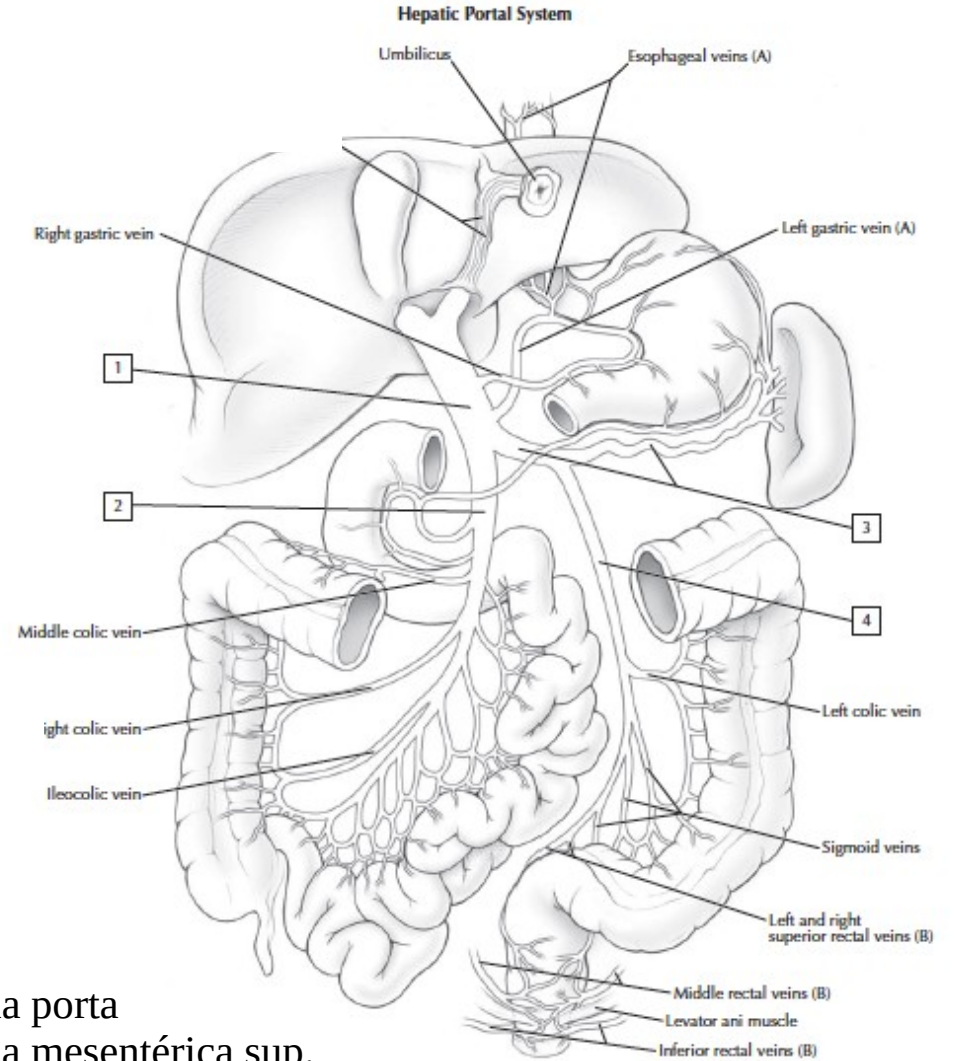

- 1) Vena porta
- 2) Vena mesentérica sup.
- 3) Vena esplénica
- 4) Vena mesentérica inf.

- | | | | | | |
|---------------------|-------------------|-------------------|--------------------|----------------------|---------|
| 1)Higado | 2)Vesícula biliar | 3)Duodeno | 4)Colon ascendente | 5)Ciego | 6)Íleon |
| 7)ampolla rectal | 8)recto | 9)colon sigmoideo | 10)yeyuno | 11)colon descendente | |
| 12)colon transverso | 13)estómago | 14)esófago | | | |



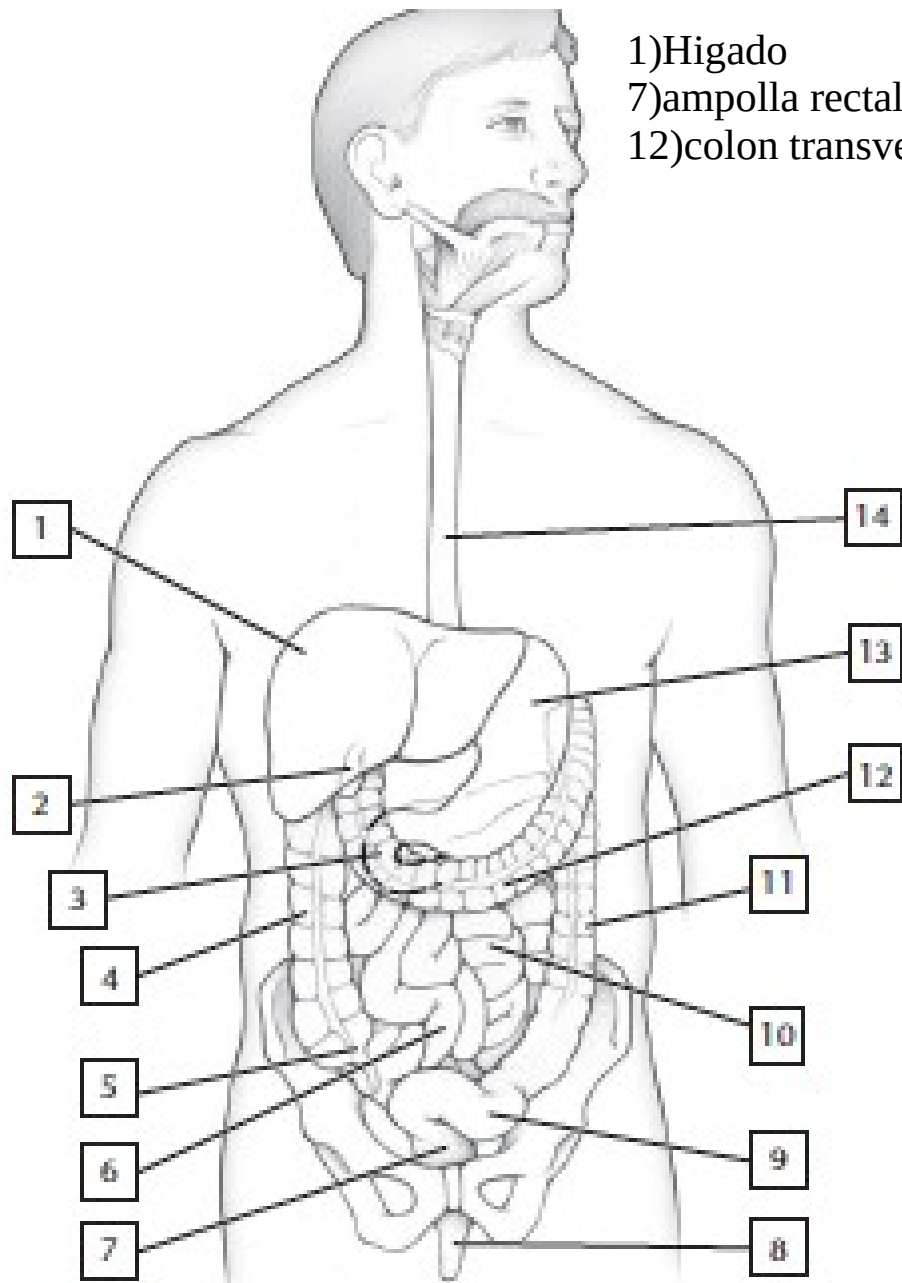

A. Organization of gastrointestinal system



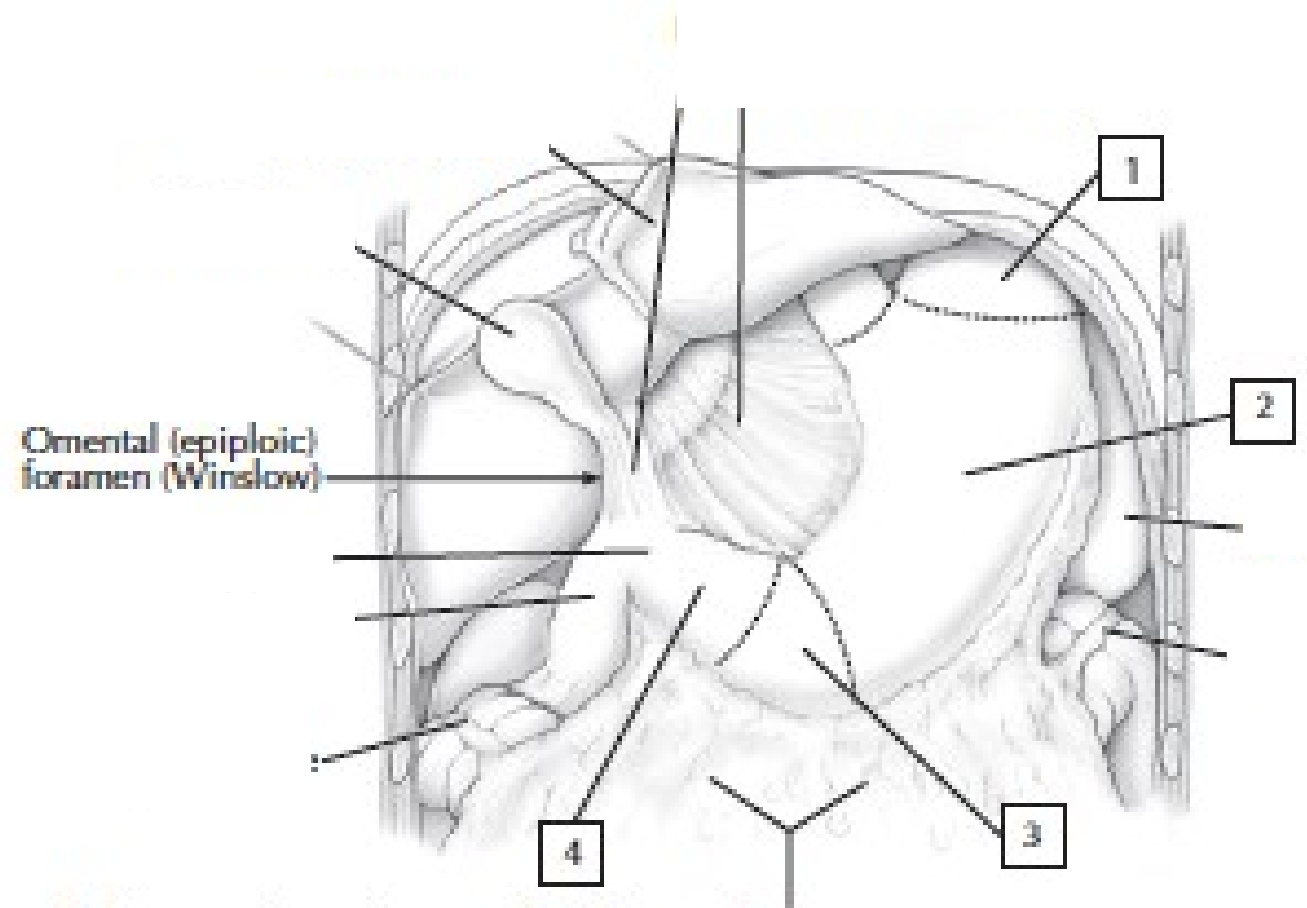

A. Viscera: stomach

- 1)Fundus gástrico
3)Antro pilórico

- 2)Cuerpo
4)Conducto pilórico



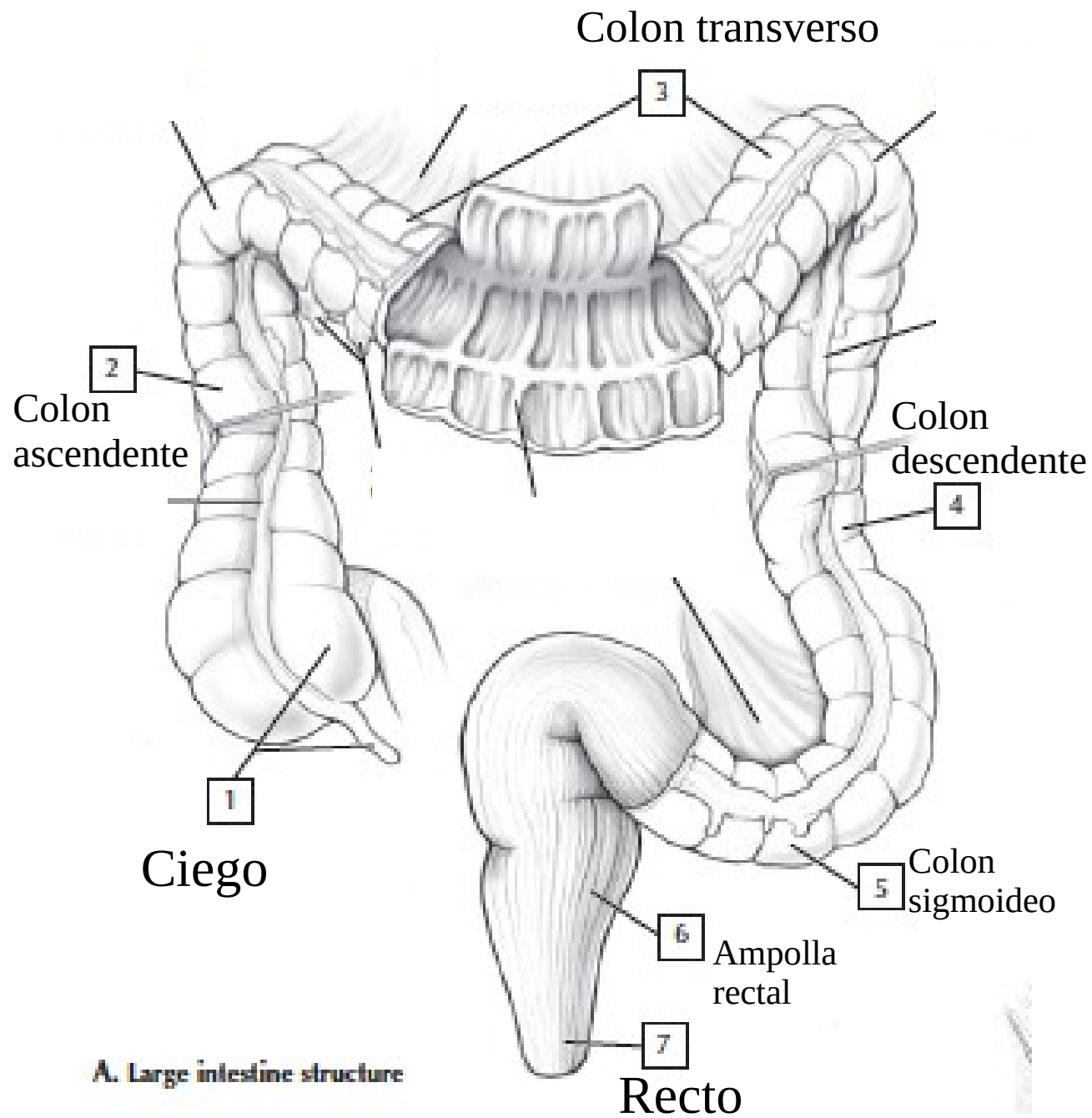

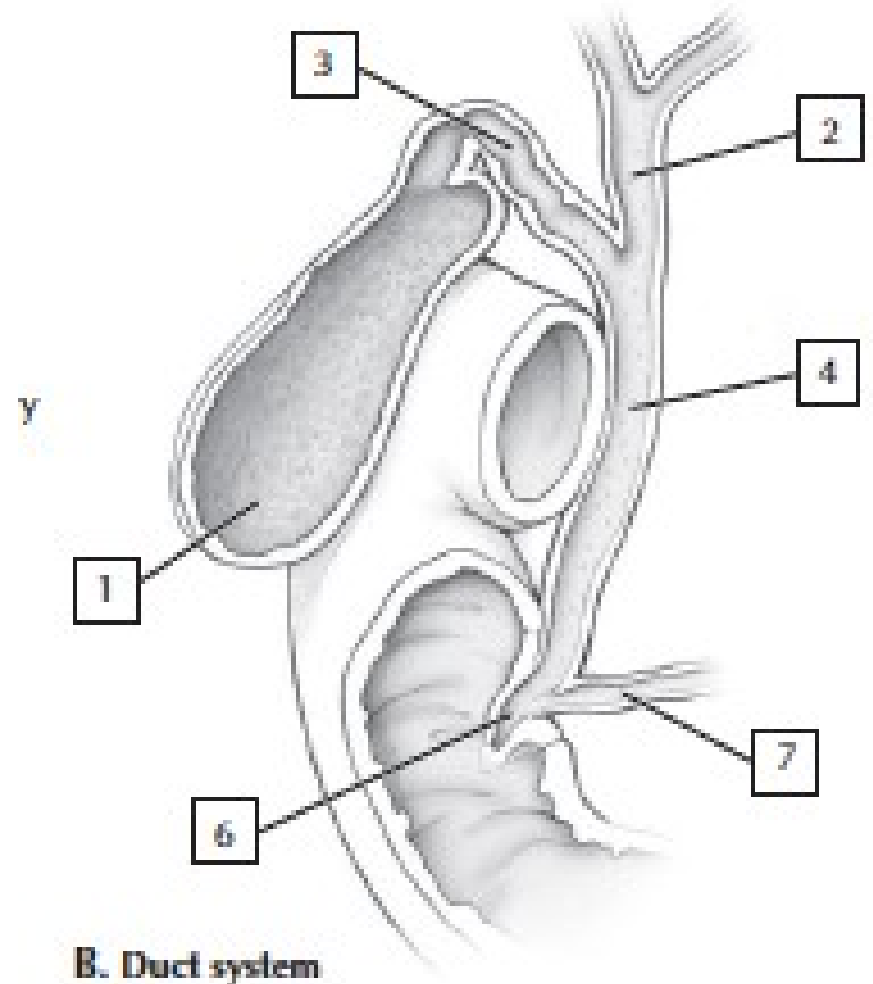

- | | |
|---------------------|------------------------|
| 1) Vesícula biliar | 2) conducto hepático |
| 3) Conducto cístico | 4) conducto coledoco |
| 6) Papila de Vater | 7) consucto de Wirsung |



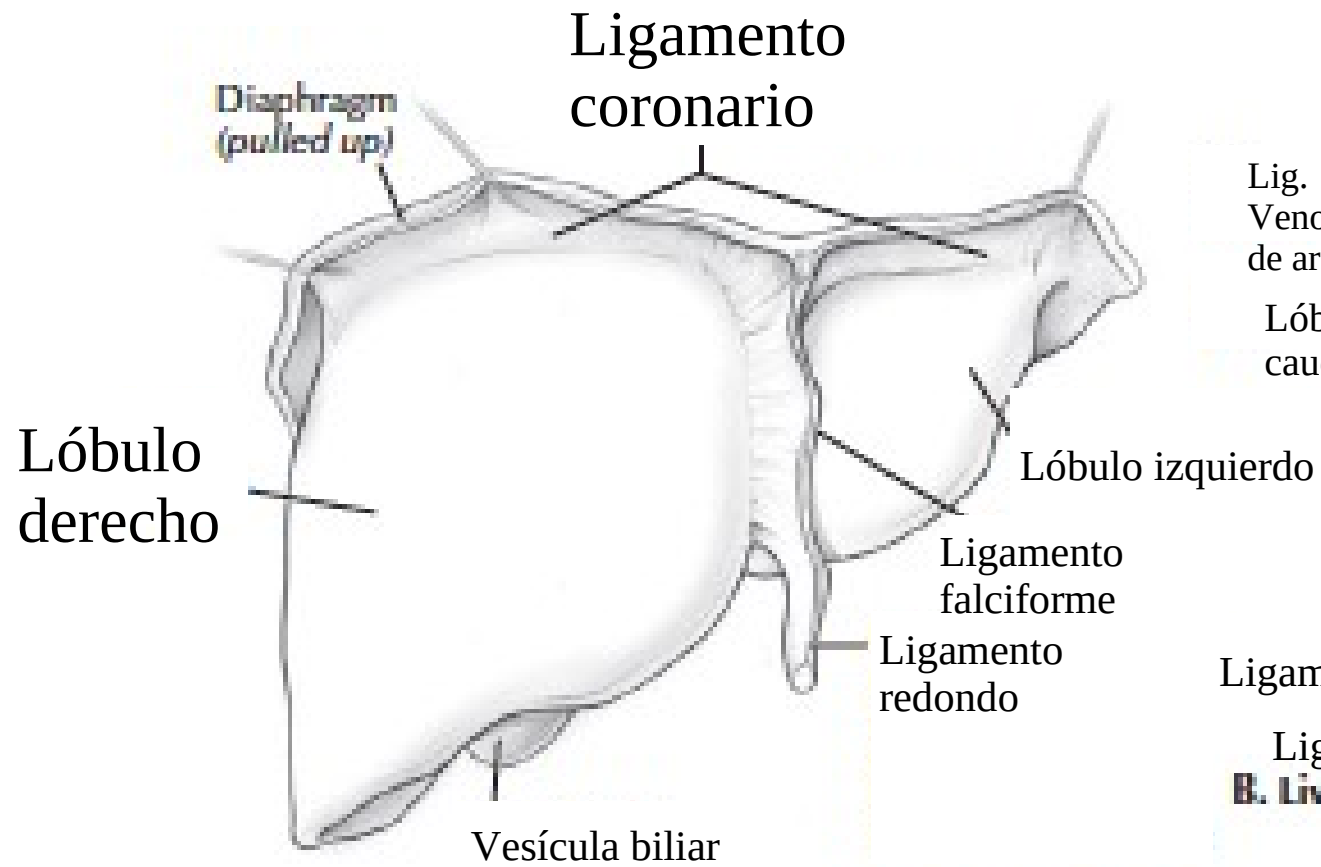

A. Liver: anterior view



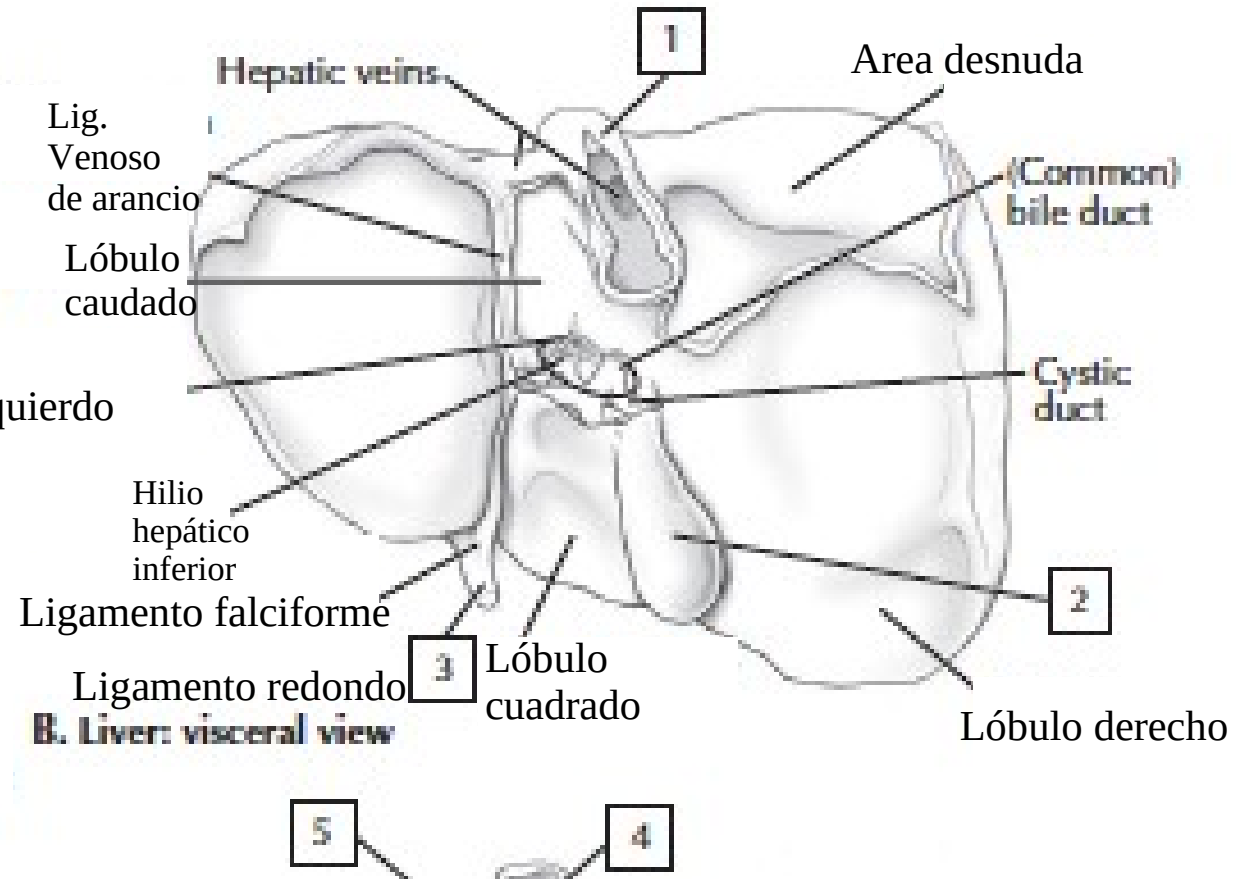

B. Liver: visceral view

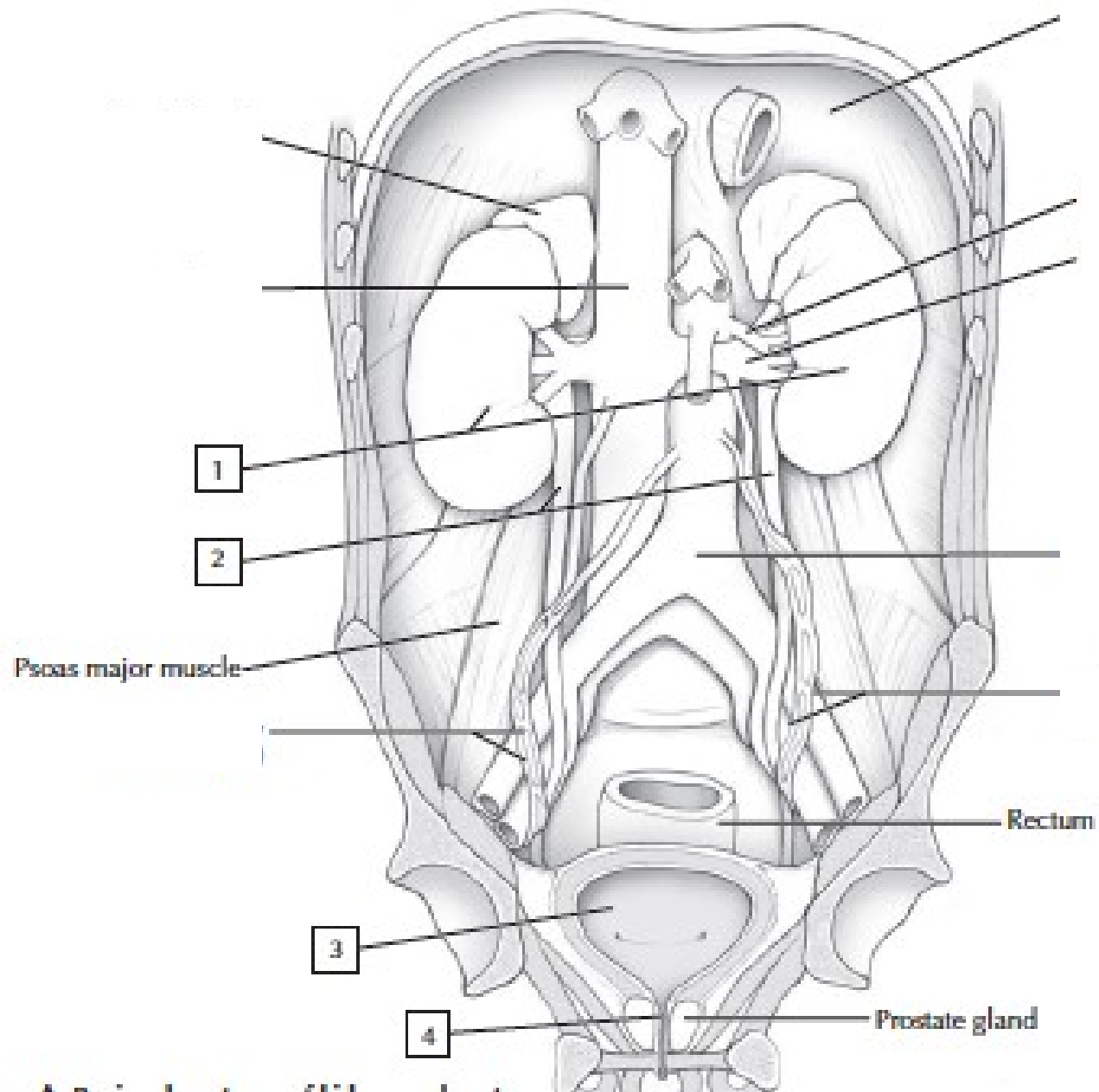

1)Riñones

2)Vena renal

3)Uréter

4)Arterias renales





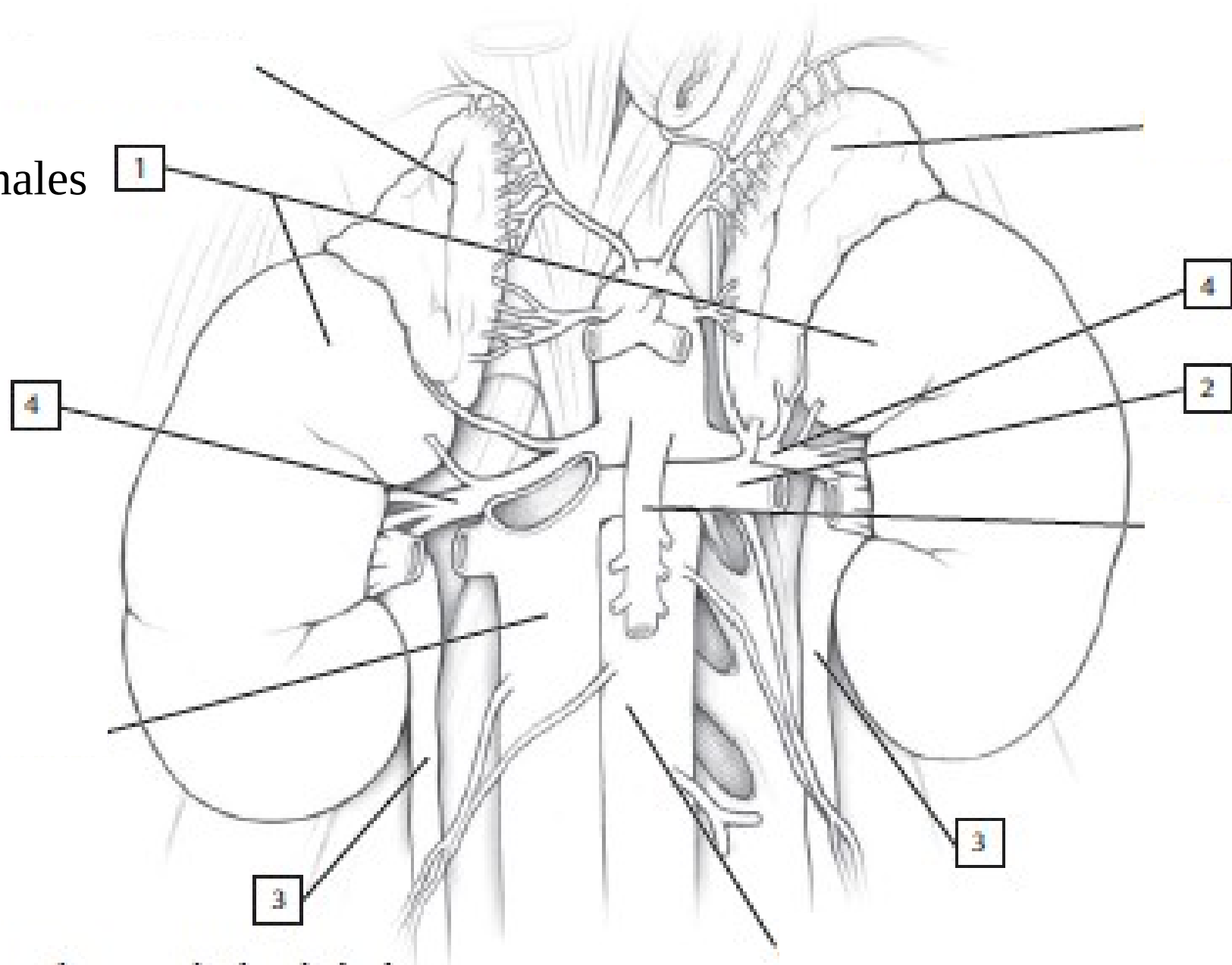

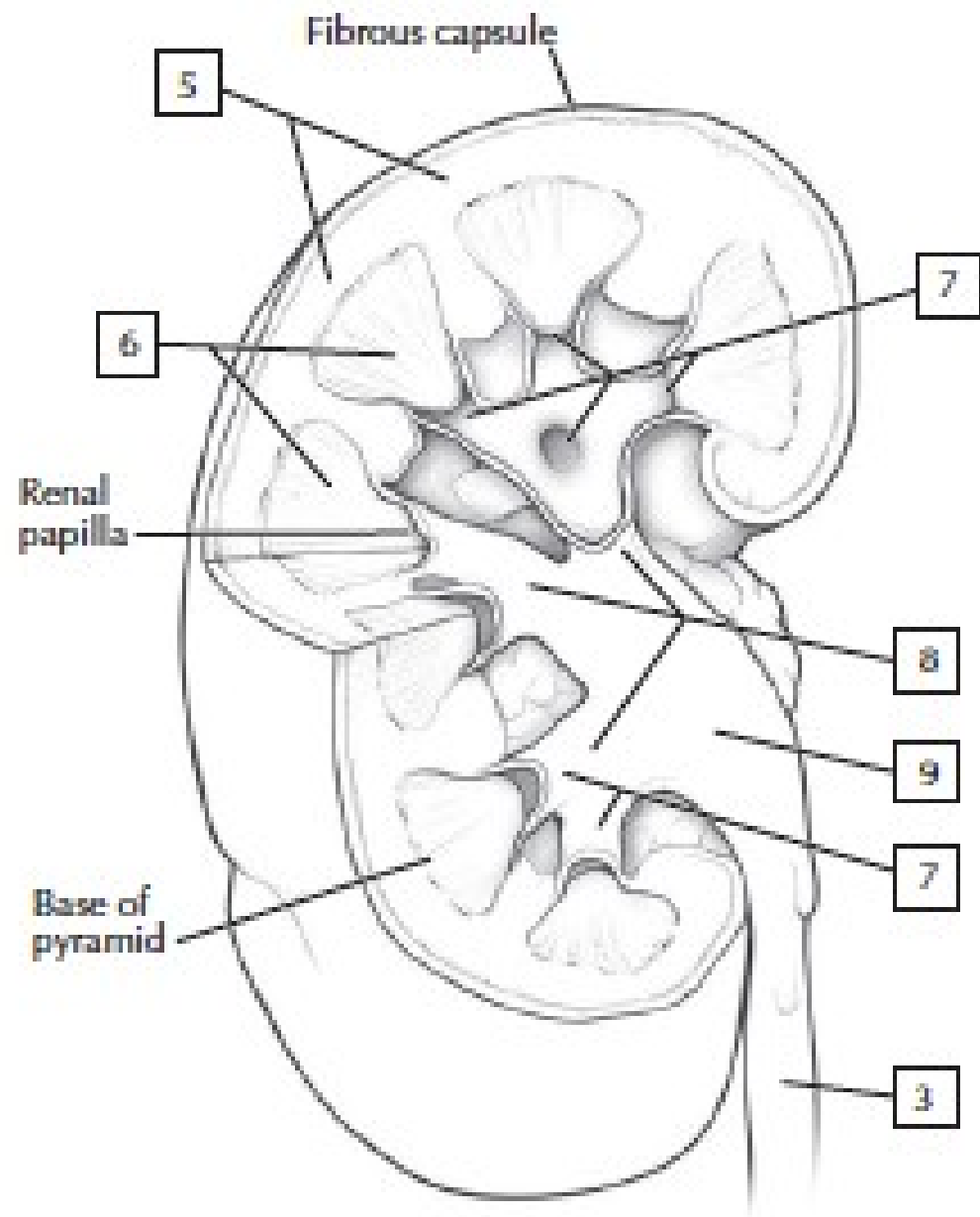

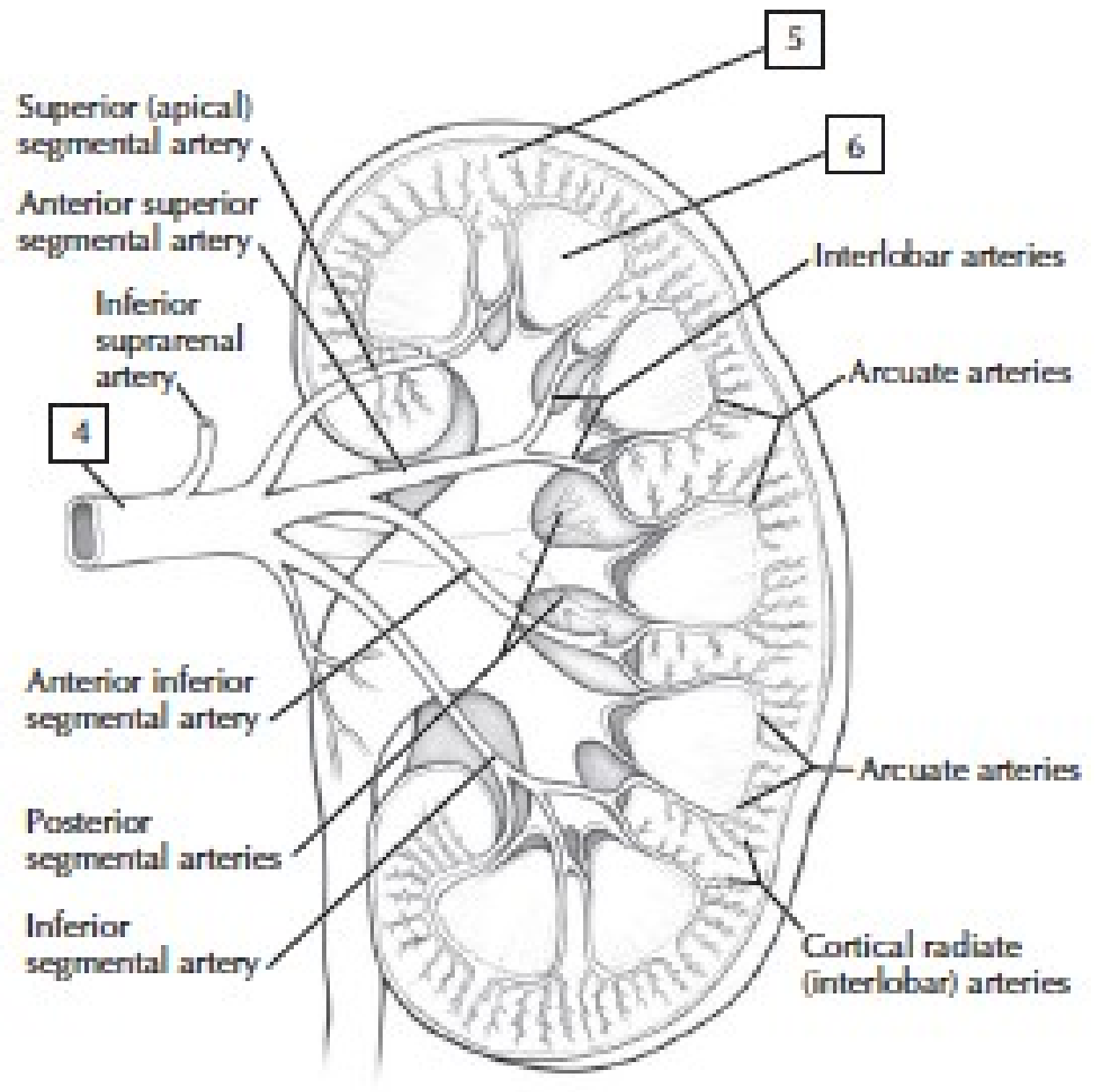

3)Uréter

4)Arteria renal

5)Columnas de Ferrein

6)Pirámides de Malpighi

7)Cáliz menor

8)Cáliz mayor

9)Pelvis renal