Visceras Metaperitoneales I

Dr. Ignacio de la Cruz Muros
Profesor ayudante doctor
Facultad de Medicina

VÍSCERAS ABDOMINALES- Localización



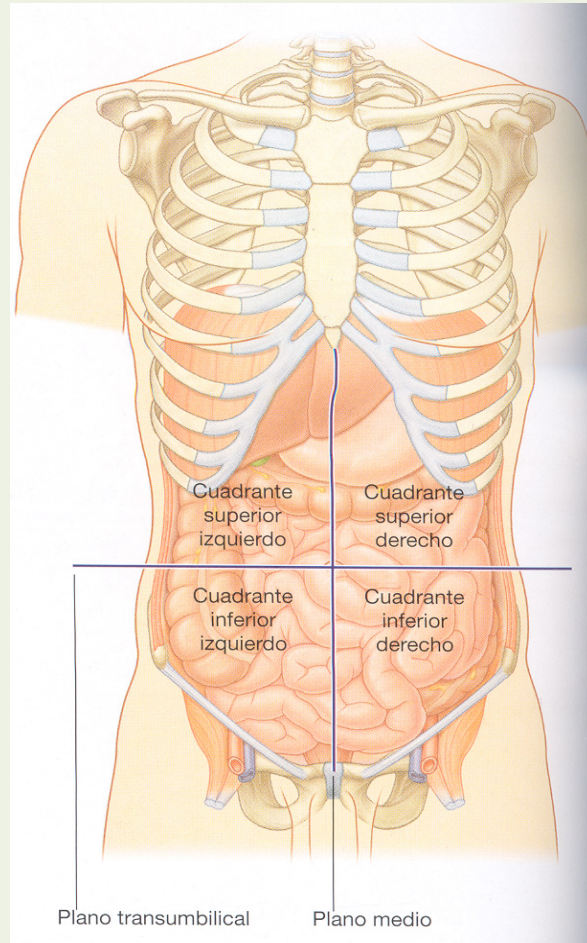

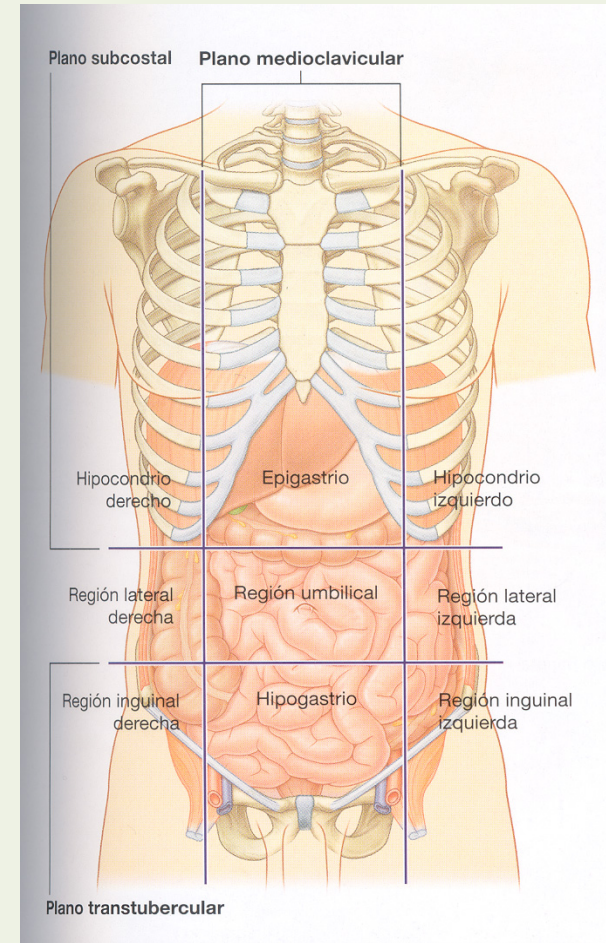

VÍSCERAS ABDOMINALES- Clasificación



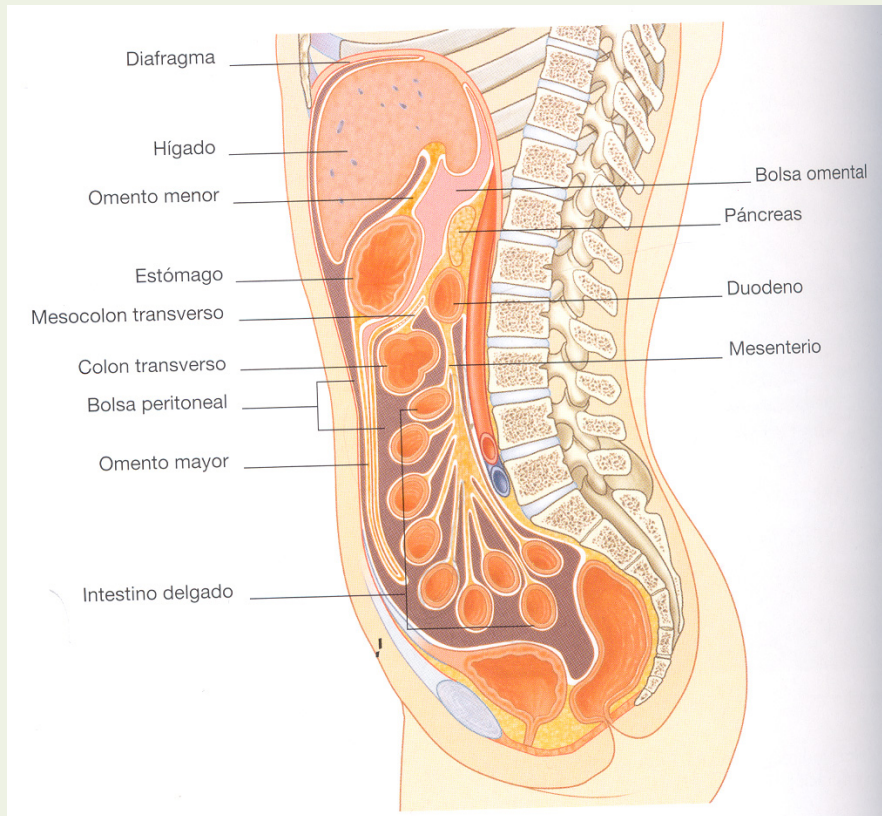

Vísceras Retroperitoneales

Vísceras Metaperitoneales

Vísceras Intraperitoneales

VÍSCERAS METAPERITONEALES



1.- Duodeno

2.- Páncreas

3.- Bazo

4.- Hígado

VÍSCERAS METAPERITONEALES

1.- Duodeno

2.- Páncreas

3.- Bazo

4.- Hígado



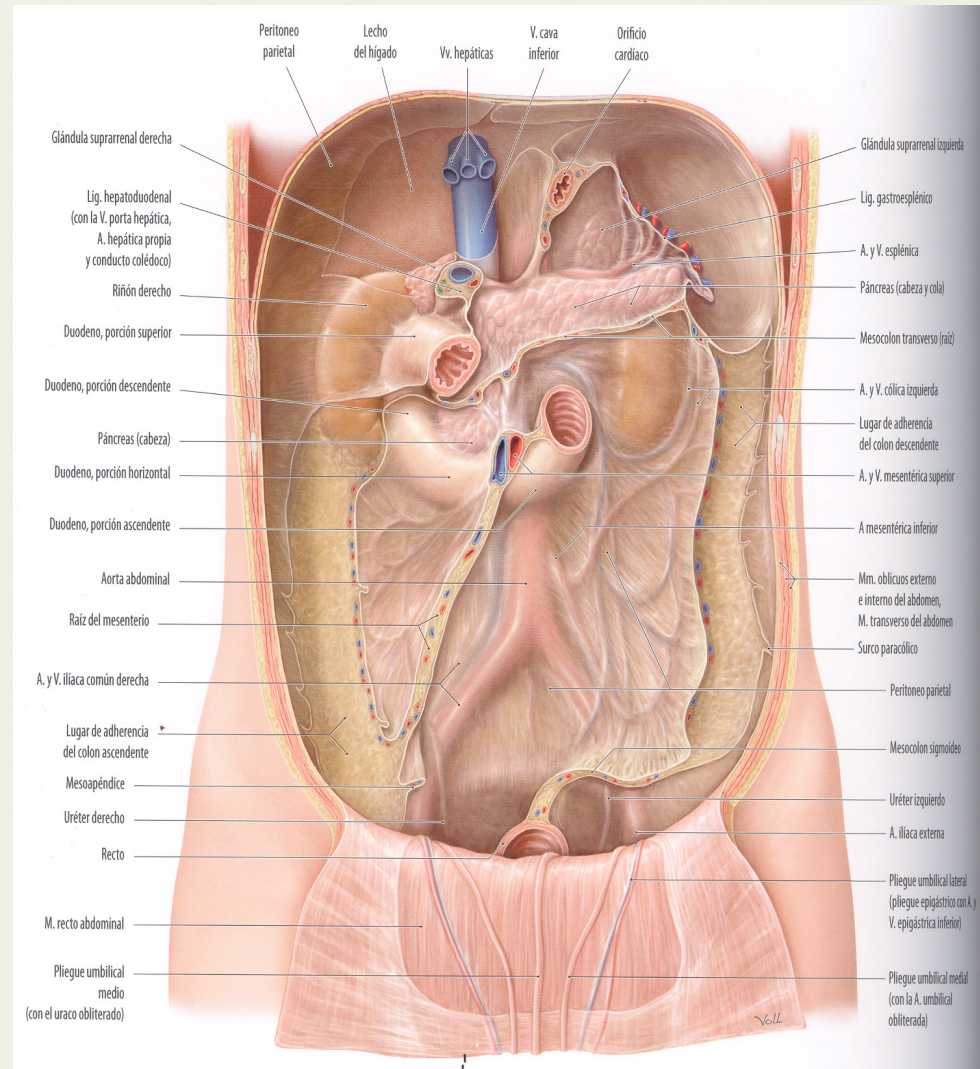

VÍSCERAS METAPERITONEALES

Duodeno



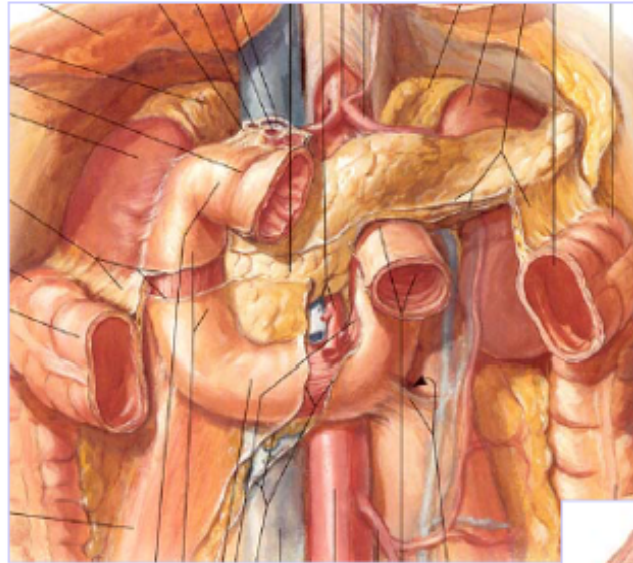

Papila de Vater

Pliegues circulares
de Kerckring

1º Porción (bulbo)
D12-L1



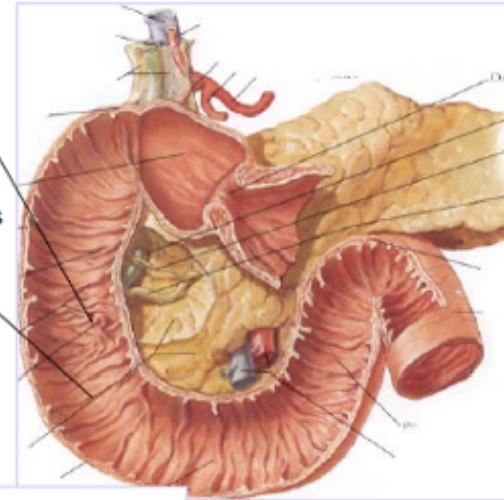

2º Porción (descendente)
L1-L3-4

Submucosa
Muscular interna
Muscular externa

Capas de la pared
duodenal

4ª Porción (ascendente)
L2, ángulo duodeno-yeyunal

3º Porción (horizontal)

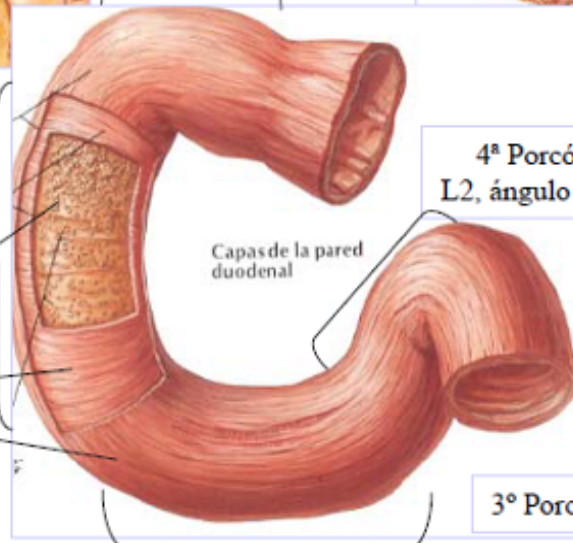

VÍSCERAS METAPERITONEALES

Páncreas



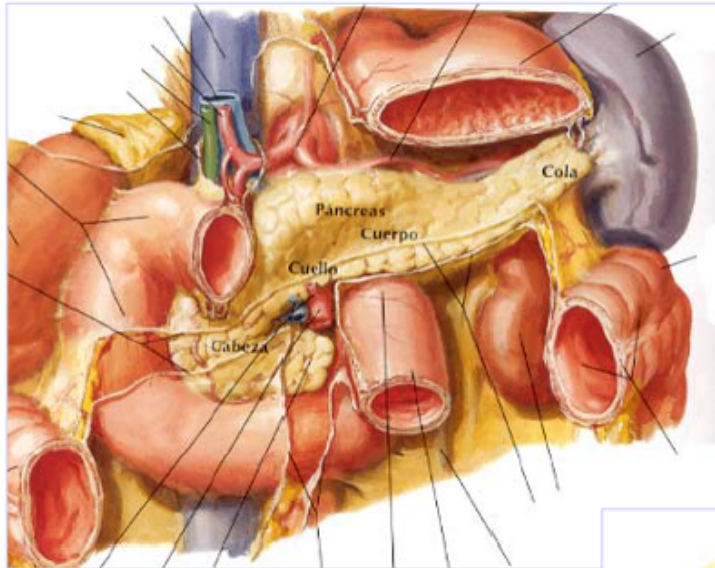

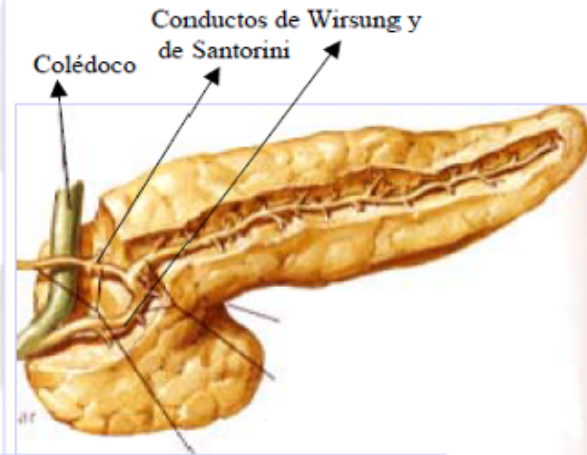

Endocrina y exocrina
Multilobulado
70-90 g
L2 (de duodeno a bazo)



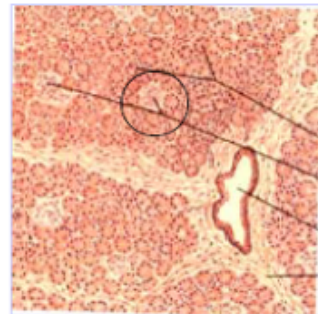

Acino



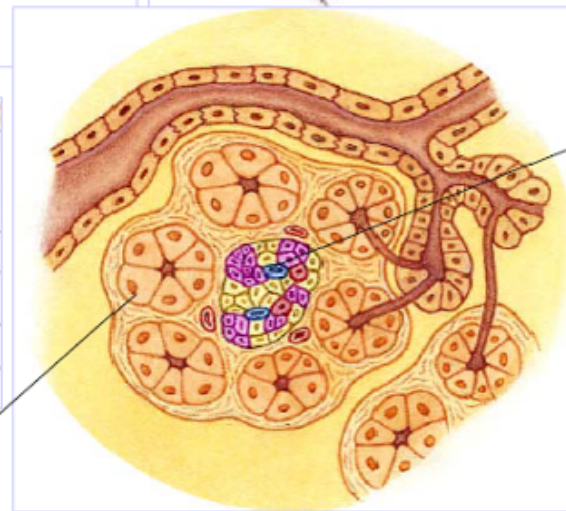

Islote de Langerhans
(células α , β y δ)

VÍSCERAS METAPERITONEALES

Bazo

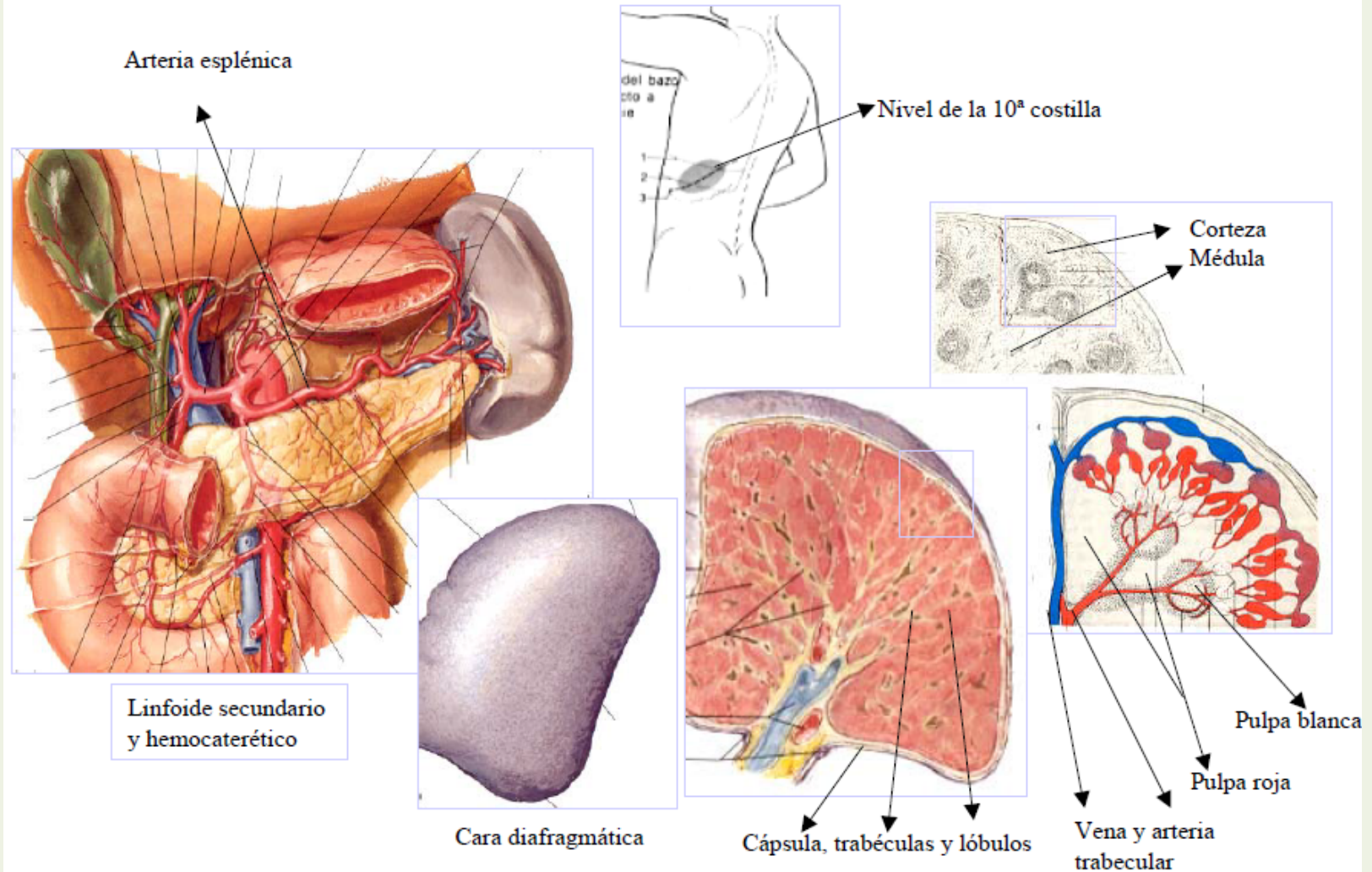

VÍSCERAS METAPERITONEALES

Hígado



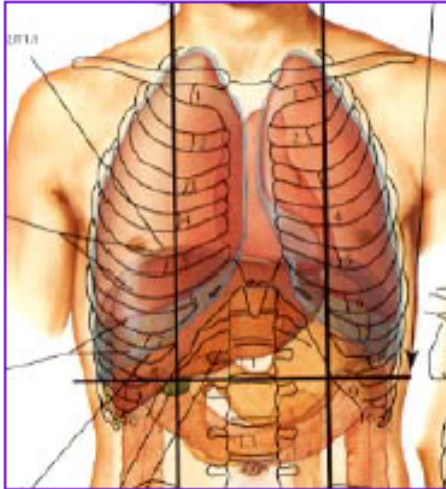

Función: exocrina (bilis) y metabólica



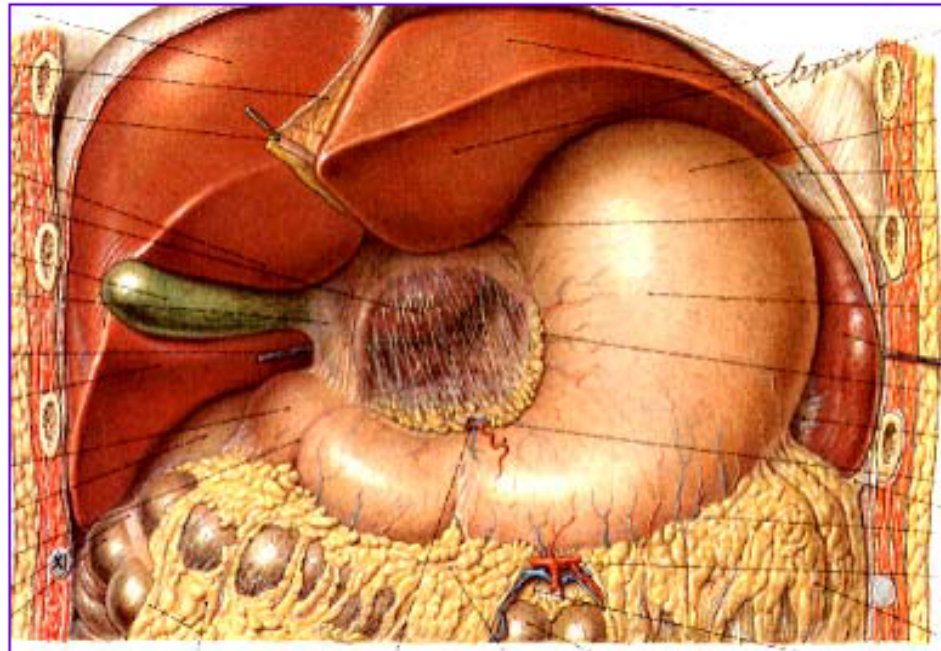

6ª costilla

Hipoc. derecho-epigástrico- hipoc izquierdo

VÍSCERAS METAPERITONEALES

Hígado

CARA SUPERIOR/DIAFRAGMÁTICA



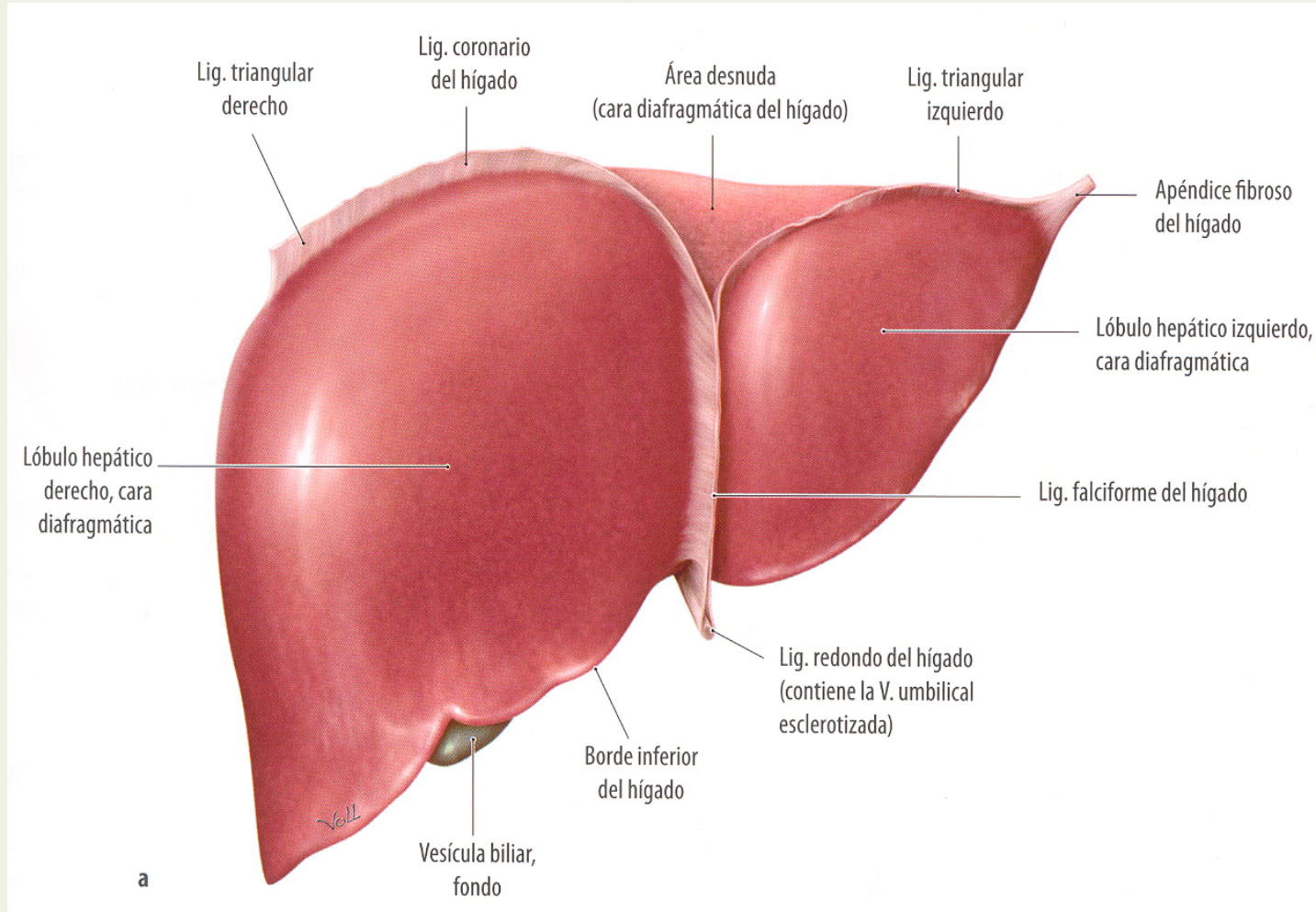

VÍSCERAS METAPERITONEALES

Hígado

CARA INFERIOR/VISCERAL



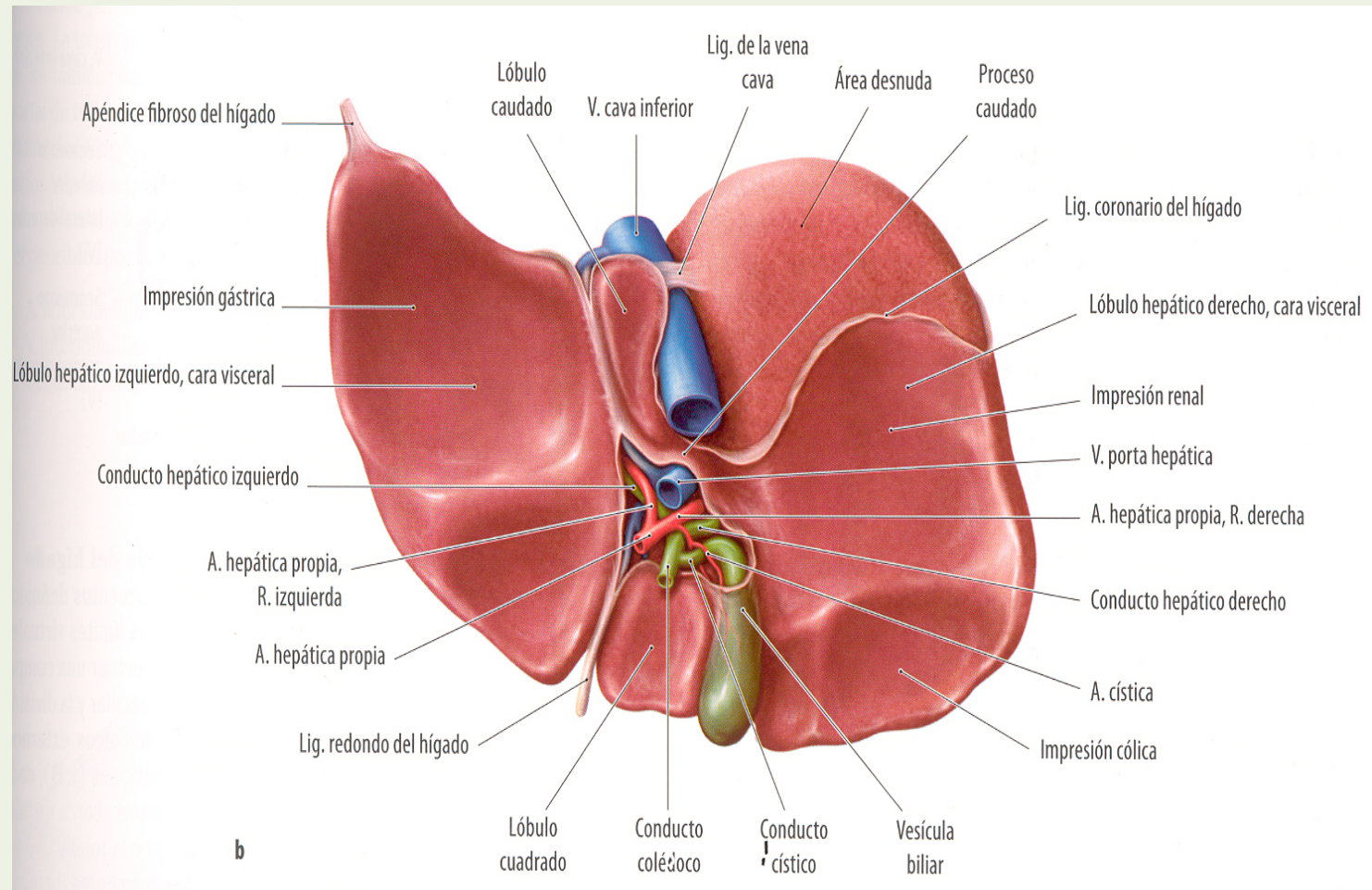

VÍSCERAS METAPERITONEALES

Hígado

CARA POSTERIOR



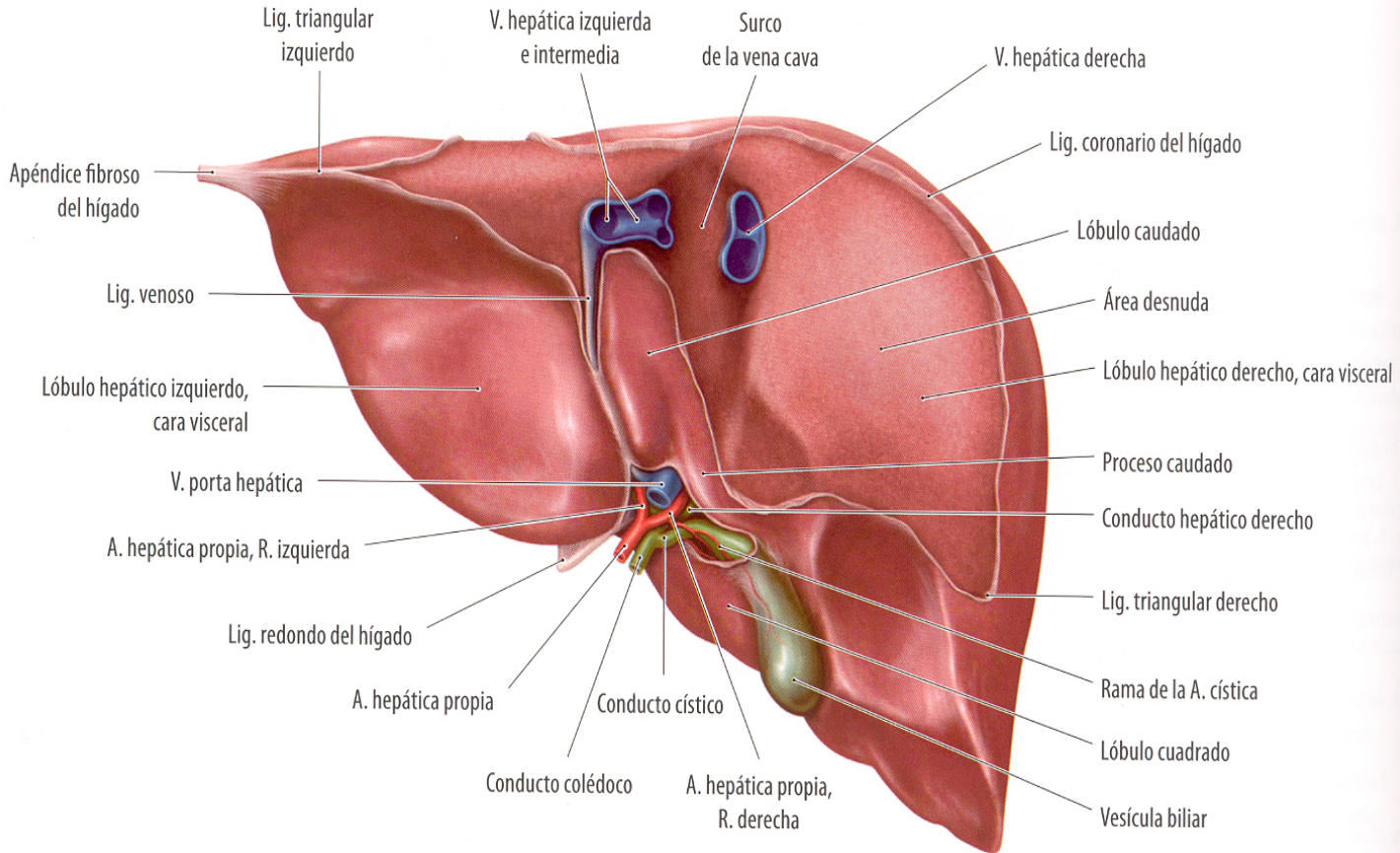

VÍSCERAS METAPERITONEALES

Hígado

IRRIGACIÓN



Hígado



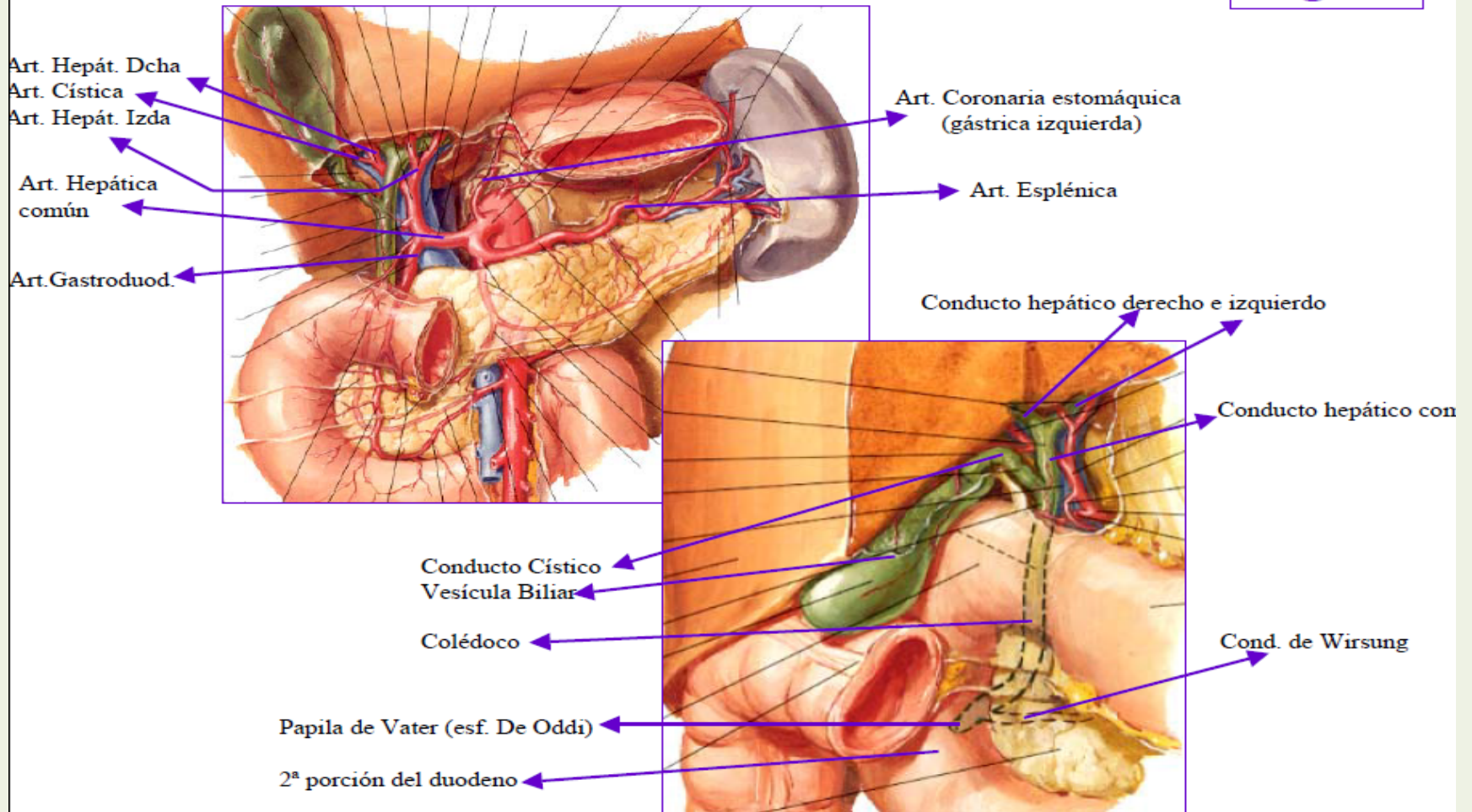

VÍSCERAS METAPERITONEALES

Hígado

IRRIGACIÓN

